## 4D-cardiac CT and IVUS support stenting of left main compression due to an enlarged pulmonary artery

Timo Heidt<sup>1\*</sup>, MD; Heinz-Joachim Büttner<sup>2</sup>, MD; Nikolaus Löffelhardt<sup>2</sup>, MD; Jan Minners<sup>2</sup>, MD; Mathias Langer<sup>3</sup>, MD; Franz-Josef Neumann<sup>2</sup>, MD; Christoph Bode<sup>1</sup>, MD; Gregor Pache<sup>3</sup>, MD

1. Heart Center Freiburg University, Department of Cardiology and Angiology I, Freiburg, Germany; 2. Heart Center Freiburg University, Department of Cardiology and Angiology II, Bad Krozingen, Germany; 3. Department of Radiology, Section of Cardiovascular Radiology, University of Freiburg, Bad Krozingen, Germany

This paper also includes supplementary data published online at: http://www.pcronline.com/eurointervention/91st\_issue/185

A 60-year-old woman with a history of severe chronic thromboembolic hypertension presented with progressive symptoms of typical angina. Cardiac computed tomography angiography (CTA) revealed a filiform-shaped left main (LM) with severe systolic/diastolic vessel compression between a prominently enlarged pulmonary artery trunk ( $\emptyset$  68 mm) and the aortic sinus (Figure 1A-Figure 1C, Moving image 1, Moving image 2). Stress echocardiography showed an inducible ischaemia in the anterior wall. Invasive coronary angiography and intravascular ultrasound (IVUS) confirmed these results with a pulsatile 80% stenosis of the LM (Figure 1D). IVUS excluded coronary plaque stenosis (Figure 1E). A 5.0×12 mm Dynamic Renal stent (Biotronik, Berlin, Germany) used for its increased radial stability was placed in the LM. Post-interventional 4D-cardiac CTA showed good stent positioning and efficient vessel bridging during dynamic systolic/ diastolic compression (Figure 1F-Figure 1I, Moving image 3).

Post-interventional IVUS was used to confirm full stent expansion and wall apposition (Figure 1J). The patient was discharged in a good condition.

## **Conflict of interest statement**

The authors have no conflicts of interest to declare.

## Supplementary data

**Moving image 1**. 4D-CTA of left main compression (cross-sectional view).

**Moving image 2**. 4D-CTA of left main compression (longitudinal view). 4D-cardiac CTA shows pulsatile systolic/diastolic compression of left main by an enlarged pulmonary artery.

**Moving image 3**. CTA of LM bridging after stenting. 4D-cardiac CTA of the left main after stenting shows vessel bridging during systolic/diastolic movement.

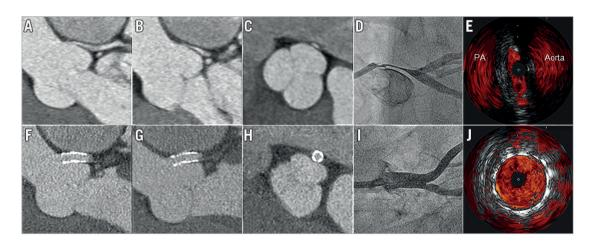

**Figure 1.** Assessment and intervention of left main compression by an enlarged pulmonary artery. Cardiac CTA showing the left main travelling in-between the aortic sinus and a large pulmonary artery (PA) with pulsatile systolic (A)/diastolic (B, C) spindle-shaped compression by the pulmonary artery and the left coronary cusp. Corresponding coronary angiography (D) and intravascular ultrasound (IVUS) (E) confirmed compression of the left main. Placement of a Dynamic Renal stent in the left main exhibited strong left main shielding during systole (F) and diastole (G, H) as shown with CTA and coronary angiography (I). IVUS confirmed full stent expansion and proper wall apposition (J).

\**Corresponding author: University Heart Center Freiburg, Hugstetter Str. 55, 79106 Freiburg, Germany. E-mail: timo.heidt@universitaets-herzzentrum.de* 



EuroIntervention 2015;11: e1 published online C-article December 2015

DOI: 10.4244/EIJV1118A185