# State of the art: non-invasive imaging in ischaemic heart disease



**Gianluca Pontone**<sup>1,2</sup>, MD, PhD; Andrea I. Guaricci<sup>3,4</sup>, MD; Danilo Neglia<sup>5</sup>, MD, PhD; Daniele Andreini<sup>1,6\*</sup>, MD, PhD

1. Centro Cardiologico Monzino, IRCCS, Milan, Italy; 2. Yonsei University Health System, Seoul, South Korea; 3. Department of Emergency and Organ Transplantation, Institute of Cardiovascular Disease, University Hospital "Policlinico Consorziale" of Bari, Bari, Italy; 4. Department of Medical and Surgical Sciences, University of Foggia, Foggia, Italy; 5. Fondazione Toscana G. Monasterio & CNR Institute of Clinical Physiology, Pisa, Italy; 6. Department of Cardiovascular Sciences and Community Health, University of Milan, Milan, Italy

# KEYWORDS

# Abstract

- coronary artery disease
- diagnosis
- non-invasive
  imaging
- prognosis

Evaluation of non-invasive imaging modalities is shifting to an assessment of their effect on clinical outcomes rather than of their diagnostic accuracy. For this reason, we present the most useful and commonly used non-invasive tests in the clinical scenario of patients with suspected or already known coronary artery disease in terms of their diagnostic accuracy and prognostic stratification. Each of the four sections, dedicated to a single imaging method (echocardiography, coronary computed tomography angiography, nuclear imaging and cardiac magnetic resonance), describes its early clinical applications, the main current indications and the more promising future field of interest.

\*Corresponding author: Via C. Parea 4, 20138 Milan, Italy. E-mail: daniele.andreini@ccfm.it

# Abbreviations

BOLD	blood oxygen level dependent
CAD	coronary artery disease
CCTA	coronary computed tomography angiography
CFR	coronary flow reserve
CMR	cardiac magnetic resonance
CTP	computed tomography perfusion
FFRCT	fractional flow reserve computed tomography
ICA	invasive coronary angiography
IHD	ischaemic heart disease
LGE	late gadolinium enhancement
LVEF	left ventricular ejection fraction
PET	positron emission tomography
SE	stress echocardiography
SPECT	single photon emission computed tomography
STE	speckle tracking echocardiography
TDI	tissue Doppler imaging
TTE	transthoracic echocardiography

# Introduction

The anatomical assessment of coronary arteries by coronary computed tomography angiography (CCTA) and the evaluation of myocardial perfusion and left ventricle kinesis by stress echocardiography (SE), nuclear imaging and cardiac magnetic resonance (CMR) are the current reliable methods for the non-invasive assessment of patients with suspected or already known ischaemic heart disease (IHD). All four modalities have a recognised value in the diagnosis and prognostic stratification of these patients.

# Echocardiography

# PAST

Transthoracic echocardiography (TTE) came into clinical use in the early 1960s with "M"-mode, characterised by high temporal resolution. It is still used whenever the depth changes of echoes, which correspond to the cardiac walls or to valvular movements, have to be observed as a function of time. Subsequently, twodimensional (2D) TTE and colour Doppler imaging were introduced. Despite the fact that the first commercial echo colour Doppler hardware was introduced 142 years after the presentation of "Doppler Effect" at the Royal Bohemian Academy by Christian Doppler, its technical progression has been very fast.

## PRESENT

#### DIAGNOSIS

2D-TTE offers the possibility to calculate the left ventricular ejection fraction (LVEF), the main parameter of global left ventricle systolic function, easily and quite accurately, and to estimate the regional contractility of the myocardium. Several clinical indications for echocardiography have emerged in recent years. In case of suspected non-ST-elevation acute coronary syndromes, European guidelines<sup>1</sup> rate 2D-TTE as first-line imaging technique (class 1c) to evaluate regional and global LVEF. With regard to suspected stable coronary artery disease (CAD), it is well known that the lenging. In these patients, and particularly in those with moderateto-high pre-test probability of CAD, imaging is generally needed to evaluate the presence, extent, and functional severity of CAD. For this purpose, several meta-analyses have evaluated the diagnostic robustness of stress echocardiography (SE)<sup>2</sup> to detect significant CAD with sensitivity and specificity ranging between 72-85% and 77-95%, respectively3. However, the presence of poor image quality affects the diagnostic accuracy and is associated with a low inter-observer reproducibility. In this regard, the development of contrast echocardiography was the most important breakthrough, which improved significantly the diagnostic accuracy of echocardiography<sup>4</sup>. Notably, thanks to the encouraging results of large multicentre studies, the latest European Society of Cardiology guidelines recommend the use of contrast in patients with stable angina, although it is still not approved for this clinical indication<sup>3</sup>. Technological advances have also improved the study of the entire function of the heart. For this purpose, tissue Doppler imaging (TDI) was first described in 1989 by Isaaz et al<sup>5</sup>. It uses frequency shifts of ultrasound waves to calculate myocardial velocity, and hence is able to sample accurately the longitudinal component of the myocardial motion, normally availing itself of colour coding. The ratio of peak velocity of mitral inflow to peak mitral annular velocity in early diastole (E/e' ratio) permits diastolic function assessment as left ventricular filling pressure. Ommen et al6 showed that left atrial pressure could be measured non-invasively and demonstrated that an E/e' ratio greater than 15 was associated with mean left ventricular diastolic pressure above 15 mmHg with a specificity and positive predictive value of 86% and 64%, respectively. More recently, with the introduction of 2D speckle tracking echocardiography (STE), some of the limitations of TDI, such as load and angle dependency, were partially overcome (Figure 1). Strain represents the modification of length (expressed as a percentage) of a segment relative to its baseline value measured in different directions (longitudinal, radial, transverse and circumferential). Therefore, through this kind of measurement it is possible to provide a quantitative regional myocardial function under stress conditions. However, 2D STE has some limitations such as relatively low frame rates, variability between different post-processing algorithms, and dependency on image quality.

diagnosis and management of patients in this setting remains chal-

#### PROGNOSIS

Patients with negative SE have very low mortality and hard events<sup>7</sup>. Importantly, beyond the wall motion abnormalities evaluation, SE protocol may include the assessment of coronary flow reserve (CFR), which may add further prognostic power. In a large prospective observational study<sup>8</sup> of dipyridamole SE including patients with known or suspected CAD, CFR on the left anterior descending artery was a strong and independent indicator of mortality, conferring additional prognostic value over wall motion analysis. A CFR  $\leq$ 2 together with the presence of induced wall motion abnormalities identified a subset of the study population at high risk of one-year mortality (>10%). Moreover, some studies have demonstrated a high prognostic value of 2D STE in patients with known or suspected IHD<sup>9</sup>.

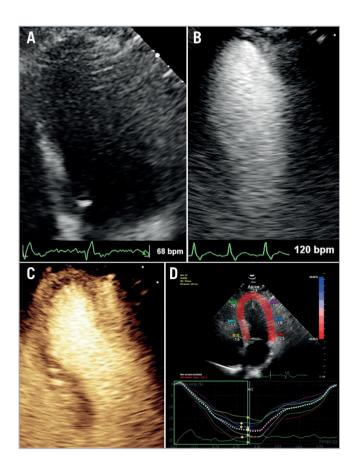

**Figure 1.** Dobutamine stress echocardiography. A) Apical fourchamber view of the left ventricle shows poor quality due to limited visualisation of endocardial border. B) The use of ultrasound contrast agent improves the endocardial detection, even at high heart rate. C) In the same data set a normal myocardial perfusion is assessed. D) Speckle-tracking strain analysis displaying peak systolic longitudinal strain in the four-chamber view of –20.3% which represents a normal value.

## FUTURE

The introduction of 3D STE may allow us to overcome some of the above-mentioned limitations, improving reproducibility, even though it suffers even more deeply as compared to 2D STE from low temporal and spatial resolution, and its algorithms remain vendor-specific (**Figure 2**). A further technological advance is the possibility to detect the scar by echocardiographic approach. Gaibazzi et al<sup>10</sup> found a good matching between TTE and CMR in scar detection despite an underestimation by TTE. This may represent a new step, leading echocardiography into the previously forbidden field of tissue characterisation.

## PERSPECTIVE

In conclusion, it is possible to hypothesise that, along with the refinement of the available software, echocardiography will have more and more diagnostic and prognostic skills in IHD and, at the same time, will represent a prompt benchside tool thanks to the fast miniaturisation of the hardware.

# Coronary CT angiography PAST

In the last decade, with the introduction into the clinical field of 64-s CT, CCTA started to be considered an appropriate tool for the evaluation of coronary arteries in some specific clinical subsets, as reported by the European Society of Cardiology<sup>11</sup>. The main clinical applications included stable chest pain and intermediate pre-test likelihood of CAD, acute chest pain after an early clinical ECG evaluation that ruled out an acute myocardial infarction, congenital abnormalities of coronary arteries and new-onset heart failure of unknown aetiology. Moreover, several papers have demonstrated a robust prognostic value of CCTA in the stratification of patients with suspected CAD on the basis of the presence of obstructive or non-obstructive CAD.

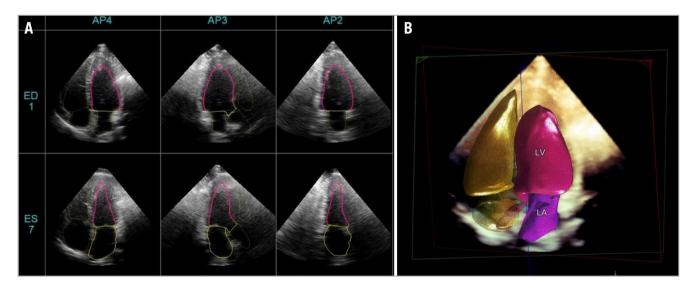

**Figure 2.** Heart model. Real-time fully automated transthoracic 3D echocardiographic chamber quantification using a model-based segmentation algorithm. A) Automatic endocardial detection of six different left ventricle (LV) long-axis views. B) A 3D heart model.

#### PRESENT

#### DIAGNOSIS

More recently, extensive literature has confirmed a very high sensitivity of CCTA in the detection of coronary stenosis, leading the European Society of Cardiology to include the method as a possible alternative to stress imaging techniques for first-line evaluation of suspected CAD3. The PROMISE trial12 recently underlined the potential of CCTA to reduce the number of unnecessary instances of invasive coronary angiography (ICA), whereas the SCOT-HEART trial<sup>13</sup> showed that the addition of CCTA to standard clinical care clarifies the diagnosis of angina and results in more focused treatment regimes. A recent head-to-head comparison between cardiac CT and the other second-level imaging modalities showed that CCTA was the more accurate method vs. invasive coronary angiography (sensitivity, specificity and diagnostic accuracy of 91%, 92% and 91%, respectively) in patients with a low prevalence of CAD14. A recent meta-analysis on the diagnostic accuracy of CCTA in patients with unknown CAD showed a sensitivity and specificity of 98% and 84%, respectively<sup>15</sup>. Several randomised trials have established early cardiac CT as a viable, safe, and potentially more efficient alternative to functional testing in the evaluation of acute chest pain. In particular, CCTA has demonstrated the potential to reduce the length of hospital stay, the time to diagnosis, total emergency department costs and outpatient testing, and to increase the rate of direct discharge from the emergency department<sup>16</sup>. Figure 3 shows studies on the use of CCTA in the emergency department.

Recently, two methods for the evaluation of the functional relevance of stenosis by cardiac CT have been introduced in the clinical field, stress myocardial computed tomography perfusion (CTP) and fractional flow reserve computed tomography ( $FFR_{CT}$ )<sup>17</sup>. Stress CTP demonstrated similar performance to nuclear imaging and additional diagnostic value to CCTA alone as compared to

invasive FFR<sup>18</sup>. Moreover, FFR<sub>CT</sub> showed good accuracy vs. invasive FFR<sup>19</sup> and an excellent cost-effectiveness as gatekeeper to ICA<sup>20,21</sup>. **Figure 4** shows the major findings of the studies on CT perfusion and FFR<sub>CT</sub>. Elevated diagnostic performance has also been demonstrated in post-revascularisation patients<sup>22</sup>. **PROGNOSIS** 

A large number of studies have confirmed a long-term prognostic power of CCTA in attributing excellent prognosis to patients (including diabetics) without coronary plaques and intermediate prognosis in patients with non-obstructive lesions<sup>23</sup>. Recent findings have shown that some coronary plaque scores, such as the CT-adapted Leaman score, and the assessment of some high-risk coronary features, such as positive remodelling and low-attenuation plaques, allow improved prognostic stratification derived from the degree of stenosis alone<sup>24</sup>. **Figure 5** shows how CCTA is able to predict cardiac events based on plaque characterisation.

#### FUTURE

Larger prospective trials on the comparison between CTP and FFR<sub>CT</sub> are ongoing<sup>25</sup>. Further studies on already revascularised patients are needed to support the full clinical use of the combined anatomical-functional evaluation of coronary lesions by computed tomography. Another important topic for the near future is the further implementation of coronary plaque characterisation by the use of dual-energy CT (DECT). Indeed, DECT may allow improved plaque differentiation. In addition, this approach seems promising in limiting the artefacts derived from large calcified plaque<sup>26</sup>. Moreover, to improve the prognostic power of CCTA, a better clarification of the relationship between plaque burden and cardiac biomarkers would be very useful. Finally, CCTA seems promising in the planning of complex coronary procedures, helping in the decision-making process for the treatment of three-vessel or left main CAD<sup>27</sup>.

Author/Study	Journal/Year	Inclusion criteria	Population	Endpoint	Follow-up	Major findings
U. Hoffmann et al/ ROMICAT	JACC/2009	Acute chest pain with normal initial troponin and non-ischaemic ECG	368	ACS during hospitalisation; MACE during follow-up	6 months	A negative CCTA has a 100% negative predictive value for ACS both during hospitalisation and at follow-up
C.L. Schlett/ ROMICAT	JACC Img/2011	Acute chest pain with normal initial troponin and non-ischaemic ECG	368	ACS during hospitalisation; MACE during follow-up	2 years	A negative CCTA has a 100% negative predictive value for ACS both during hospitalisation and at follow-up
J.A. Goldstein et/ CT-STAT	JACC/2011	Unstable angina/NSTEMI with normal or non-diagnostic rest ECG and TIMI risk score <4	699	Primary: time to diagnoses. Secondary: 1) Cost of care during hospitalisation; 2) MACE	6 months	CCTA results in more rapid and cost-efficient safe diagnosis than rest-stress MP
U. Hoffmann et al/ ROMICAT II	NEJM/2012	Acute chest pain with normal initial troponin and non-ischaemic ECG	1,000	Primary: Length of the hospital stay. Secondary: 1) rates of discharge from the ED; 2) MACE at 28 days; 3) cumulative costs; 4) ACS	28 days	CCTA improved clinical decision efficiency, but it resulted in an increase in downstream testing and radiation exposure with no decrease in the overall costs
H.I. Litt et al/ ACRIN-PA	NEJM/2012	Acute chest pain non-ischaemic ECG and TIMI <2	1,370	Primary: MACE. Secondary: time to discharge	30 days	CCTA allows safe discharge (no MACE among those with negative CCTA) reducing time to discharge
A. Dedic et al/ BEACON	JACC/2016	Acute coronary syndrome without need of urgent revascularisation and hs-Tn-I <3 ULN	500	Primary : revascularisation within 30 days. Secondary: length of hospital stay, undetected ACS, radiation exposure, medical costs and repeat visits to the ED	30 days	CCTA early in the work-up of suspected ACS is safe and associated with less outpatient testing and lower costs. However, with hs-troponins, CCTA does not identify more patients with significant CAD

Figure 3. CCTA in the emergency department. Findings of multicentre studies on the use of CCTA in patients with suspected acute coronary syndrome. CCTA: coronary CT angiography

A Author/	Journal/ Year	Inclusion criteria	CT scan type	Population (n)	Reference technique	Radiation dose (mSv)	Sn (%)	Sp (%)	Diagnostic accuracy (AUC)
Static stress CT perfusion (single energy)									
R.T. George et al/–	Circulation CI/2012	Clinical indication to SPECT-MPI	320-slice CT scanner	50	SPECT (per-patient)	13.8±2.9	50	89	0.81 (0.68-0.91)
C.E. Rochitte et al/ CORE 320	EHJ/2014	Clinical indication to ICA	320-slice	381 (278 without prior MI)	ICA+SPECT (per-patient)	5.31 (3.81-6.04)	96	68	0.87 (0.84-0.89)
K. Osawa et al/–	Heart/2014	Clinical indication to CCTA	128-slice CT scanner	145	ICA (per-patient)	14.8±2.9	85	94	0.90 (0.85-0.95)
Static stress CT perfusion (dual energy)									
S.M. Ko/	AJR/2012	Clinical indication to ICA	Dual-source CT scanner	54	ICA (per-vessel)	16.4±2.3	89	74	0.89
S.M. Kim et al/–	JCAT/2014	Clinical indication to MR-MPI	128-slice CT scanner	50	cardiac MRI (per-patient)	12.5±3.3	94	71	not reported
			Dynamic s	tress CT perfi	usion				
M. Greif et al/–	Heart/2013	Suspected CAD	Dual-source CT scanner	65	ICA+FFR (per-patient)	12.6±2.1	97	69	not reported
A. Rossi et al/–	EHJ CI/2013	Clinical indication to ICA	Dual-source CT scanner	80	ICA+FFR (per-patient)	9.4±2.3	90	88	0.95 (0.90-0.98)
				FFR <sub>ct</sub>					
B.K. Koo/ DISCOVER-FLOW	JACC/2011	Clinical indication to ICA	64-slice CT scanner or more	103	ICA+FFR (per-patient)	-	93	82	0.92
J.K. Min et al/ DeFACTO	JAMA/2012	Clinical indication to ICA	64-slice CT scanner or more	137	ICA+FFR (per-patient)	-	90	54	0.81 (0.75-0.86)
B.L. Norgaard/NxT trial	JACC/2014	Clinical indication to ICA	64-slice CT scanner or more	254	ICA+FFR (per-patient)	-	86	79	0.90 (0.87-0.94)

**Figure 4.** Stress CTP and  $FFR_{cr}$ . A) Major findings of the studies on CT perfusion and  $FFR_{cr}$ . B) & C) CCTA reconstructions of LAD (B) and LCX (C), showing significant stenoses (arrows). D) & E) Stress perfusion images showing perfusion defects on anterior (D) and lateral (E) wall of left ventricle. F) CCTA reconstructions of LAD showing a severe stenosis in the mid of the vessel (arrow). G)  $FFR_{cr}$  evaluation showing the flow-limiting effect of the LAD stenosis. CCTA: coronary CT angiography; CTP: computed tomography perfusion;  $FFR_{cr}$ : fractional flow reserve CT; LAD: left anterior descending coronary artery; LCX: left circumflex coronary artery

#### PERSPECTIVE

The ability to combine an early identification and quantification of coronary stenosis, to go outside the lumen looking for atherosclerosis and to calculate an estimation of the coronary flow reserve supports the role of CCTA as a first-line non-invasive imaging technique in patients with unknown but suspected CAD.

## Nuclear medicine

#### PAST

After early applications in the late 1970s, myocardial perfusion scintigraphy (MPS) by single photon emission computed tomography (SPECT) or positron emission tomography (PET) became a well-established clinical tool in patients with known or suspected IHD. Using tracers accumulating in viable myocardium proportionally to perfusion, MPS provides images of easy clinical use for the evaluation of myocardial ischaemia and viability (**Figure 6**).

### PRESENT

#### DIAGNOSIS

Thallium-201-chloride was the gamma-emitting radiopharmaceutical firstly used; it has been progressively replaced by technetium-based agents coupled with new SPECT technologies allowing better image quality and lower radiation dose<sup>28</sup>. Cardiac PET, based on the use of positron-emitting perfusion (H<sub>2</sub><sup>15</sup>O, <sup>13</sup>NH<sub>3</sub>, <sup>82</sup>Rb) tracers, allows a quantitative assessment of myocardial blood flow (MBF) improving the evaluation of IHD from the assessment of functionally significant coronary lesions to the recognition of microvascular dysfunction<sup>29</sup>. Actually, the main advantage of MPS over other modalities for the diagnosis of IHD is its high sensitivity due to the early occurrence of perfusion abnormalities as compared with wall motion and ECG changes according to the ischaemic cascade.

#### PROGNOSIS

Another major strength of SPECT and PET is the large amount of data establishing the prognostic significance of normal and abnormal MPS. A normal stress MPS has been associated with an average low (<1%) annual risk of major adverse cardiac events, while an abnormal scan holds at least a fivefold increase in relative risk<sup>30</sup>. In particular, a moderate-severe abnormality ( $\geq$ 10% ischaemic myocardium) identifies high-risk patients with a nearly 5% annual risk of cardiac death or myocardial infarction who benefit from ischaemia reduction by coronary revascularisation<sup>31</sup>. This evidence is at present considered robust enough to guide management of CAD patients as recommended in the current ESC guidelines<sup>3</sup>. In these patients, there is an additional incremental value in measuring absolute MBF by quantitative PET and, more recently, by quantitative SPECT. Quantitative MBF at rest and during stress is an integrated descriptor of the overall function of

A <sub>Author/</sub> Study	Journal/ Year	Inclusion criteria	High-risk plaque features	Population (n)	Endpoints	Events (n)	Follow- up (years)	HR (95% CI)	Major findings
K. Otsuka et al/—	EHJ CI/2014	Patients with coronary plaques on a clinically indicated CCTA and normal SPECT results	LAP ≤30 HU, RI ≥1.1 and napkin-ring sign	543	Cardiac death, non-fatal MI, and UA requiring revasculari- sation	23	3.4±0.8	9.4 (2.66- 33.4)	The presence of any of the three vulnerable features on CCTA correlated with ACS, with a graded relationship with the number of vulnerable features
S. Motoyama et al/–	JACC/2015	Clinically indicated CCTA both suspected and known CAD	LAP ≤30 HU and RI ≥1.1	3,128	ACS	88	3.9±2.4	8.24 (5.26- 12.96)	CTA-verified HRP is an independent predictor of ACS over a midterm follow-up
J.Nadjiri et al/–	JCCT/2015	Clinically indicated CCTA in suspected CAD	LAPV ≤30 HU, TNCPV ≤150 UH, RI, napkin-ring sign	1,168	Cardiac death, non-fatal MI, UA and late (>90 days) revasculari- sation	46	5.7 (5.2-5.9)	_	Low-attenuation plaque volume (LAPV), total non-calcified plaque volume (TNCPV), remodelling index (RI) and napkin-ring sign at CCTA have strong correlation with adverse events
Park et al/–	JACC/2015	Clinically indicated ICA after CCTA	Plaque volume, LAP ≤30 HU, RI ≥1.1 and spotty calcification	252	Invasive FFR <0.8	-	_	_	Independent association between quantitative and qualitative measures of atherosclerosis and ischaemia causing coronary lesions confirmed by FFR
Conte et al/—	EHJ CI/2016	Patients with non-obstruc- tive CAD (<50% stenosis) at clinically indicated CCTA	RI >1.4, PB >0.7, LAP <30 HU, spotty calcification and napkin-ring sign	245	Cardiac death, UA, MI, very late (>365 days) revasculari- sation	28	8.2±1.6	7.54 (2.43- 23.34)	High PRI, LAP, PB and NRS are the most promising plaque characteristics for detecting patients who are at higher risk of hard events among patients with non-obstructive CAD

**Figure 5.** *Plaque characterisation by CCTA. A) Findings of the studies on the prognostic value of plaque features. B) & C) Positive remodelling. D) Low attenuation plaque. E) Small spotty calcification. F) Napkin-ring sign.* 

the whole coronary circulation and an independent predictor of cardiac mortality, providing incremental risk stratification over clinical variables and conventional perfusion imaging<sup>32</sup>. Together with the assessment of myocardial perfusion, SPECT and PET

imaging (using <sup>18</sup>F-FDG as metabolic tracer) are able to evaluate the extent of myocardial viability reliably in patients with IHD and left ventricular dysfunction<sup>33</sup>. While the STICH trial<sup>34</sup> failed to demonstrate any relative benefit of revascularisation over

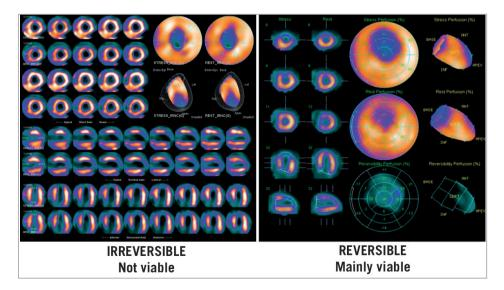

**Figure 6.** SPECT stress/rest perfusion imaging showing absence of ischaemia and viability (left panel) or presence of inducible ischaemia and viability (right panel) in two patients with LV dysfunction and left anterior descending coronary disease. LV: left ventricle; SPECT: single photon emission computed tomography

optimal medical therapy in patients either with or without viability assessed by different methods, the PARR-2 study<sup>35</sup> demonstrated that a PET-assisted management strategy improved outcome as compared with standard care in patients with severe ischaemic left ventricle dysfunction.

Despite the great success of nuclear medicine in IHD, the recent development of alternative advanced non-invasive imaging approaches, and the increased attention to a more cost-effective use of resources and to the reduction of medical radiation exposure, have mitigated its expansion. Moreover, increasing attention is being paid to justifying the use of imaging only when it translates into cost-effective management strategies able to improve patient outcome. For example, when CCTA or stress MPS-guided management strategies were directly compared in contemporary patients with a low burden of significant IHD and events, as in the PROMISE trial, neither of the two demonstrated a relevant effect on outcome. One fundamental doubt emerging from these data and from randomised treatment trials in IHD, such as the COURAGE trial, is whether revascularisation could improve outcome over optimal medical therapy in current populations of patients or in which subset of selected patients this may happen. To this purpose, some ongoing randomised studies such as the ISCHEMIA trial could shed some light.

#### FUTURE

Recent developments in radiopharmaceuticals and technologies for both SPECT and PET imaging are promising<sup>36</sup>. <sup>18</sup>F-fluorpiridaz is a new PET perfusion tracer which provides high-quality perfusion images and quantitative MBF, and does not require an on-site cyclotron, potentially allowing extension of the use of PET MPS. The SPECT neuronal tracer <sup>123</sup>I-meta-iodo-benzylguanidine is able to describe the status of myocardial innervation and could be used as a new tool of risk stratification/management in patients with ischaemic LV dysfunction. Advances in gamma camera technology, such as solid state detectors, and more accurate reconstruction techniques, have the potential to improve imaging quality, and to reduce radiation exposure and costs.

#### PERSPECTIVE

The introduction of hybrid PET/CT (**Figure 7**), SPECT/CT and PET/MR scanners and the development of fusion imaging software will allow synergistic information to be obtained, which cannot be obtained from either anatomical or functional imaging alone, and could improve management of patients with CAD<sup>14</sup>, resulting in nuclear imaging maintaining its pivotal role in the near future for the assessment of patients with IHD.

## Cardiac magnetic resonance PAST

Magnetic resonance imaging (MRI) is a young science but already considered pivotal for the diagnosis of numerous diseases, such that in 2003 Paul C. Lauterbur and Sir Peter Mansfield received the Nobel Prize for Medicine thanks to their discoveries in the field of MRI. Since the introduction of CMR in 1983, implemented sequences such as phase-encoded imaging for flow evaluation, contrast CMR, and steady state free precession sequences have

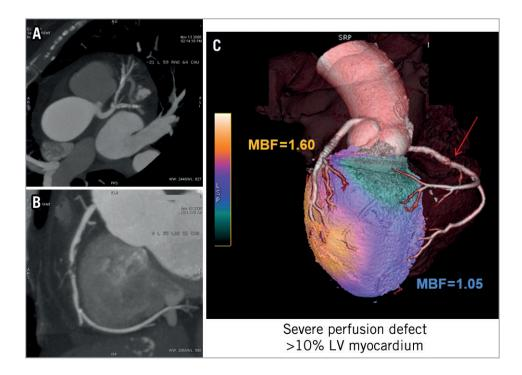

**Figure 7.** Anatomical and functional evaluation with hybrid CT-PET. CCTA (A) showing a diffuse coronary disease and fusion PET/CT imaging (B) demonstrating severe ischaemia in the territory of the right coronary artery in a patient with stable angina. CCTA: coronary CT angiography; PET: positron emission tomography

enabled it to be considered the non-invasive gold standard for the measurement of left ventricular volumes and LVEF with a very high reproducibility, and low intra- and inter-observer variability<sup>37</sup>.

#### PRESENT

#### DIAGNOSIS

CMR is an excellent tool for the evaluation of myocardial viability and reversible perfusion defect. Regarding the first point, CMR is the best imaging technique for tissue characterisation thanks to the late gadolinium enhancement (LGE) technique that represents the cornerstone of myocardial viability. The distribution of the contrast agent within the myocardium may change according to the underlying cardiac pathology, and it progresses from endocardium to epicardium in CAD. The degree of LGE transmurality is related to the time of myocardial ischaemia and the potential functional recovery following revascularisation<sup>38</sup>. Myocardial tissue characterisation by CMR utilising T2-weighted short-tau inversion recovery imaging can also detect oedema, which is a typical feature of the initial stage following acute myocardial infarction and which represents the pathophysiological basis for the assessment of "area at risk"38. In addition, microvascular obstruction detected as a dark core within the otherwise bright region of LGE is a sign of large transmural infarcts correlating with the angiographic noreflow phenomenon. Figure 8 shows a case of lateral myocardial infarction as detected by CMR. While the role of CMR is limited in the acute phase, it is recommended for the assessment of viability in the subacute phase of myocardial infarction with multivessel disease or in those in whom revascularisation of other vessels is considered<sup>39</sup>.

Regarding the diagnosis of reversible ischaemia, stress CMR represents an excellent alternative to other non-invasive stress tests to detect perfusion defects and regional wall motion abnormalities. Current European Society of Cardiology guidelines on the management of stable CAD<sup>3</sup> recommend stress CMR in patients

with intermediate-to-high (50-85%) pre-test probability of CAD or if LVEF is <50% in the absence of typical angina (class IB), and in patients with resting ECG abnormalities (class IB). The CE-MARC study, the largest prospective randomised single-centre trial on stress CMR, showed its superiority over SPECT, with a higher sensitivity (87% vs. 67%, p<0.0001) and negative predictive value (91% vs. 79%, p<0.0001) but similar specificity and positive predictive value<sup>40</sup>. Finally, the CE-MARC 2 study showed a lower probability of unnecessary ICA with CMR as compared to NICE guideline-directed care<sup>41</sup>. To complement CMR's comprehensive multiparametric ability, the strain technique has recently been applied to CMR, proving to be a reproducible method for the evaluation of myocardial deformation. In addition, novel T1 relaxation time maps ("T1 mapping") offer a quantitative evaluation of diffuse myocardial fibrosis, and hence overcome the limitation of traditional LGE sequences when no normal myocardium is present<sup>42</sup> (Figure 9). The introduction of 3D CMR perfusion imaging represents a promising technique for measurement of myocardial blood flow over SPECT or PET. Compared to the conventional 2D multislice perfusion imaging, it allows quantification of the percentage of ischaemic myocardium and reduces the scan time by a simultaneous acquisition of all slices at the same point of the cardiac cycle<sup>43</sup>.

#### PROGNOSIS

Different parameters regarding tissue characterisation by CMR, such as oedema on T2-weighted images, signs of microvascular obstruction and LGE, are demonstrated to be independent predictors of poor prognosis in patients with reperfused ST-elevation myocardial infarction<sup>44</sup> or in patients with suspected or known CAD<sup>45</sup>. As concerns the strain technique, recently applied to CMR in the field of myocardial deformation assessment, the initial literature demonstrates that it aids in the accurate identification of patients at high risk of future cardiac events and revascularisation procedures<sup>46</sup> (Figure 10).

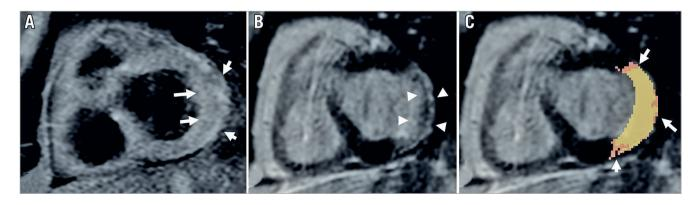

**Figure 8.** Tissue characterisation in acute myocardial infarction. Clinical case of lateral ST-elevation myocardial infarction due to occlusion of LCX treated with primary PCI. A) TIR-T2W sequence demonstrates oedema (arrows). B) Post-contrast inversion recovery sequence shows LGE of the lateral wall (arrowheads) with signs of microvascular obstruction (darker, hypointense area). C) Automatic evaluation of peri-infarct zone shows "grey zone" areas (arrows). LCX: left circumflex; LGE: late gadolinium enhancement; PCI: percutaneous coronary intervention; STEMI: ST-elevation myocardial infarction; TIR-T2W: triple inversion recovery T2-weighted

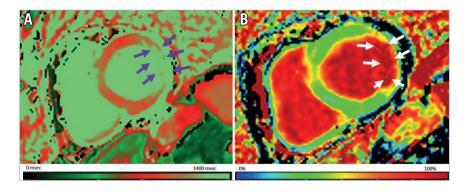

**Figure 9.** *T1 mapping and extracellular volume in ischaemic heart disease. Same case as Figure 8. A) Native T1 mapping using a modified Look-Locker inversion recovery pulse sequence demonstrating higher T1 values in the lateral wall (arrows). B) ECV mapping that is increased in the lateral wall (arrows). ECV: extracellular volume* 

#### FUTURE

Coronary MR angiography offers the possibility to visualise the coronary tree directly. Currently, its indications are limited to the detection of aberrant origins of coronary arteries, coronary ectasia and/or aneurysms (class I) and evaluation of bypass grafts (class II)<sup>47</sup>. In addition, molecular imaging is an emerging method to study atherosclerotic plaque composition. It uses superparamagnetic and paramagnetic nanoparticulate probes with T1 and T2 contrast mechanisms that target molecular and cellular changes involved in early atherosclerotic lesion formation and in the process of plaque rupture and erosion<sup>48</sup>. Another promising application of CMR is the blood oxygen level dependent (BOLD) sequence that uses endogenous contrast between oxyhaemoglobin and deoxyhaemoglobin. This sequence is based on the changes of myocardial oxygenation under stress, revealing myocardial ischaemia<sup>49</sup>. The BOLD technique represents an important future

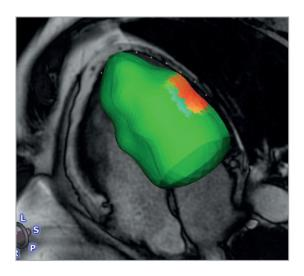

**Figure 10.** *Myocardial strain in ischaemic heart disease. Same case as Figure 8. CMR-tissue tracking 3D model shows a reduced radial, circumferential and longitudinal strain of the anterolateral segment (orange area).* 

application, particularly in patients with severe renal failure in whom the use of exogenous contrast agents should be avoided.

## Authors' perspectives

Despite its wide application in ischaemic heart disease, the main challenge of CMR consists in spreading its diffusion and in overcoming the organisational difficulties. Most likely, the further development of non-contrast techniques and "fast sequences" will help to achieve this objective.

### Conclusion

In conclusion, as reported in the current guidelines, CCTA appears to be more appropriate in the setting of patients with suspected IHD and a low-to-intermediate pre-test likelihood of coronary artery disease, due to its very high diagnostic accuracy and robust prognostic value in this clinical scenario. On the other hand, stress imaging tests seem preferable in patients with an intermediate-tohigh risk of coronary artery disease and in patients with known IHD. Echocardiography and CMR appear to be more appropriate than nuclear imaging in young patients because of the absence of radiation exposure.

## Conflict of interest statement

G. Pontone has received institutional research grants or honoraria as a member of the speakers bureau of General Electric, Bracco, Medtronic, Bayer, and HeartFlow. A. Andreini has received research grants (to the institution) from GE Healthcare and Bracco. A. Guaricci and D. Neglia have no conflicts of interest to declare.

#### References

1. Roffi M, Patrono C, Collet JP, Mueller C, Valgimigli M, Andreotti F, Bax JJ, Borger MA, Brotons C, Chew DP, Gencer B, Hasenfuss G, Kjeldsen K, Lancellotti P, Landmesser U, Mehilli J, Mukherjee D, Storey RF, Windecker S, Baumgartner H, Gaemperli O, Achenbach S, Agewall S, Badimon L, Baigent C, Bueno H, Bugiardini R, Carerj S, Casselman F, Cuisset T, Erol Ç, Fitzsimons D, Halle M, Hamm C, Hildick-Smith D, Huber K, Iliodromitis E, James S, Lewis BS, Lip GY, Piepoli MF, Richter D, Rosemann T, Sechtem U, Steg PG, Vrints C, Luis Zamorano J; Management of Acute Coronary Syndromes in Patients Presenting without Persistent ST-Segment Elevation of the European Society of Cardiology. 2015 ESC Guidelines for the management of acute coronary syndromes in patients presenting without persistent ST-segment elevation: Task Force for the Management of Acute Coronary Syndromes in Patients Presenting without Persistent ST-Segment Elevation of the European Society of Cardiology (ESC). *Eur Heart J.* 2016;37:267-315.

2. Heijenbrok-Kal MH, Fleischmann KE, Hunink MG. Stress echocardiography, stress single-photon-emission computed tomography and electron beam computed tomography for the assessment of coronary artery disease: a meta-analysis of diagnostic performance. *Am Heart J.* 2007;154:415-23.

3. Task Force Members, Montalescot G, Sechtem U, Achenbach S, Andreotti F, Arden C, Budaj A, Bugiardini R, Crea F, Cuisset T, Di Mario C, Ferreira JR, Gersh BJ, Gitt AK, Hulot JS, Marx N, Opie LH, Pfisterer M, Prescott E, Ruschitzka F, Sabaté M, Senior R, Taggart DP, van der Wall EE, Vrints CJ; ESC Committee for Practice Guidelines, Zamorano JL, Achenbach S, Baumgartner H, Bax JJ, Bueno H, Dean V, Deaton C, Erol C, Fagard R, Ferrari R, Hasdai D, Hoes AW, Kirchhof P, Knuuti J, Kolh P, Lancellotti P, Linhart A, Nihoyannopoulos P, Piepoli MF, Ponikowski P, Sirnes PA, Tamargo JL, Tendera M, Torbicki A, Wijns W, Windecker S; Document Reviewers, Knuuti J, Valgimigli M, Bueno H, Claeys MJ, Donner-Banzhoff N, Erol C, Frank H, Funck-Brentano C, Gaemperli O, Gonzalez-Juanatey JR, Hamilos M, Hasdai D, Husted S, James SK, Kervinen K, Kolh P, Kristensen SD, Lancellotti P, Maggioni AP, Piepoli MF, Pries AR, Romeo F, Rydén L, Simoons ML, Sirnes PA, Steg PG, Timmis A, Wijns W, Windecker S, Yildirir A, Zamorano JL. 2013 ESC guidelines on the management of stable coronary artery disease: the Task Force on the management of stable coronary artery disease of the European Society of Cardiology. Eur Heart J. 2013;34: 2949-3003.

4. Chahal NS, Senior R. Clinical applications of left ventricular opacification. *JACC Cardiovasc Imaging*. 2010;3:188-96.

5. Isaaz K, Thompson A, Ethevenot G, Cloez JL, Brembilla B, Pernot C. Doppler echocardiographic measurement of low velocity motion of the left ventricular posterior wall. *Am J Cardiol*. 1989;64:66-75.

6. Ommen SR, Nishimura RA, Appleton CP, Miller FA, Oh JK, Redfield MM, Tajik AJ. Clinical utility of Doppler echocardiography and tissue Doppler imaging in the estimation of left ventricular filling pressures: a comparative simultaneous Doppler-catheterization study. *Circulation*. 2000;102:1788-94.

7. Smulders MW, Jaarsma C, Nelemans PJ, Bekkers SC, Bucerius J, Leiner T, Crijns HJ, Wildberger JE, Schalla S. Comparison of the prognostic value of negative non-invasive cardiac investigations in patients with suspected or known coronary artery disease-a meta-analysis. *Eur Heart J Cardiovasc Imaging.* 2017 Feb 27. [Epub ahead of print].

8. Cortigiani L, Rigo F, Gherardi S, Bovenzi F, Molinaro S, Picano E, Sicari R. Coronary flow reserve during dipyridamole stress echocardiography predicts mortality. *JACC Cardiovasc Imaging*. 2012;5:1079-85.

9. Munk K, Andersen NH, Terkelsen CJ, Bibby BM, Johnsen SP, Bøtker HE, Nielsen TT, Poulsen SH. Global left ventricular longitudinal systolic strain for early risk assessment in patients with acute myocardial infarction treated with primary percutaneous intervention. *J Am Soc Echocardiogr.* 2012;25:644-51.

10. Gaibazzi N, Bianconcini M, Marziliano N, Parrini I, Conte MR, Siniscalchi C, Faden G, Faggiano P, Pigazzani F, Grassi F, Albertini L. Scar Detection by Pulse-Cancellation Echocardiography: Validation by CMR in Patients With Recent STEMI. *JACC Cardiovasc Imaging*. 2016;9:1239-51.

11. Schroeder S, Achenbach S, Bengel F, Burgstahler C, Cademartiri F, de Feyter P, George R, Kaufmann P, Kopp AF, Knuuti J, Ropers D, Schuijf J, Tops LF, Bax JJ; Working Group Nuclear Cardiology and Cardiac CT; European Society of Cardiology; European Council of Nuclear Cardiology. Cardiac computed tomography: indications, applications, limitations, and training requirements: report of a Writing Group deployed by the Working Group Nuclear Cardiology and Cardiac CT of the European Society of Cardiology and the European Council of Nuclear Cardiology. *Eur Heart J.* 2008;29:531-56.

12. Douglas PS, Hoffmann U, Patel MR, Mark DB, Al-Khalidi HR, Cavanaugh B, Cole J, Dolor RJ, Fordyce CB, Huang M, Khan MA, Kosinski AS, Krucoff MW, Malhotra V, Picard MH, Udelson JE, Velazquez EJ, Yow E, Cooper LS, Lee KL; PROMISE Investigators. Outcomes of anatomical versus functional testing for coronary artery disease. *N Engl J Med.* 2015;372:1291-300.

13. SCOT-HEART investigators. CT coronary angiography in patients with suspected angina due to coronary heart disease (SCOT-HEART): an open-label, parallel-group, multicentre trial. *Lancet.* 2015;385:2383-91.

14. Neglia D, Rovai D, Caselli C, Pietila M, Teresinska A, Aguadé-Bruix S, Pizzi MN, Todiere G, Gimelli A, Schroeder S, Drosch T, Poddighe R, Casolo G, Anagnostopoulos C, Pugliese F, Rouzet F, Le Guludec D, Cappelli F, Valente S, Gensini GF, Zawaideh C, Capitanio S, Sambuceti G, Marsico F, Perrone Filardi P, Fernández-Golfín C, Rincón LM, Graner FP, de Graaf MA, Fiechter M, Stehli J, Gaemperli O, Reyes E, Nkomo S, Mäki M, Lorenzoni V, Turchetti G, Carpeggiani C, Marinelli M, Puzzuoli S, Mangione M, Marcheschi P, Mariani F, Giannessi D, Nekolla S, Lombardi M, Sicari R, Scholte AJ, Zamorano JL, Kaufmann PA, Underwood SR, Knuuti J; EVINCI Study Investigators. Detection of significant coronary artery disease by noninvasive anatomical and functional imaging. *Circ Cardiovasc Imaging*. 2015 Mar;8(3).

15. Yin X, Wang J, Zheng W, Ma J, Hao P, Chen Y. Diagnostic performance of coronary computed tomography angiography versus exercise electrocardiography for coronary artery disease: a systematic review and meta-analysis. *J Thorac Dis.* 2016;8:1688-96.

16. Hoffmann U, Truong QA, Schoenfeld DA, Chou ET, Woodard PK, Nagurney JT, Pope JH, Hauser TH, White CS,

Weiner SG, Kalanjian S, Mullins ME, Mikati I, Peacock WF, Zakroysky P, Hayden D, Goehler A, Lee H, Gazelle GS, Wiviott SD, Fleg JL, Udelson JE; ROMICAT-II Investigators. Coronary CT angiography versus standard evaluation in acute chest pain. *N Engl J Med.* 2012;367:299-308.

17. Pontone G, Andreini D, Baggiano A, Bertella E, Mushtaq S, Conte E, Beltrama V, Guaricci AI, Pepi M. Functional relevance of coronary artery disease by cardiac magnetic resonance and cardiac computed tomography: myocardial perfusion and fractional flow reserve. *Biomed Res Int.* 2015;2015:297696.

18. Ko BS, Cameron JD, Meredith IT, Leung M, Antonis PR, Nasis A, Crossett M, Hope SA, Lehman SJ, Troupis J, DeFrance T, Seneviratne SK. Computed tomography stress myocardial perfusion imaging in patients considered for revascularization: a comparison with fractional flow reserve. *Eur Heart J.* 2012;33:67-77.

19. Nørgaard BL, Leipsic J, Gaur S, Seneviratne S, Ko BS, Ito H, Jensen JM, Mauri L, De Bruyne B, Bezerra H, Osawa K, Marwan M, Naber C, Erglis A, Park SJ, Christiansen EH, Kaltoft A, Lassen JF, Bøtker HE, Achenbach S9; NXT Trial Study Group. Diagnostic performance of noninvasive fractional flow reserve derived from coronary computed tomography angiography in suspected coronary artery disease: the NXT trial (Analysis of Coronary Blood Flow Using CT Angiography: Next Steps). *J Am Coll Cardiol.* 2014;63: 1145-55.

20. Pontone G, Patel MR, Hlatky MA, Chiswell K, Andreini D, Norgaard BL, Byrne RA, Curzen N, Purcell I, Gutberlet M, Rioufol G, Hink U, Schuchlenz HW, Feuchtner G, Gilard M, de Bruyne B, Rogers C, Douglas PS. Rationale and design of the Prospective LongitudinAl Trial of FFRCT: Outcome and Resource IMpacts study. *Am Heart J.* 2015;170:438-46.e44.

21. Douglas PS, Pontone G, Hlatky MA, Patel MR, Norgaard BL, Byrne RA, Curzen N, Purcell I, Gutberlet M, Rioufol G, Hink U, Schuchlenz HW, Feuchtner G, Gilard M, Andreini D, Jensen JM, Hadamitzky M, Chiswell K, Cyr D, Wilk A, Wang F, Rogers C, De Bruyne B; PLATFORM Investigators. Clinical outcomes of fractional flow reserve by computed tomographic angiography-guided diagnostic strategies vs. usual care in patients with suspected coronary artery disease: the prospective longitudinal trial of FFRCT: outcome and resource impacts study. *Eur Heart J.* 2015;36: 3359-67.

22. Andreini D, Pontone G, Mushtaq S, Bartorelli AL, Bertella E, Trabattoni D, Montorsi P, Galli S, Foti C, Annoni A, Bovis F, Ballerini G, Agostoni P, Fiorentini C, Pepi M. Coronary in-stent restenosis: assessment with CT coronary angiography. *Radiology*. 2012;265:410-7.

23. Andreini D, Pontone G, Mushtaq S, Bartorelli AL, Bertella E, Antonioli L, Formenti A, Cortinovis S, Veglia F, Annoni A, Agostoni P, Montorsi P, Ballerini G, Fiorentini C, Pepi M. A long-term prognostic value of coronary CT angiography in suspected coronary artery disease. *JACC Cardiovasc Imaging.* 2012;5:690-701.

24. Motoyama S, Ito H, Sarai M, Kondo T, Kawai H, Nagahara Y, Harigaya H, Kan S, Anno H, Takahashi H, Naruse H, Ishii J,

Hecht H, Shaw LJ, Ozaki Y, Narula J. Plaque Characterization by Coronary Computed Tomography Angiography and the Likelihood of Acute Coronary Events in Mid-Term Follow-Up. *J Am Coll Cardiol.* 2015;66:337-46.

25. Pontone G, Andreini D, Guaricci AI, Guglielmo M, Mushtaq S, Baggiano A, Beltrama V, Trabattoni D, Ferrari C, Calligaris G, Teruzzi G, Fabbiocchi F, Lualdi A, Montorsi P, Bartorelli AL, Pepi M. Rationale and design of the PERFECTION (comparison between stress cardiac computed tomography PERfusion versus Fractional flow rEserve measured by Computed Tomography angiography In the evaluation of suspected cOroNary artery disease) prospective study. *J Cardiovasc Comput Tomogr.* 2016;10:330-4.

26. Andreini D, Pontone G, Mushtaq S, Bertella E, Conte E, Segurini C, Giovannardi M, Baggiano A, Annoni A, Formenti A, Petullà M, Beltrama V, Volpato V, Bartorelli AL, Trabattoni D, Fiorentini C, Pepi M. Diagnostic Accuracy of Rapid Kilovolt Peak–Switching Dual-Energy CT Coronary Angiography in Patients With a High Calcium Score. *JACC Cardiovasc Imaging*. 2015;8:746-8.

27. Cavalcante R, Onuma Y, Sotomi Y, Collet C, Thomsen B, Rogers C, Zeng Y, Tenekecioglu E, Asano T, Miyasaki Y, Abdelghani M, Morel MA, Serruys PW. Non-invasive Heart Team assessment of multivessel coronary disease with coronary computed tomography angiography based on SYNTAX score II treatment recommendations: design and rationale of the randomised SYNTAX III Revolution trial. *EuroIntervention*. 2017;12:2001-8.

28. Berman DS, Kiat H, Maddahi J. The new 99mTc myocardial perfusion imaging agents: 99mTc-sestamibi and 99mTc-teboroxime. *Circulation*. 1991;84:I7-21.

29. Camici PG, Gropler RJ, Jones T, L'Abbate A, Maseri A, Melin JA, Merlet P, Parodi O, Schelbert HR, Schwaiger M, Wijns W. The impact of myocardial blood flow quantitation with PET on the understanding of cardiac diseases. *Eur Heart J.* 1996;17:25-34.

30. Shaw LJ, Hage FG, Berman DS, Hachamovitch R, Iskandrian A. Prognosis in the era of comparative effectiveness research: where is nuclear cardiology now and where should it be? *J Nucl Cardiol.* 2012;19:1026-43.

31. Hachamovitch R. Does ischemia burden in stable coronary artery disease effectively identify revascularization candidates? Ischemia burden in stable coronary artery disease effectively identifies revascularization candidates. *Circ Cardiovasc Imaging*. 2015 May;8(5):discussion p 8.

32. Murthy VL, Naya M, Foster CR, Hainer J, Gaber M, Di Carli G, Blankstein R, Dorbala S, Sitek A, Pencina MJ, Di Carli MF. Improved cardiac risk assessment with noninvasive measures of coronary flow reserve. *Circulation*. 2011;124:2215-24.

33. Maddahi J, Schelbert H, Brunken R, Di Carli M. Role of thallium-201 and PET imaging in evaluation of myocardial viability and management of patients with coronary artery disease and left ventricular dysfunction. *J Nucl Med.* 1994;35:707-15.

34. Bonow RO, Maurer G, Lee KL, Holly TA, Binkley PF, Desvigne-Nickens P, Drozdz J, Farsky PS, Feldman AM, Doenst T,

Michler RE, Berman DS, Nicolau JC, Pellikka PA, Wrobel K, Alotti N, Asch FM, Favaloro LE, She L, Velazquez EJ, Jones RH, Panza JA; STICH Trial Investigators. Myocardial viability and survival in ischemic left ventricular dysfunction. *N Engl J Med.* 2011;364:1617-25.

35. Mc Ardle B, Shukla T, Nichol G, deKemp RA, Bernick J, Guo A, Lim SP, Davies RA, Haddad H, Duchesne L, Hendry P, Masters R, Ross H, Freeman M, Gulenchyn K, Racine N, Humen D, Benard F, Ruddy TD, Chow BJ, Mielniczuk L, DaSilva JN, Garrard L, Wells GA, Beanlands RS; PARR-2 Investigators. Long-Term Follow-Up of Outcomes With F-18-Fluorodeoxyglucose Positron Emission Tomography Imaging-Assisted Management of Patients With Severe Left Ventricular Dysfunction Secondary to Coronary Disease. *Circ Cardiovasc Imaging*. 2016 Sep;9(9).

36. Underwood SR, de Bondt P, Flotats A, Marcassa C, Pinto F, Schaefer W, Verberne HJ. The current and future status of nuclear cardiology: a consensus report. *Eur Heart J Cardiovasc Imaging*. 2014;15:949-55.

37. Bellenger NG, Burgess MI, Ray SG, Lahiri A, Coats AJ, Cleland JG, Pennell DJ. Comparison of left ventricular ejection fraction and volumes in heart failure by echocardiography, radionuclide ventriculography and cardiovascular magnetic resonance. Are they interchangeable? *Eur Heart J.* 2000;21:1387-96.

38. Eitel I, de Waha S, Wöhrle J, Fuernau G, Lurz P, Pauschinger M, Desch S, Schuler G, Thiele H. Comprehensive prognosis assessment by CMR imaging after ST-segment elevation myocardial infarction. *J Am Coll Cardiol.* 2014;64:1217-26.

39. Task Force on the management of ST-segment elevation acute myocardial infarction of the European Society of Cardiology (ESC), Steg PG, James SK, Atar D, Badano LP, Blömstrom-Lundqvist C, Borger MA, Di Mario C, Dickstein K, Ducrocq G, Fernandez-Aviles F, Gershlick AH, Giannuzzi P, Halvorsen S, Huber K, Juni P, Kastrati A, Knuuti J, Lenzen MJ, Mahaffey KW, Valgimigli M, van 't Hof A, Widimsky P, Zahger D. ESC Guidelines for the management of acute myocardial infarction in patients presenting with ST-segment elevation. *Eur Heart J.* 2012;33:2569-619.

40. Greenwood JP, Maredia N, Younger JF, Brown JM, Nixon J, Everett CC, Bijsterveld P, Ridgway JP, Radjenovic A, Dickinson CJ, Ball SG, Plein S. Cardiovascular magnetic resonance and single-photon emission computed tomography for diagnosis of coronary heart disease (CE-MARC): a prospective trial. *Lancet.* 2012; 379:453-60.

41. Greenwood JP, Ripley DP, Berry C, McCann GP, Plein S, Bucciarelli-Ducci C, Dall'Armellina E, Prasad A, Bijsterveld P, Foley JR, Mangion K, Sculpher M, Walker S, Everett CC, Cairns DA, Sharples LD, Brown JM; CE-MARC 2 Investigators. Effect of Care Guided by Cardiovascular Magnetic Resonance, Myocardial Perfusion Scintigraphy, or NICE Guidelines on Subsequent Unnecessary Angiography Rates: The CE-MARC 2 Randomized Clinical Trial. *JAMA*. 2016;316:1051-60.

42. HaafP, Garg P, Messroghli DR, Broadbent DA, Greenwood JP, Plein S. Cardiac T1 Mapping and Extracellular Volume (ECV) in clinical practice: a comprehensive review. *J Cardiovasc Magn Reson.* 2016;18:89.

43. Motwani M, Kidambi A, Sourbron S, Fairbairn TA, Uddin A, Kozerke S, Greenwood JP, Plein S. Quantitative three-dimensional cardiovascular magnetic resonance myocardial perfusion imaging in systole and diastole. *J Cardiovasc Magn Reson.* 2014;16:19.

44. Stone GW, Selker HP, Thiele H, Patel MR, Udelson JE, Ohman EM, Maehara A, Eitel I, Granger CB, Jenkins PL, Nichols M, Ben-Yehuda O. Relationship between infarct size and outcomes following primary PCI: Patient-level analysis from 10 randomized trials. *J Am Coll Cardiol.* 2016;67:1674-83.

45. Pontone G, Andreini D, Bertella E, Loguercio M, Guglielmo M, Baggiano A, Aquaro GD, Mushtaq S, Salerni S, Gripari P, Rossi C, Segurini C, Conte E, Beltrama V, Giovannardi M, Veglia F, Guaricci AI, Bartorelli AL, Agostoni P, Pepi M, Masci PG. Prognostic value of dipyridamole stress cardiac magnetic resonance in patients with known or suspected coronary artery disease: a mid-term follow-up study. *Eur Radiol.* 2016;26:2155-65.

46. Korosoglou G, Gitsioudis G, Voss A, Lehrke S, Riedle N, Buss SJ, Zugck C, Giannitsis E, Osman NE, Katus HA. Strainencoded cardiac magnetic resonance during high-dose dobutamine stress testing for the estimation of cardiac outcomes: comparison to clinical parameters and conventional wall motion readings. *J Am Coll Cardiol.* 2011;58:1140-9.

47. American College of Cardiology Foundation Task Force on Expert Consensus Documents, Hundley WG, Bluemke DA, Finn JP, Flamm SD, Fogel MA, Friedrich MG, Ho VB, Jerosch-Herold M, Kramer CM, Manning WJ, Patel M, Pohost GM, Stillman AE, White RD, Woodard PK. ACCF/ACR/AHA/NASCI/SCMR 2010 expert consensus document on cardiovascular magnetic resonance: a report of the American College of Cardiology Foundation Task Force on Expert Consensus Documents. *J Am Coll Cardiol.* 2010;55:2614-62.

48. Kanwar RK, Chaudhary R, Tsuzuki T, Kanwar JR. Emerging engineered magnetic nanoparticulate probes for molecular MRI of atherosclerosis: how far have we come? *Nanomedicine* (Lond). 2012;7:899-916.

49. Walcher T, Manzke R, Hombach V, Rottbauer W, Wöhrle J, Bernhardt P. Myocardial perfusion reserve assessed by T2-prepared steady-state free precession blood oxygen level-dependent magnetic resonance imaging in comparison to fractional flow reserve. *Circ Cardiovasc Imaging*. 2012;5:580-6.