# Percutaneous left atrial appendage occlusion in patients with atrial fibrillation and left appendage thrombus: feasibility, safety and clinical efficacy



**Giuseppe Tarantini**<sup>1\*</sup>, MD, PhD; Gianpiero D'Amico<sup>1</sup>, MD; Azeem Latib<sup>2,3</sup>, MD; Matteo Montorfano<sup>3</sup>, MD; Patrizio Mazzone<sup>4</sup>, MD; Gaetano Fassini<sup>5</sup>, MD; Anna Maltagliati<sup>5</sup>, MD; Federico Ronco<sup>6</sup>, MD; Salvatore Saccà<sup>7</sup>, MD; Ignatio Cruz-Gonzalez<sup>8</sup>, MD, PhD; Reda Ibrahim<sup>9</sup>, MD; Xavier Freixa<sup>10</sup>, MD, PhD

1. Department of Cardiac, Thoracic and Vascular Sciences, University of Padua, Padua, Italy; 2. Interventional Cardiology Unit, EMO-GVM Centro Cuore Columbus, Milan, Italy; 3. Interventional Cardiology Unit, San Raffaele Scientific Institute, Milan, Italy; 4. Arrhythmia Unit and Electrophysiology Laboratories, San Raffaele Scientific Institute, Milan, Italy; 5. Centro Cardiologico Monzino, Milan, Italy; 6. Cardiovascular Department, Interventional Cardiology, Ospedale dell'Angelo, Mestre-Venezia, Italy; 7. Cardiology Department, Mirano General Hospital, Mirano, Italy; 8. University Hospital of Salamanca, Salamanca, Spain; 9. Montreal Heart Institute, University of Montreal, Montreal, Quebec, Canada; 10. Department of Cardiology, Hospital Clinic of Barcelona, University of Barcelona, Barcelona, Spain

G. Tarantini and G. D'Amico contributed equally to this work.

#### **KEYWORDS**

- atrial fibrillation
- left atrial
- appendage closure • prior stroke

#### Abstract

**Aims:** The aim of this study was to investigate the feasibility, safety and efficacy of percutaneous closure for prevention of thromboembolic events in patients with atrial fibrillation (AF) and left atrial appendage (LAA) thrombus.

**Methods and results:** The study included consecutive patients with AF and LAA thrombus who underwent transcatheter occlusion in eight high-volume centres. Clinical and transoesophageal echocardiography (TEE) follow-up was carried out as per each centre's protocol. Twenty-eight patients were included. The location of the LAA thrombus was distal in 100% of cases. Technical and procedural success was achieved in all patients. A cerebral protection device was used in six cases. There were no periprocedural adverse events. Follow-up was complete in all patients (total 32 patient-years). No death or thromboembolic events were reported. There was one major bleeding during follow-up. Among the 23 patients undergoing TEE, device thrombosis was present in one patient. No significant peri-device leaks were observed.

**Conclusions:** In this multicentre study, percutaneous closure in selected patients with distal LAA thrombus appears to be feasible and safe, and is associated with high procedural success and a favourable outcome for the prevention of AF-related thromboembolism. Special implant techniques avoiding mechanical mobilisation of the thrombotic mass and the liberal use of cerebral embolic protection devices are recommended.

DOI: 10.4244/EIJ-D-17-00777

\*Corresponding author: Department of Cardiac, Thoracic and Vascular Sciences, University of Padua, Via Giustiniani, 2, 35128 Padua, Italy. E-mail: giuseppe.tarantini.1@gmail.com

#### Introduction

Atrial fibrillation (AF) is the most common arrhythmia and is associated with a significant risk of stroke<sup>1</sup>. The major cardioembolic source in non-valvular AF is the left atrial appendage (LAA)<sup>2</sup>. Therefore, appropriate anticoagulation is the established strategy for stroke prevention with mortality benefits in patients with AF regardless of rhythm control<sup>3</sup>. Percutaneous closure of the LAA provides a potential alternative therapy to oral anticoagulation (OAC) therapy for stroke prophylaxis in patients with AF, especially in those who cannot tolerate anticoagulants or who are at high risk of major bleeding<sup>4,5</sup>. The presence of persistent LAA thrombus despite appropriate antithrombotic therapy or in patients with a contraindication to systemic OAC is a major concern, as these patients are at an even higher risk of embolic complications. Thus far, there is no valid alternative other than antithrombotic therapy intensification with the subsequent haemorrhagic risk or open heart surgery in patients generally with several additional comorbidities. In this sense, percutaneous LAA device occlusion might represent a valid alternative in selected patients with LAA thrombus. Thus, the aim of this study was to report the feasibility, safety and efficacy of percutaneous LAA occlusion in patients with AF and LAA thrombus.

### Methods

#### STUDY POPULATION

The study included consecutive patients with AF and LAA thrombus who underwent transcatheter occlusion in high-volume centres. Data collected from each centre were transferred to a dedicated database and analysed retrospectively. The following variables were collected: demographics, baseline characteristics, indications for LAA closure, CHA<sub>2</sub>DS<sub>2</sub>-VASc score, HAS-BLED score, baseline antithrombotic medication, procedure, periprocedural adverse events, clinical follow-up, and transoesophageal echocardiography (TEE) follow-up, when available. All patients provided written informed consent before the procedure.

#### PROCEDURAL DESCRIPTION AND CLINICAL ENDPOINTS

Details regarding the procedure have been published elsewhere<sup>6</sup>. TEE and computed tomography (CT) were the most frequently applied imaging modalities for LAA thrombus evaluation and to assist proper sizing of the device<sup>7,8</sup>. The device implantation and the result of the procedure were mainly based on fluoroscopy and TEE or, alternatively, intracardiac echocardiography (ICE)9. The selection of the LAA occlusion device and the use of cerebral protection systems were left to the individual operator's judgement. Definitions and clinical endpoints were defined according to the Munich consensus document<sup>10</sup>. Technical success was defined as successful deployment of the device, while procedural success was defined as technical success without procedure-related complications<sup>10</sup>. Pericardial effusion/tamponade was considered significant if drainage was required. Bleeding was defined according to Bleeding Academic Research Consortium (BARC) criteria<sup>11</sup>. Events were labelled as periprocedural if they occurred within seven days of the LAA closure procedure or before hospital discharge. The choice and

duration of antithrombotic therapy were individualised depending on patient history, indication for LAA occlusion, and physician preference. Clinical follow-up for subjects was not pre-specified but carried out as per each institution's standard practice. All outcomes were adjudicated locally without an independent events committee. TEE to confirm appropriate device implantation and to exclude residual device-related leak or thrombosis was performed according to the protocol of each centre or if clinically indicated.

#### STATISTICAL ANALYSIS

All data were analysed with SPSS, Version 24 (IBM Corp., Armonk, NY, USA). The normality of the distribution for continuous variables was tested using the Shapiro-Wilk test. Continuous variables were presented as means±standard deviation and, in case of non-normal distribution, as median and interquartile range (IOR) or minimum-maximum range, as appropriate. Categorical variables were presented as frequencies and percentages. Technical and procedural success rates were calculated as percentages of the total number of patients. Patient-years were calculated as the product of patient number and the mean years of follow-up. Rates of stroke/bleeding events were calculated as number of events per 100 patient-years. The individual patient annual risk for stroke and bleeding was recorded based on each subject's CHA<sub>2</sub>DS<sub>2</sub>-VASc and HAS-BLED score and then the median risk score for the study population was calculated. The annual risk of stroke and bleeding was then extrapolated from published risk score literature in order to determine relative risk reductions<sup>12,13</sup>.

#### Results

#### POPULATION

A total of 28 patients from eight high-volume centres (≥20 procedures/year) were included. All thrombi were confined to the distal part of the LAA except in two cases, in which they were located in the mid-to-distal portion of the LAA (Figure 1). Baseline patient characteristics are summarised in Table 1. The median age was 72 years, and 10 patients (35.7%) were >75 years old. Permanent AF was present in 21 patients (75%), whereas nine (32%) had a history of stroke/TIA. The median CHA, DS, -VASc score was 4. Based on the CHA, DS,-VASc score, the expected annual risk of thromboembolism was 7.8%. The median HAS-BLED score was 3. A score of  $\geq$ 3 was present in 20 patients (71.4%). The predicted annual risk of major bleeding was 5.8%. The main indication for LAA closure (Table 2) was a history of previous major bleeding (53.6%), followed by thromboembolism on OAC associated with persistent LAA thrombus ("malignant LAA") despite adequate pharmacological therapy (28.6%).

#### PROCEDURAL AND IN-HOSPITAL OUTCOMES

As shown in **Table 3**, general anaesthesia was used in the majority of cases. In order to prevent thrombus dislodgement during the procedure, any contrast injection, guidewire or catheter manipulation in the LAA was avoided or reduced to a minimum ("no-touch technique") (Figure 2). In fact, left atrium contrast injection was

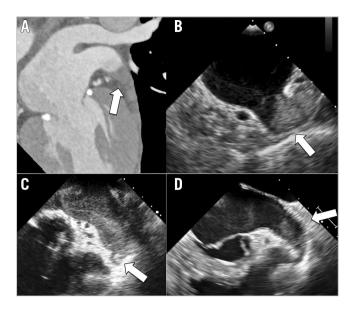

**Figure 1.** Case examples of patients with left atrial appendage thrombus. Preprocedural cardiac computed tomography (A) and transoesophageal echocardiography (B to D) showing distal appendage thrombus (arrow).

#### Table 1. Patient baseline characteristics.

Pat	ient characteristics		
Age, years, median (range	72 (37-86)		
Male, n (%)		14 (50)	
Hypertension, n (%)		21 (75)	
Dyslipidaemia, n (%)		9 (32.1)	
Diabetes mellitus, n (%)		10 (35.7)	
Smoking (actual or <1 year), n (%)		0 (0)	
Chronic kidney disease, n	(%)	10 (35.7)	
Requiring dialysis, n (	(%)	3 (10.7)	
Glomerular filtration rate, mL/min/1.73 m <sup>2</sup> , median (range)		58 (5-115)	
Congestive heart failure or LV dysfunction, n (%)		10 (35.7)	
Left ventricular ejection fr	action, %, median (range)	54.5 (20-70)	
Bleeding history, n (%)		13 (46.4)	
Atrial fibrillation type	Paroxysmal, n (%)	3 (10.7)	
	Persistent, n (%)	4 (14.3)	
	Permanent, n (%)	21 (75)	
Pacemaker or ICD, n (%)		8 (28.6)	
Previous MI, n (%)		5 (17.9)	
Previous coronary revascu	larisation, n (%)	5 (17.9)	
PCI, n (%)		4 (14.3)	
PCI and CABG, n (%)		1 (3.6)	
Prior ischaemic stroke or TIA, n (%)		9 (32.1)	
Prior haemorrhagic stroke, n (%)		6 (21.4)	
Peripheral vascular disease, n (%)		7 (25)	
CHA <sub>2</sub> DS <sub>2</sub> -VASc, median (IQR)		4 (3-6)	
HAS-BLED, median (IQR)		3 (2-4)	
CABG: coronary artery bypass graft: ICD: implantable cardiac			

CABG: coronary artery bypass graft; ICD: implantable cardiac defibrillator; IQR: interquartile range; LV: left ventricle; MI: myocardial infarction; PCI: percutaneous coronary intervention; TIA: transient ischaemic attack

#### Table 2. Indications for LAA closure.

N (%)		
15 (53.6)		
8 (28.6)		
5 (17.9)		
2 (7.1)		
8 (28.6)		
3 (10.7)		
2 (7.1)		
Data are expressed as absolute values and percentages. INR: international normalised ratio; LAA: left atrial appendage		

#### Table 3. Procedural characteristics.

Procedural characteristics				
Anaesthesia type	Conscious sedation	3 (10.7%)		
	General anaesthesia	25 (89.3%)		
Device type	WATCHMAN	2 (7.1%)		
	AMPLATZER Cardiac Plug	7 (25%)		
	AMPLATZER Amulet	15 (53.6%)		
	LAmbre	4 (14.3%)		
Device deployed at first attempt		26 (92.9%)		
Contrast medium injection in left atrium		16 (57.1%)		
Medium contrast use, ml, median (range)		45 (0-300)		
Cerebral protection device use		6 (21.4%)		
Technical success		28 (100%)		
Procedural success		28 (100%)		

reported in only 57% of cases. The most commonly used device was the AMPLATZER<sup>™</sup> Amulet<sup>™</sup> (54% of cases), followed by the AMPLATZER<sup>™</sup> Cardiac Plug (both St. Jude Medical, St. Paul, MN, USA) and LAmbre<sup>™</sup> (Lifetech Scientific [Shenzhen] Co., Ltd. Shenzhen, China). The device was deployed at the first attempt in 26/28 cases (93%). A cerebral protection device was used in six cases (21.4%), including four cases with the TriGUARD<sup>™</sup> (Keystone Heart, Tampa, FL, USA), one case with the Sentinel<sup>™</sup> (Claret Medical, Santa Rosa, CA, USA), and one case with the FilterWire EZ<sup>™</sup> (Boston Scientific, Marlborough, MA, USA). In one case, on visual examination, small debris were captured in the cerebral protection devices at the end of the procedure. Both technical and procedural success was achieved in all patients. No periprocedural adverse events were reported. In-hospital median length of stay was 3.5 (IQR 2-6.75) days.

#### **CLINICAL OUTCOMES**

Clinical follow-up was complete in all patients. Median followup was 255 days (IQR 106-646 days), resulting in a total of 32 patient-years. **Table 4** summarises the changes in antithrombotic medication between baseline and last follow-up. No death

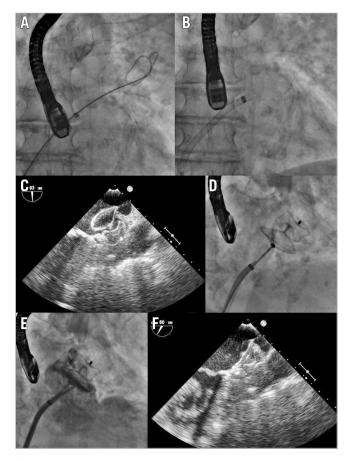

**Figure 2.** Step-by-step left atrial appendage (LAA) closure strategy. A) A stiff guidewire was positioned into the left upper pulmonary vein (LUPV). B) The transseptal sheath was advanced over the guidewire into the LUPV and then it was exchanged for the delivery sheath, which was then pulled back gently from the vein and moved forward towards the LAA ostium. The AMPLATZER Amulet device was deployed without the delivery sheath entering deeply into the left atrial appendage, and its stability was confirmed by a sustained "tug test" at transoesophageal echocardiography (TEE) (C) and fluoroscopy (D). Well-deployed LAA occlusion device was confirmed by final angiography (E) and TEE (F).

## Table 4. Changes in antithrombotic medication between baseline and last follow-up.

Antithrombotic therapy		Baseline	Discharge	Last follow-up		
Oral anticoagulant		15 (53.5)	8 (28.5)	11 (39.3)		
Warfarin		9 (32.1)	6 (21.4)	8 (28.5)		
Novel OAC drugs		6 (21.4)	2 (7.1)	3 (10.7)		
Low molecular weight heparin		7 (25)	5 (17.9)	1 (3.6)		
Dual anti	Dual antiplatelet therapy		11 (39.3)	2 (7.1)		
Single antiplatelet therapy (aspirin or clopidogrel)		2 (7.1)	1 (3.6)	14 (50)		
Other	Aspirin and novel OAC drug	0 (0)	2 (7.1)	0 (0)		
	Aspirin and warfarin	1 (3.6)	0 (0)	0 (0)		
	Dual antiplatelet therapy and warfarin	1 (3.6)	1 (3.6)	0 (0)		
None		1 (3.6)	0 (0)	0 (0)		
Data are expressed as absolute values and percentages.						

or systemic embolic events were reported. There was one major bleeding (BARC criteria 3a) at follow-up.

#### TRANSOESOPHAGEAL ECHOCARDIOGRAPHIC FOLLOW-UP

During follow-up, TEE was performed in 23 patients (82.1% of cases). Device thrombus was identified in one case (4.3% of evaluated patients), observed 23 months after LAA occlusion. The thrombosis was asymptomatic. The patient, discharged on dual antiplatelet therapy, started warfarin, and device thrombus resolution was confirmed at control TEE. No significant peri-device leaks (jet width >5 mm) were observed, while minor leaks were found in two patients (8.7%).

#### Discussion

The main finding of this multicentre, international study is that percutaneous LAA closure appears feasible and safe, and is associated with favourable outcomes for the prevention of thromboembolic events in selected patients with distal LAA thrombus that persists despite appropriate antithrombotic therapy, or who cannot take OAC.

It has been reported that the incidence of LAA thrombus on TEE among patients scheduled for AF ablation who have been adequately anticoagulated is up to 11% in patients with a CHADS2 score of 4-6<sup>14</sup>. Therefore, the prevalence of LAA thrombus may be higher in patients referred for LAA closure indication, as they have a high CHA<sub>2</sub>DS<sub>2</sub>-VASc score and often cannot be adequately treated with OAC. The presence of a thrombus in the LAA is considered a contraindication to percutaneous LAA occlusion, as manipulation of catheters, guidewires, sheaths or devices in the LAA may lead to systemic embolisation. Consequently, patients with known LAA thrombus have been excluded from percutaneous LAA closure studies. Our study population was at high bleeding risk (HAS-BLED 3), presented contraindications to anticoagulation, or LAA thrombus persisted despite adequate pharmacological treatment (notably anticoagulant and/or antiplatelet therapy was present at baseline in 27/28 patients). Intensification of antithrombotic therapy or surgical excision of the LAA would have been the only alternatives for reducing the risk of cardioembolic events in these cases, but was often not feasible due to the high haemorrhagic or surgical risk, respectively.

Available data about LAA closure in patients with thrombus are sparse and limited to case reports and very small case series **(Table 5)**<sup>15-25</sup>. These have all reported procedural success using a minimal manipulation implantation technique or inconstant use of a cerebral embolic protection device. To the best of our knowledge, our study is the largest reported series of percutaneous LAA closure in patients with known LAA thrombus.

In the present cohort, device implantation was successful in all cases, comparable to success rates recently reported from recent large all-comers multicentre studies ( $\approx$ 99%)<sup>26,27</sup>. Of note, the use of cerebral protection systems was not constant and was based on operator preference more than thrombus location/character-istics. The use of such devices, in fact, needs arterial vascular access and device manipulation in the aortic arch, and prolongs

First author (year)	Treated patients	Indication	Device	Cerebral protection device
Yadav et al (2017) <sup>25</sup>	N=2	In one case persistent thrombus despite 3 weeks of LMWH treatment; in one case OAC contraindication due to gastrointestinal bleeds	WATCHMAN	+
Del Furia et al (2017) <sup>24</sup>	N=1	Prior brachial artery embolism and high bleeding risk; LAA thrombus persisting after 8 weeks of triple therapy	AMPLATZER Amulet	+
Saccà et al (2017) <sup>23</sup>	N=1	Intracranial haemorrhage during dabigatran treatment; LAA thrombus persisting after one month of LMWH	WATCHMAN	+
Lange et al (2016) <sup>22</sup>	N=1	Previous stroke; LAA thrombus persisting after 2 months of VKA therapy	AMPLATZER Amulet	-
Dugo et al (2016) <sup>21</sup>	N=1	Ischaemic stroke due to LAA thrombus persisting after 4 months of VKA therapy	AMPLATZER Amulet	-
Bellmann et al (2017) <sup>20</sup>	N=1	Previous intracranial haemorrhage; ischaemic stroke due to LAA thrombus persisting after 6 months of dabigatran	AMPLATZER Amulet	_
Aytemir et al (2016) <sup>19</sup>	N=1	Previous gastrointestinal bleeding; LAA thrombus	AMPLATZER Amulet	-
Jalal et al (2016) <sup>18</sup>	N=3	In 2 cases persistent thrombus despite OAC; in one case OAC contraindication due to intracranial haemorrhage	ACP in one case Amulet in two cases	-
Cammalleri et al (2016) <sup>16</sup>	N=1	Previous cerebrovascular accidents and percutaneous coronary intervention, contraindications to OAC and persistent thrombus despite 3 months of low LMWH	AMPLATZER Amulet	+
Meincke et al (2015) <sup>17</sup>	N=2	Not specified	WATCHMAN	+
Pak et al (2013) <sup>15</sup>	N=1	Thromboembolic event due to LAA thrombus persisting after 3 years of VKA therapy	ACP	-
ACP: AMPLATZER Cardiac Plug; LAA: left atrial appendage; LMWH: low molecular weight heparin; N: number; OAC: oral anticoagulant; VKA: vitamin K antagonist				

Table 5. Available data on LAA occlusion containing thrombus.

the duration of the procedure, which may increase the risk of periprocedural complications in such fragile patients, especially when used by low-volume operators. Moreover, embolic events can occur despite the use of these devices, as these filters do not prevent embolisation events in coronary, renal, mesenteric and femoral arteries, which may be easier to manage percutaneously or surgically<sup>28</sup>. However, these devices are successful in preventing the most devastating complication that could occur in this cohort of patients, i.e., embolic stroke. Considering the added protection given by cerebral embolic devices, we do not see a valid reason not to use them routinely in this high-risk group of patients, if they are available. The costs of the device are the main limitation to its routine use. On the other hand, all procedures were carried out without any or with only minimal catheter or guidewire manipulation or direct contrast medium injection in the LAA. The exchange between the transseptal sheath and the delivery sheath was performed in the left upper pulmonary vein using a stiff guidewire. The wire and sheath were advanced carefully using fluoroscopy and, above all, TEE or ICE guidance, to avoid inadvertently entering the LAA. This, along with the skill and experience of operators, may be associated with the high technical and procedural success rates and the fact that no periprocedural embolic events occurred. This last observation is in line with what was initially observed with LAA occlusion experience in the PROTECT AF (WATCHMAN Left Atrial Appendage System for Embolic Protection in Patients With Atrial Fibrillation) trial<sup>29</sup>, and in the Continued Access Protocol

registry<sup>30</sup>, where operator-related experience was associated with a decrease in the rate of complications over time. However, the authors of the present study believe that this type of intervention should only be reserved to very experienced operators, as limited device manipulation in the LAA is mandatory to avoid thrombus dislodgement.

No thromboembolic events were reported at follow-up, resulting in a 100% reduction in the rate of stroke/TIA/systemic thromboembolism, compared with the expected rate of 7.8 events per 100 patient-years, according to a median CHA<sub>2</sub>DS<sub>2</sub>-VASc score of 4<sup>12</sup> (Figure 3). However, the expected rate of thromboembolic events based on the CHA, DS, -VASc score might underestimate the real risk of this population, which was higher, considering the presence of LAA thrombosis. The expected annual rate of major bleeding was 5.8%13. The observed annual rate of major bleeding in our study was 3.1% (1/32 patient-years), which corresponds to a 47% risk reduction compared to the rate that would have been expected during vitamin K antagonist (VKA) therapy based on a comparable HAS-BLED score (Figure 3). This finding was consistent with the risk reduction in the annual rate of major bleeding reported in a large all-comers registry for both devices, the AMPLATZER Cardiac Plug and the WATCHMAN® (Boston Scientific) (61% and 48%, respectively)<sup>5,26</sup>. Notwithstanding this, the observed relative reduction in our population may be somewhat overestimated, as the expected rate is calculated assuming VKA use, thus limiting the utility in calculating an imputed benefit in patients who cannot take anticoagulant therapy. In this regard,

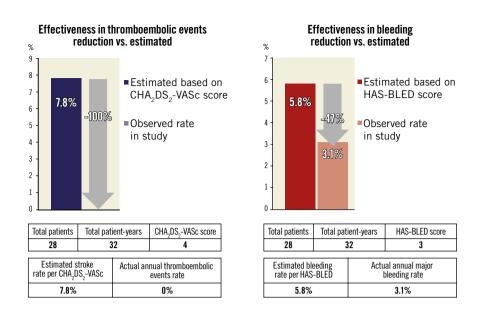

**Figure 3.** *Effectiveness of left atrial appendage occlusion in reduction of thromboembolism and bleeding based on annual rate predicted by CHA*<sub>2</sub>*DS*<sub>2</sub>*-VASc score and HAS-BLED score, respectively.* 

we observed a large variability in antithrombotic regimen immediately after the procedure and during follow-up, which reflects: 1) the lack of consensus about the optimal pharmacological strategy to adopt after percutaneous LAA closure, and 2) the absence of any OAC contraindication in 11 patients, in whom the anticoagulant therapy was maintained after the procedure.

#### Limitations

This is a non-randomised, retrospective, observational study. There was no control group. CT/TEE LAA baseline imaging features were not available. The techniques and tools for device implantation were left to operators' discretion. TEE follow-up was not available for all patients. The clinical and TEE results were self-reported without independent adjudication. Brain magnetic resonance imaging or dedicated neurologic assessment was not systematically performed, thus subclinical micro-embolisation and silent brain ischaemia could not be ruled out. Because of the relatively small sample size, our results are not generalisable and do not permit identifying the ideal candidate for this procedure, as this was a highly selected group of patients with distal (or mid-to-distal) LAA thrombus treated by experienced operators in high-volume centres<sup>31</sup>.

#### Conclusions

The results of this multicentre experience show that, in selected cases of patients with distal LAA thrombosis in whom OAC is ineffective or contraindicated, percutaneous LAA occlusion seems to be feasible, safe and effective to prevent AF-related thromboembolic events and as such it should not be considered contraindicated. Further studies are needed with larger sample sizes and longer follow-up periods to confirm these findings and to assess the overall safety of the procedure.

#### Impact on daily practice

The presence of left atrial appendage thrombus is generally considered a contraindication to transcatheter closure. However, in selected cases, when various antithrombotic therapies fail to resolve a left atrial appendage thrombus or in patients unable to take oral anticoagulants, percutaneous device occlusion may serve as a bail-out strategy to prevent thromboembolic events. Special implant techniques avoiding mechanical mobilisation of the thrombotic mass and the use of cerebral embolic protection devices are recommended.

#### **Conflict of interest statement**

The authors have no conflicts of interest to declare.

#### References

1. Benjamin EJ, Blaha MJ, Chiuve SE, Cushman M, Das SR, Deo R, de Ferranti SD, Floyd J, Fornage M, Gillespie C, Isasi CR, Jiménez MC, Jordan LC, Judd SE, Lackland D, Lichtman JH, Lisabeth L, Liu S, Longenecker CT, Mackey RH, Matsushita K, Mozaffarian D, Mussolino ME, Nasir K, Neumar RW, Palaniappan L, Pandey DK, Thiagarajan RR, Reeves MJ, Ritchey M, Rodriguez CJ, Roth GA, Rosamond WD, Sasson C, Towfighi A, Tsao CW, Turner MB, Virani SS, Voeks JH, Willey JZ, Wilkins JT, Wu JH, Alger HM, Wong SS, Muntner P; American Heart Association Statistics Committee and Stroke Statistics Subcommittee. Heart Disease and Stroke Statistics-2017 Update: A Report From the American Heart Association. *Circulation.* 2017;135:e146-e603.

2. Blackshear JL, Odell JA. Appendage obliteration to reduce stroke in cardiac surgical patients with atrial fibrillation. *Ann Thorac Surg.* 1996;61:755-9.

3. Kirchhof P, Benussi S, Kotecha D, Ahlsson A, Atar D, Casadei B, Castella M, Diener HC, Heidbuchel H, Hendriks J, Hindricks G, Manolis AS, Oldgren J, Popescu BA, Schotten U, Van Putte B, Vardas P, Agewall S, Camm J, Baron Esquivias G, Budts W, Carerj S, Casselman F, Coca A, De Caterina R, Deftereos S, Dobrev D, Ferro JM, Filippatos G, Fitzsimons D, Gorenek B, Guenoun M, Hohnloser SH, Kolh P, Lip GY, Manolis A, McMurray J, Ponikowski P, Rosenhek R, Ruschitzka F, Savelieva I, Sharma S, Suwalski P, Tamargo JL, Taylor CJ, Van Gelder IC, Voors AA, Windecker S, Zamorano JL, Zeppenfeld K. 2016 ESC Guidelines for the management of atrial fibrillation developed in collaboration with EACTS. *Eur Heart J.* 2016;37:2893-962.

4. Holmes DR Jr, Doshi SK, Kar S, Price MJ, Sanchez JM, Sievert H, Valderrabano M, Reddy VY. Left Atrial Appendage Closure as an Alternative to Warfarin for Stroke Prevention in Atrial Fibrillation: A Patient-Level Meta-Analysis. *J Am Coll Cardiol.* 2015;65:2614-23.

5. Tzikas A, Shakir S, Gafoor S, Omran H, Berti S, Santoro G, Kefer J, Landmesser U, Nielsen-Kudsk JE, Cruz-Gonzalez I, Sievert H, Tichelbäcker T, Kanagaratnam P, Nietlispach F, Aminian A, Kasch F, Freixa X, Danna P, Rezzaghi M, Vermeersch P, Stock F, Stolcova M, Costa M, Ibrahim R, Schillinger W, Meier B, Park JW. Left atrial appendage occlusion for stroke prevention in atrial fibrillation: multicentre experience with the AMPLATZER Cardiac Plug. *EuroIntervention*. 2016;11:1170-9.

6. Saw J, Lempereur M. Percutaneous left atrial appendage closure: procedural techniques and outcomes. *JACC Cardiovasc Interv.* 2014;7:1205-20.

7. Saric M, Armour AC, Arnaout MS, Chaudhry FA, Grimm RA, Kronzon I, Landeck BF, Maganti K, Michelena HI, Tolstrup K. Guidelines for the Use of Echocardiography in the Evaluation of a Cardiac Source of Embolism. *J Am Soc Echocardiogr.* 2016;29:1-42.

8. Donal E, Lip GY, Galderisi M, Goette A, Shah D, Marwan M, Lederlin M, Mondillo S, Edvardsen T, Sitges M, Grapsa J, Garbi M, Senior R, Gimelli A, Potpara TS, Van Gelder IC, Gorenek B, Mabo P, Lancellotti P, Kuck KH, Popescu BA, Hindricks G, Habib G, Cardim NM, Cosyns B, Delgado V, Haugaa KH, Muraru D, Nieman K, Boriani G, Cohen A. EACVI/EHRA Expert Consensus Document on the role of multi-modality imaging for the evaluation of patients with atrial fibrillation. *Eur Heart J Cardiovasc Imaging*. 2016;17:355-83.

9. Fassini G, Dello Russo A, Conti S, Tondo C. An alternative transseptal intracardiac echocardiography strategy to guide left atrial appendage closure: the first described case. *J Cardiovasc Electrophysiol.* 2014;25:1269-71.

10. Tzikas A, Holmes DR Jr, Gafoor S, Ruiz CE, Blomström-Lundqvist C, Diener HC, Cappato R, Kar S, Lee RJ, Byrne RA, Ibrahim R, Lakkireddy D, Soliman OI, Näbauer M, Schneider S, Brachman J, Saver JL, Tiemann K, Sievert H, Camm AJ, Lewalter T. Percutaneous left atrial appendage occlusion: the Munich consensus document on definitions, endpoints and data collection requirements for clinical studies. *EuroIntervention*. 2016;12:103-11. 11. Mehran R, Rao SV, Bhatt DL, Gibson CM, Caixeta A, Eikelboom J, Kaul S, Wiviott SD, Menon V, Nikolsky E, Serebruany V, Valgimigli M, Vranckx P, Taggart D, Sabik JF, Cutlip DE, Krucoff MW, Ohman EM, Steg PG, White H. Standardized bleeding definitions for cardiovascular clinical trials: a consensus report from the Bleeding Academic Research Consortium. *Circulation.* 2011;123:2736-47.

12. Friberg L, Rosenqvist M, Lip GY. Evaluation of risk stratification schemes for ischaemic stroke and bleeding in 182 678 patients with atrial fibrillation: the Swedish Atrial Fibrillation cohort study. *Eur Heart J.* 2012;33:1500-10.

13. Lip GY, Frison L, Halperin JL, Lane DA. Comparative validation of a novel risk score for predicting bleeding risk in anticoagulated patients with atrial fibrillation: the HAS-BLED (Hypertension, Abnormal Renal/Liver Function, Stroke, Bleeding History or Predisposition, Labile INR, Elderly, Drugs/Alcohol Concomitantly) score. *J Am Coll Cardiol.* 2011;57:173-80.

14. Puwanant S, Varr BC, Shrestha K, Hussain SK, Tang WH, Gabriel RS, Wazni OM, Bhargava M, Saliba WI, Thomas JD, Lindsay BD, Klein AL. Role of the CHADS2 score in the evaluation of thromboembolic risk in patients with atrial fibrillation undergoing transesophageal echocardiography before pulmonary vein isolation. *J Am Coll Cardiol.* 2009;54:2032-9.

15. Pak HN, Shim CY, Kim JS, Park JW, Jang Y. Self-expandable device for percutaneous closing of left atrial appendage with organized thrombus in a patient with permanent atrial fibrillation. *Can J Cardiol.* 2013;29:1329.e1-1329.e3.

16. Cammalleri V, Ussia GP, Muscoli S, De Vico P, Romeo F. Transcatheter occlusion of left atrial appendage with persistent thrombus using a trans-radial embolic protection device. *J Cardiovasc Med (Hagerstown).* 2016;17 Suppl 2:e224.

17. Meincke F, Kreidel F, von Wedel J, Schäfer U, Kuck KH, Bergmann MW. Percutaneous left atrial appendage closure in patients with left atrial appendage thrombus. *EuroIntervention*. 2015;10:1208.

18. Jalal Z, Iriart X, Dinet ML, Selly JB, Tafer N, Renou P, Sibon I, Thambo JB. Extending percutaneous left atrial appendage closure indications using the AMPLATZER<sup>™</sup> Cardiac Plug device in patients with persistent left atrial appendage thrombus: The thrombus trapping technique. *Arch Cardiovasc Dis.* 2016;109:659-66.

19. Aytemir K, Aminian A, Asil S, Canpolat U, Kaya EB, Şahiner L, Evranos B, Yorgun H, Özer N. First case of percutaneous left atrial appendage closure by amulet<sup>TM</sup> device in a patient with left atrial appendage thrombus. *Int J Cardiol.* 2016;223:28-30.

20. Bellmann B, Rillig A, Leistner DM, Kasner M, Skurk C, Landmesser U, Park JW. Left atrial appendage closure in a patient with left atrial appendage thrombus using a novel fish ball technique. *Int J Cardiol.* 2017;234:146-9.

21. Dugo D, Bordignon S, Konstantinou A, Perrotta L, Fürnkranz A, Chun JK, Schmidt B. Locked Away: Percutaneous Closure of a Malignant Left Atrial Appendage to Constrain an Unresolvable Thrombus. *Circ Arrhythm Electrophysiol.* 2016;9: e004127. 22. Lange M, Bültel H, Weglage H, Löffeld P, Wichter T. Closure of Left Atrial Appendage With Persistent Distal Thrombus Using an Amplatzer Amulet Occluder. *J Invasive Cardiol.* 2016;28:E75-6.

23. Saccà S, Ferro J, Umemoto T, Turri R, Penzo C, Pacchioni A. A New Strategy for Transcatheter Left Atrial Appendage Closure With Cerebral Embolic Protection in Patient With Left Auricular Thrombosis and Total Contraindication to Long-Term Anticoagulation. *J Invasive Cardiol.* 2017;29:E37-8.

24. Del Furia F, Ancona MB, Giannini F, Jabbour RJ, Regazzoli D, Mangieri A, Latib A, Colombo A, Montorfano M. First-in-man Percutaneous LAA Closure With an Amplatzer Amulet and TriGuard Embolic Protection Device in a Patient With LAA Thrombus. *J Invasive Cardiol.* 2017;29:E51-E52.

25. Yadav PK, Wang DD, Eng MH, O'Neill WW. Watchman in ascending aorta for systemic protection (WAASP): Novel use of Watchman in ascending aorta for embolic protection-first in man. *Catheter Cardiovasc Interv.* 2017 May 4. [Epub ahead of print].

26. Boersma LV, Ince H, Kische S, Pokushalov E, Schmitz T, Schmidt B, Gori T, Meincke F, Protopopov AV, Betts T, Foley D, Sievert H, Mazzone P, De Potter T, Vireca E, Stein K, Bergmann MW; EWOLUTION Investigators. Efficacy and Safety of Left Atrial Appendage Closure with WATCHMAN in Patients with or without Contraindication to Oral Anticoagulation: 1-year follow-up outcome data of the EWOLUTION trial. *Heart Rhythm.* 2017;14: 1302-08.

27. Landmesser U, Schmidt B, Nielsen-Kudsk JE, Lam SCC, Park JW, Tarantini G, Cruz-Gonzalez I, Geist V, Della Bella P, Colombo A, Zeus T, Omran H, Piorkowski C, Lund J, Tondo C, Hildick-Smith D. Left atrial appendage occlusion with the AMPLATZER Amulet device: periprocedural and early clinical/ echocardiographic data from a global prospective observational study. *EuroIntervention*. 2017;13:867-76.

28. Vos JA, van den Berg JC, Ernst SM, Suttorp MJ, Overtoom TT, Mauser HW, Vogels OJ, van Heesewijk HP, Moll FL, van der Graaf Y, Mali WP, Ackerstaff RG. Carotid angioplasty and stent placement: comparison of transcranial Doppler US data and clinical outcome with and without filtering cerebral protection devices in 509 patients. *Radiology*. 2005;234:493-9.

29. Holmes DR, Reddy VY, Turi ZG, Doshi SK, Sievert H, Buchbinder M, Mullin CM, Sick P; PROTECT AF Investigators. Percutaneous closure of the left atrial appendage versus warfarin therapy for prevention of stroke in patients with atrial fibrillation: a randomised non-inferiority trial. *Lancet.* 2009;374: 534-42.

30. Reddy VY, Holmes D, Doshi SK, Neuzil P, Kar S. Safety of percutaneous left atrial appendage closure: results from the Watchman Left Atrial Appendage System for Embolic Protection in Patients with AF (PROTECT AF) clinical trial and the Continued Access Registry. *Circulation*. 2011;123:417-24.

31. Kavinsky CJ, Kusumoto FM, Bavry AA, Bailey SR, Ellenbogen KA, Hess PL, Lustgarten DL, Moussa ID, Spies C. SCAI/ACC/HRS Institutional and Operator Requirements for Left Atrial Appendage Occlusion. *J Am Coll Cardiol.* 2016;67: 2295-305.