# **Overview** and proposed terminology for the reverse controlled antegrade and retrograde tracking (reverse CART) techniques



**Shunsuke Matsuno**<sup>1\*</sup>, MD; Etsuo Tsuchikane<sup>2</sup>, MD, PhD; Scott A. Harding<sup>3</sup>, MD; Eugene B. Wu<sup>4</sup>, MD; Hsien-Li Kao<sup>5</sup>, MD; Emmanouil S. Brilakis<sup>6,7</sup>, MD, PhD; Kambis Mashayekhi<sup>8</sup>, MD; Gerald S. Werner<sup>9</sup>, MD

1. Department of Cardiovascular Medicine, The Cardiovascular Institute, Tokyo, Japan; 2. Toyohashi Heart Center, Toyohashi, Aichi, Japan; 3. Department of Cardiology, Wellington Hospital, Wellington, New Zealand; 4. Prince of Wales Hospital, Hong Kong, China; 5. Department of Internal Medicine, National Taiwan University Hospital, Taipei, Taiwan; 6. Minneapolis Heart Institute at Abbott Northwestern Hospital, Minneapolis, MN, USA; 7. VA North Texas Healthcare System and UT Southwestern Medical Center, Dallas, TX, USA; 8. Division of Cardiology and Angiology II, University Heart Center Freiburg - Bad Krozingen, Germany; 9. Medizinische Klinik 1, Klinikum Darmstadt GmbH, Darmstadt, Germany

This paper also includes supplementary data published online at: http://www.pcronline.com/eurointervention/134th\_issue/14

### **KEYWORDS**

- chronic coronary
- total occlusion
- other technique stable angina

#### Abstract

During recent years, equipment and techniques for percutaneous coronary intervention (PCI) of chronic total occlusions (CTO) have improved significantly. The retrograde approach remains critical to the improved success of CTO PCI. Currently, the reverse controlled antegrade and retrograde tracking (CART) technique has become the dominant retrograde wire crossing technique. In this article, we propose a standardised terminology and classification for this technique divided into three subtypes: a) conventional reverse CART, usually involving the use of large balloons on the antegrade wire to achieve re-entry within the CTO segment; b) "directed" reverse CART, which is characterised by small antegrade balloon size and more active, intentional vessel tracking and penetration with a controllable retrograde wire, still within the CTO segment; and c) "extended" reverse CART, in which the intimal/subintimal dissection is extended proximal or distal to the CTO segment, achieving re-entry outside the CTO segment. The proposed standardised terminology will facilitate the communication, teaching and adoption of the reverse CART techniques.

\*Corresponding author: Department of Cardiovascular Medicine, The Cardiovascular Institute, 3-2-19, Nishiazabu, Minato-ku, Tokyo, 106-0031, Japan. E-mail: matsuno@cvi.or.jp

# Abbreviations

CART	controlled antegrade and retrograde tracking	

- **CTO** chronic total occlusions
- **IVUS** intravascular ultrasound
- PCI percutaneous coronary intervention

# Introduction

Chronic total occlusions (CTO) are one of the most challenging lesion subsets in percutaneous coronary intervention (PCI)<sup>1</sup>. During the past two decades, there has been significant progress in equipment and techniques<sup>2-7</sup>, resulting in significant improvements in success rates of CTO PCI<sup>8-15</sup>. One of the most important advances was the introduction and subsequent evolution of retrograde techniques.

The retrograde approach was first applied for the treatment of CTO by the expert Japanese CTO PCI operator Dr Osamu Katoh in the early 1990s. Early retrograde approaches focused on direct retrograde wire crossing and the kissing wire technique. However, the modern era of retrograde CTO PCI began in the mid 2000s when Katoh's group reported the development of the controlled antegrade and retrograde tracking (CART) technique<sup>5</sup> and the septal dilatation technique<sup>16</sup>.

In the CART technique, a balloon is advanced over the retrograde guidewire and inflated to create a localised subintimal dissection within the CTO segment. The antegrade guidewire is then advanced from the proximal true lumen into this subintimal space and subsequently into the distal true lumen. Although the CART technique is often successful, the technique has a number of limitations. First, it is sometimes impossible to cross or dilate small and tortuous septal channels. Then, septal dilatation carries the risk of septal injury, and retrograde passage of balloons through epicardial collateral channels carries considerable risks of channel rupture or balloon trapping and should generally be avoided. Finally, in the CART technique, retrograde balloon inflation is performed within the CTO segment to make a subintimal dissection without information about vessel size or the position of the retrograde guidewire. In the CART technique, formation of the retrograde subintimal dissection cannot be confirmed by intravascular ultrasound (IVUS), resulting in technical uncertainty and potentially increased risk.

The introduction of the Corsair microcatheter (Asahi Intecc, Aichi, Japan)<sup>17</sup> resulted in a major improvement of the retrograde approach along with development of the reverse CART technique. Use of the Corsair or other microcatheters for retrograde channel crossing largely eliminates the need for balloon dilatation of collateral channels, reducing the risk of septal injury and allowing greater use of epicardial channels. In addition, these microcatheters facilitate exchange of the retrograde guidewire, improve retrograde guidewire support and improve guidewire handling. In the reverse CART technique, a balloon is advanced into the CTO segment over the antegrade guidewire and inflated to create a localised subintimal dissection inside the CTO segment. The retrograde guidewire supported by the retrograde microcatheter is then advanced from the distal true lumen into this subintimal space and then into the proximal true lumen. As the reverse CART technique is quicker, easier and safer than the CART technique, it has become the dominant guidewire crossing technique in current retrograde CTO PCI, as summarised in Table 1<sup>18-26</sup>.

Since the introduction of the reverse CART technique, several subtypes of the technique have been developed to improve procedure success and efficiency. Most recently, the introduction of the Gaia series of guidewires (Asahi Intecc), which have excellent torque control, has led to a novel modification of the reverse CART technique. However, the present terminology for these techniques does not necessarily reflect the concept behind each retrograde technique, which can result in confusion and inappropriate technique and equipment selection. During the 18th Seminar of Angioplasty of Chronic Total Occlusion (CTO Club) held on 3 June 2017 in Nagoya, Japan, new terminology for the current reverse CART techniques was discussed by experienced CTO PCI operators from Europe, Asia-Pacific and the USA. The aim of this article is to define the major subtypes of the reverse CART technique currently in use and to propose a standardised terminology that appropriately reflects the concept of each technique.

Editorial, see page 31

-					-	-			
Country/region		Europe			USA			Japan	
Year	2011	2015	2016	2012	2016	2017	2013	2013	2017
Study	Galassi	et al <sup>13,22</sup>	Maeremans et al <sup>24</sup>	Karmpalio	tis et al <sup>19,23</sup>	Sapontis et al <sup>25</sup>	Tsuchikane et al <sup>21</sup>	Yamane et al <sup>20</sup>	Suzuki et al <sup>26</sup>
Retrograde CTO PCI, n (%)	234 (12)	1,582 (16)	207 (17)	462 (34)	539 (41)	NA	801 (27)	378 (25)	1,206 (46)
Overall technical success in retrograde PCI, %	65	75	75	81	85	NA	85	84	84
Distribution of retrograde wire crossing strategies									
Reverse CART, %	-	16.0	67	46	62	70	55.2	42.1	62.4
CART, %	31.8	13.9	3	11.5	2.7	-	6.4	12.0	0.7
Retrograde wire crossing, %	37.2	31.2	28	NA	19	30	22.9	23.3	16.3
Kissing wire, %	22.3	22.0	NA	NA	3.3	-	15.5	22.6	17.7
CART: controlled antegrade and retrograde tracking technique; CTO: chronic total occlusion; NA: not assessed; PCI: percutaneous coronary intervention									

Table 1. Retrograde approach in recently published CTO PCI series from Europe, the USA and Japan.

We propose a standardised terminology and classification of the reverse CART technique divided into three major subtypes: a) conventional reverse CART, in which increasingly larger antegrade balloons are used to achieve re-entry within the CTO segment; b) "directed" reverse CART, which is characterised by the use of small antegrade balloons and more active, intentional vessel tracking and penetration with a controllable retrograde wire still within the CTO segment (this technique is currently referred to as "contemporary reverse CART"); and c) "extended" reverse CART, in which the intimal/subintimal dissection is extended proximal or distal to the CTO segment, achieving re-entry proximal or distal to the CTO segment (**Figure 1**).

#### a) CONVENTIONAL REVERSE CART TECHNIQUE

The first step of the conventional reverse CART technique (Figure 2, Supplementary Figure 1, Moving image 1) is to make a longitudinal overlap of the antegrade and retrograde guidewires. Where a vessel course within a CTO segment is unambiguous, conventional wiring in both an antegrade and a retrograde manner is feasible to make an overlap. However, where there is vessel course ambiguity, severe tortuosity or heavy calcification within the CTO segment, conventional wiring not only takes time but also carries the risk of vessel perforation. In these cases, knuckle wiring with low to intermediate penetration force polymer-jacketed guidewires can be more efficient and safer, as

recommended in the Asia Pacific Chronic Total Occlusion Club main algorithm<sup>27</sup>. After achieving overlap of the guidewires, an antegrade balloon sized based on angiography is delivered into the CTO segment to the point of guidewire overlap and inflated. Balloon inflation makes or enlarges intimal/subintimal dissection and creates a connection between the spaces within which both guidewires are lying. In the conventional reverse CART technique, a large size antegrade balloon is selected to maximise the chance of creating a connection between the antegrade and retrograde spaces. Usually, a low to intermediate penetration force wire is used as the retrograde wire to track the created connection. However, if the antegrade wire is in the subintimal space and the retrograde wire is in the intimal space, a high penetration force wire is needed to advance through the intimal plaque into the subintimal space.

If there is difficulty in achieving reverse CART, antegrade IVUS examination should be considered. IVUS provides information about the position of antegrade and retrograde guidewires (intimal or subintimal), vessel size within the CTO segment, plaque characteristics between both guidewires (soft, dense fibrous, calcific), and it can help to determine the optimal balloon size and the most favourable longitudinal point where an intimal/subintimal dissection and a subsequent connection can be created. Moreover, IVUS provides confirmation that the antegrade and retrograde spaces are connected after balloon inflation and allows real-time guidance of the retrograde guidewire passage through the intimal/subintimal connection (IVUS-guided reverse CART technique)<sup>6</sup>.

	Conventional	"Directed"	"Extended"
Extent of the intimal/ subintimal space	Within the CTO segment	Within the CTO segment	Beyond the CTO segment (proximal or distal)
Prior CTO wiring	Antegrade or retrograde	Antegrade	Antegrade or retrograde
Knuckle wire technique (antegrade or retrograde)	Suitable	Unsuitable	Suitable
Antegrade balloon size	Large	Small	Large
Retrograde guidewire	Usually low to intermediate penetration force wire. However, high penetration force wire is required if the antegrade wire is in the subintima and the retrograde wire is in the intima.	Gaia series of guidewires (Asahi Intecc)	Proximal extended reverse CART: low to intermediate penetration force wire; distal extended reverse CART: high penetration force wire
IVUS guidance	Not routinely used, but should be considered if there is difficulty in achieving reverse CART	Not usually needed	Not routinely used, but should be considered if there is difficulty in achieving reverse CART
Suitable cases	CTOs which require bidirectional wiring and which are not suitable for "directed" reverse CART	CTOs with clear proximal cap and occlusion course without heavy calcification, and severe tortuosity	CTOs in which antegrade or retrograde cap penetration is not possible due to ambiguity or calcification
Unsuitable cases	None	CTOs with proximal cap and/or CTO course ambiguity, heavy calcification, and severe tortuosity, short occlusion length (<15 mm), poor retrograde wire control, use of knuckle wire	CTOs with a significant side branch close to the site where extended reverse CART to be performed

**Figure 1.** Overview of the three subtypes of the reverse CART technique. The essential elements of each technique are described in terms of extent of the intimal/subintimal space, prior CTO wiring, use of knuckle wire technique, antegrade balloon size, necessity of IVUS guidance, suitable and unsuitable cases.

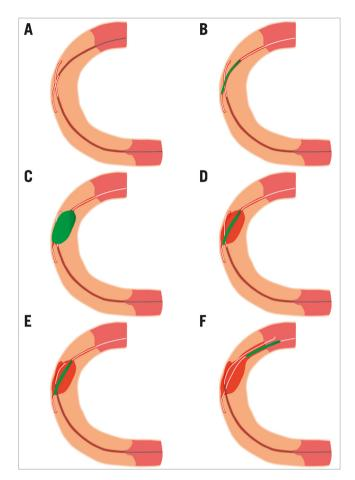

**Figure 2.** Illustration of procedural steps of the conventional reverse CART technique. A) A case of proximal RCA CTO. A longitudinal overlap of the antegrade and retrograde guidewires is made. B) A balloon is delivered over the antegrade guidewire to the point of guidewire overlap. C) The balloon is inflated. D) After balloon dilatation, a connection is created between the spaces containing both guidewires. E) A retrograde guidewire is advanced through the connection. F) The retrograde guidewire is subsequently advanced into the proximal true lumen.

#### b) "DIRECTED" REVERSE CART TECHNIQUE

In the conventional reverse CART technique, as the intimal/subintimal space is intentionally dilated usually with a large balloon, excessive intimal/subintimal dilatation carries the risks of distal extension of the subintimal haematoma and vessel perforation. Recent reports have suggested that the CART and conventional reverse CART techniques could be associated with subsequent coronary artery aneurysm formation and increased risk for target vessel revascularisation due to longer stent length<sup>28,29</sup>. Moreover, excessive manipulation of the retrograde guidewire or use of a knuckle wire technique to achieve guidewire overlap can create a large space around the retrograde guidewire. The solution to this challenge in the conventional reverse CART dogma is intimal/subintimal dilatation with a larger balloon and tracking with low to intermediate penetration force guidewires. However, this can often be difficult and time-consuming. The "directed" reverse CART technique (Figure 3, Supplementary Figure 2, Moving image 2) was introduced to minimise trauma to the vessel wall and to make the procedure more efficient through excellent directional control of the retrograde guidewire. The three key characteristics of this technique are the following: 1) antegrade preparation is performed first; 2) use of a small antegrade balloon as a target for the retrograde wire; and 3) retrograde intentional vessel tracking using a guidewire with high torque control.

The first step of the "directed" reverse CART technique is antegrade preparation. After simultaneous dual contrast injection from the antegrade and retrograde guiding catheters, an antegrade guidewire is advanced through the occlusion with the support of a microcatheter to within 5 to 10 mm of the distal cap. The antegrade

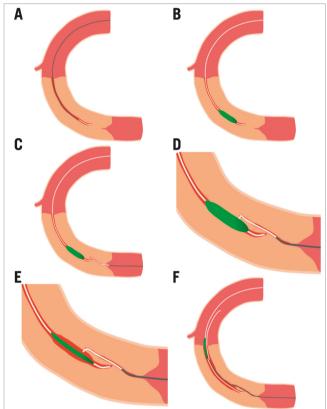

**Figure 3.** Illustration of procedural steps of the "directed" reverse CART technique. A) A case of mid RCA CTO. Antegrade preparation: an antegrade guidewire is advanced through the occlusion until 5-10 mm proximal to the distal cap with the support of a microcatheter: B) A small balloon is advanced to the tip of the antegrade guidewire. C) After the collateral channel crossing by a guidewire and a microcatheter, the retrograde guidewire is advanced towards the antegrade balloon. D) The retrograde guidewire is directed towards the antegrade balloon catheter (the lateral side of the balloon in this Figure) and gently pushed. E) After balloon deflation, the retrograde guidewire is advanced into the space created by the balloon. F) The retrograde guidewire is advanced into the proximal true lumen with sequential antegrade balloon inflation within the CTO segment proximal to the connecting point. guidewire should not be advanced beyond the CTO segment to minimise the risk of distal haematoma formation. Next, the microcatheter is exchanged for a small balloon (2.0 mm diameter in most cases) which is advanced towards the tip of the guidewire. Unless there is proximal cap ambiguity that cannot be overcome with IVUS or if availability of collateral channel crossing is deemed uncertain, antegrade preparation first is reasonable as it reduces donor artery risk and ischaemic time of the CTO territory, and encourages going directly to reverse CART after retrograde channel crossing.

The retrograde approach is then commenced. After collateral channel crossing by guidewire and microcatheter, retrograde CTO segment wiring is performed using a guidewire with good torque control and high penetration efficiency. The Gaia guidewires are the preferred guidewires as they encompass these characteristics. The retrograde guidewire should be advanced without excessive torqueing and directed towards the antegrade balloon catheter as follows: 1) the shaft of the antegrade balloon and the retrograde guidewire should be as coaxial as possible at the point of puncture; and 2) retrograde puncture should be attempted towards the end of the balloon first (the so-called end balloon wiring technique) and, if this fails, towards the lateral side of the antegrade balloon. Fluoroscopy in two orthogonal projections or rotational fluoroscopy is useful to confirm the positional relationship between the retrograde guidewire and the antegrade balloon. After gently pushing the retrograde guidewire, the antegrade balloon is deflated, allowing the retrograde guidewire to puncture into the space created by the antegrade balloon.

In this technique, IVUS guidance is not usually required as the retrograde wire is intentionally directed towards and then into the space created by the antegrade balloon under fluoroscopic guidance. However, if there is difficulty in achieving a connection, it is reasonable to move on to an IVUS-guided reverse CART technique.

We suggest that the "directed" reverse CART should be considered as the first-line subtype of current reverse CART techniques in cases with suitable anatomy due to increased efficiency and reduced trauma to the vessel wall. As this technique requires antegrade preparation before starting the retrograde CTO segment wiring, and the knuckle wire technique cannot be used to advance the antegrade or retrograde guidewire as it creates large spaces around the guidewires resulting in reduced retrograde wire control, the "directed" reverse CART technique is not recommended in CTO cases with proximal cap and/or CTO course ambiguity that cannot be resolved, severe tortuosity, and heavy calcification. Also, CTOs with short occlusion length (<15 mm) are not suitable for the "directed" reverse CART technique, because antegrade preparation is difficult without extending the haematoma beyond the distal cap. Short CTOs may be best approached with antegrade or retrograde wire escalation. Similarly, if torque control of the retrograde guidewire is poor due to tortuosity of collateral channels or strong cardiac motion, the "directed" reverse CART may not be feasible. A long occlusion length alone is not necessarily a contraindication to the "directed" reverse CART technique, because antegrade preparation can be performed safely

with conventional wiring if the vessel course within the CTO segment can be defined with landmarks such as calcification, previous stents, visible channels, or information from coronary computed tomography angiography.

#### c) "EXTENDED" REVERSE CART TECHNIQUE

In the "extended" reverse CART technique (Figure 4, Supplementary Figure 3, Moving image 3), the antegrade balloon is inflated proximal or distal to the CTO segment (outside the CTO segment) and the intimal/subintimal dissection is extended beyond the CTO segment. Thereafter, the retrograde guidewire is advanced through the connection created between the proximal true lumen and the

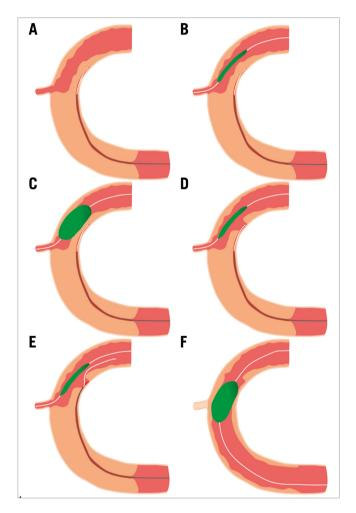

**Figure 4.** Illustration of procedural steps of the "extended" reverse CART technique. A) A case of mid RCA CTO with a small side branch around the proximal cap. A retrograde guidewire is advanced into the subintimal space. B) An antegrade balloon is delivered to the planned connecting point. C) The antegrade balloon is inflated in an attempt to create a medial dissection. D) After balloon deflation, a connection is created between the retrograde subintimal space and the proximal true lumen. E) The retrograde guidewire is advanced into the proximal true lumen through the created connection. F) After guidewire externalisation and balloon dilatation, the small branch is often compromised.

retrograde intimal/subintimal space beyond the CTO segment. To create an intimal/subintimal dissection efficiently with antegrade balloon inflation, it is important to identify the ideal point with diffuse plaque and to determine an appropriate balloon size based on angiography. As with the "directed" reverse CART technique, IVUS guidance is not routinely required in this technique. However, if there is difficulty in achieving reverse CART, IVUS guidance can be helpful to facilitate successful wire crossing.

Alternatively, this technique can also be applied if there is failure of retrograde penetration of a calcified distal cap or if the retrograde microcatheter cannot pass severe calcification. In such scenarios, the antegrade guidewire can be placed in the subintimal space beyond the distal cap. After antegrade balloon inflation, often supported by guide-extension catheters, a high penetration force guidewire is used retrogradely to puncture into the dilated subintimal space.

We suggest using the "extended" reverse CART technique in cases where antegrade preparation or retrograde cap penetration is not possible and where there are no significant side branches close to the site of the "extended" reverse CART technique. CTOs with significant side branches between the points where we intend to create the intimal/subintimal dissection with the antegrade balloon and the proximal cap may not be appropriate for the "extended" reverse CART technique, as the branches may be lost after the retrograde guidewire re-enters into the proximal true lumen through the connection.

#### USEFULNESS OF STANDARDISED TERMINOLOGY AND CLINICAL IMPACT OF PROPOSED SUBTYPES OF THE REVERSE CART TECHNIQUE

The definitions and standardised terminology which are proposed in this article more accurately reflect the procedural concepts and characteristics compared to existing terminologies. This standardised terminology for the current reverse CART techniques will facilitate communication between CTO operators, and teaching and adoption of appropriate wire crossing techniques, but prospective validation will be needed.

Though the efficiency of the "directed" reverse CART technique is anticipated to be superior to that of the conventional reverse CART technique, it has not been examined. The "directed" reverse CART technique may help to prevent some of the potential complications of the conventional reverse CART technique such as coronary artery aneurysm formation and increased risk for target lesion revascularisation due to extended stent length, but this remains to be proven. Future studies are required to validate this technique.

#### Conclusions

The reverse CART technique has evolved significantly over time with the introduction of new dedicated equipment and techniques. We propose a new classification of the current reverse CART techniques divided into three major subtypes and a standardised terminology to describe these: conventional reverse CART, "directed" reverse CART, and "extended" reverse CART. We believe that this new classification and terminology will reduce confusion and help operators to understand the underlying concepts and the procedural steps of each technique. This in turn will aid appropriate selection and application of these wire crossing techniques and also facilitate communication and teaching. Prospective validation of the usefulness of the classification and terminology and examination of the clinical impact of the proposed techniques are required.

# Impact on daily practice

The proposed definitions and standardised terminology for the current reverse CART techniques will help operators to select wire crossing techniques appropriately and also facilitate communication and teaching of the reverse CART techniques.

# **Conflict of interest statement**

E. Tsuchikane is a consultant for Boston Scientific, Asahi Intecc and Nipro. S. Harding has received speaker and consultancy fees from Boston Scientific, Medtronic, Bio-Excel and Asahi Intecc. E. Wu has received proctoring fees from SJM and has stock ownership in Abbott and Medtronic. E. Brilakis has received consulting/speaker honoraria from Abbott Vascular, ACIST, Amgen, Asahi, Elsevier, CSI, GE Healthcare, Medicure and Nitiloop and research support from Boston Scientific and Osprey. K. Mashayekhi has received consulting/speaker honoraria from Asahi Intecc and Vascular Solutions. G. Werner has received speaker's honoraria from Abbott Vascular, Asahi Intecc, Boston Scientific, IMDS, and Terumo. The other authors have no conflicts of interest to declare.

#### References

1. Safley DM, House JA, Rutherford BD, Marso SP. Success rates of percutaneous coronary intervention of chronic total occlusions and long-term survival in patients with diabetes mellitus. *Diab Vasc Dis Res.* 2006;3:45-51.

2. Ito S, Suzuki T, Ito T, Katoh O, Ojio S, Sato H, Ehara M, Suzuki T, Kawase Y, Myoishi M, Kurokawa R, Ishihara Y, Suzuki Y, Sato K, Toyama J, Fukutomi T, Itoh M. Novel technique using intravascular ultrasound-guided guidewire cross in coronary intervention for uncrossable chronic total occlusions. *Circ J.* 2004;68: 1088-92.

3. Matsubara T, Murata A, Kanyama H, Ogino A. IVUS-guided wiring technique: promising approach for the chronic total occlusion. *Catheter Cardiovasc Interv.* 2004;61:381-6.

4. Colombo A, Mikhail GW, Michev I, Iakovou I, Airoldi F, Chieffo A, Rogacka R, Carlino M, Montorfano M, Sangiorgi GM, Corvaja N, Stankovic G. Treating chronic total occlusions using subintimal tracking and reentry: the STAR technique. *Catheter Cardiovasc Interv.* 2005;64:407-11; discussion 412.

5. Surmely JF, Tsuchikane E, Katoh O, Nishida Y, Nakayama M, Nakamura S, Oida A, Hattori E, Suzuki T. New concept for CTO recanalization using controlled antegrade and retrograde subintimal tracking: the CART technique. *J Invasive Cardiol.* 2006;18:334-8.

6. Rathore S, Katoh O, Tuschikane E, Oida A, Suzuki T, Takase S. A novel modification of the retrograde approach for the recanalization of chronic total occlusion of the coronary arteries intravascular ultrasound-guided reverse controlled antegrade and retrograde tracking. *JACC Cardiovasc Interv.* 2010;3:155-64.

7. Mashayekhi K, Behnes M, Akin I, Kaiser T, Neuser H. Novel retrograde approach for percutaneous treatment of chronic total occlusions of the right coronary artery using ipsilateral collateral connections: a European centre experience. *EuroIntervention*. 2016;11:e1231-6.

8. Di Mario C, Barlis P, Tanigawa J, Locca D, Bucciarelli-Ducci C, Kaplan S, Katoh O. Retrograde approach to coronary chronic total occlusions: preliminary single European centre experience. *EuroIntervention*. 2007;3:181-7.

9. Sianos G, Barlis P, Di Mario C, Papafaklis MI, Buttner J, Galassi AR, Schofer J, Werner G, Lefevre T, Louvard Y, Serruys PW, Reifart N; EuroCTO Club. European experience with the retrograde approach for the recanalisation of coronary artery chronic total occlusions. A report on behalf of the euroCTO club. *EuroIntervention*. 2008;4:84-92.

10. Rathore S, Katoh O, Matsuo H, Terashima M, Tanaka N, Kinoshita Y, Kimura M, Tsuchikane E, Nasu K, Ehara M, Asakura K, Asakura Y, Suzuki T. Retrograde percutaneous recanalization of chronic total occlusion of the coronary arteries: procedural outcomes and predictors of success in contemporary practice. *Circ Cardiovasc Interv.* 2009;2:124-32.

11. Kimura M, Katoh O, Tsuchikane E, Nasu K, Kinoshita Y, Ehara M, Terashima M, Matsuo H, Matsubara T, Asakura K, Asakura Y, Nakamura S, Oida A, Takase S, Reifart N, Di Mario C, Suzuki T. The efficacy of a bilateral approach for treating lesions with chronic total occlusions the CART (controlled antegrade and retrograde subintimal tracking) registry. *JACC Cardiovasc Interv.* 2009;2:1135-41.

12. Morino Y, Kimura T, Hayashi Y, Muramatsu T, Ochiai M, Noguchi Y, Kato K, Shibata Y, Hiasa Y, Doi O, Yamashita T, Morimoto T, Abe M, Hinohara T, Mitsudo K; J-CTO Registry Investigators. In-hospital outcomes of contemporary percutaneous coronary intervention in patients with chronic total occlusion insights from the J-CTO Registry (Multicenter CTO Registry in Japan). *JACC Cardiovasc Interv.* 2010;3:143-51.

13. Galassi AR, Tomasello SD, Reifart N, Werner GS, Sianos G, Bonnier H, Sievert H, Ehladad S, Bufe A, Shofer J, Gershlick A, Hildick-Smith D, Escaned J, Erglis A, Sheiban I, Thuesen L, Serra A, Christiansen E, Buettner A, Costanzo L, Barrano G, Di Mario C. In-hospital outcomes of percutaneous coronary intervention in patients with chronic total occlusion: insights from the ERCTO (European Registry of Chronic Total Occlusion) registry. *EuroIntervention*. 2011;7:472-9.

14. Patel VG, Brayton KM, Tamayo A, Mogabgab O, Michael TT, Lo N, Alomar M, Shorrock D, Cipher D, Abdullah S, Banerjee S, Brilakis ES. Angiographic success and procedural complications in patients undergoing percutaneous coronary chronic total occlusion interventions: a weighted meta-analysis of

18,061 patients from 65 studies. *JACC Cardiovasc Interv.* 2013;6: 128-36.

15. Christopoulos G, Kandzari DE, Yeh RW, Jaffer FA, Karmpaliotis D, Wyman MR, Alaswad K, Lombardi W, Grantham JA, Moses J, Christakopoulos G, Tarar MN, Rangan BV, Lembo N, Garcia S, Cipher D, Thompson CA, Banerjee S, Brilakis ES. Development and Validation of a Novel Scoring System for Predicting Technical Success of Chronic Total Occlusion Percutaneous Coronary Interventions: The PROGRESS CTO (Prospective Global Registry for the Study of Chronic Total Occlusion Intervention) Score. *JACC Cardiovasc Interv.* 2016;9:1-9.

16. Surmely JF, Katoh O, Tsuchikane E, Nasu K, Suzuki T. Coronary septal collaterals as an access for the retrograde approach in the percutaneous treatment of coronary chronic total occlusions. *Catheter Cardiovasc Interv.* 2007;69:826-32.

17. Tsuchikane E, Katoh O, Kimura M, Nasu K, Kinoshita Y, Suzuki T. The first clinical experience with a novel catheter for collateral channel tracking in retrograde approach for chronic coronary total occlusions. *JACC Cardiovasc Interv.* 2010;3:165-71.

18. Brilakis ES, Grantham JA, Thompson CA, DeMartini TJ, Prasad A, Sandhu GS, Banerjee S, Lombardi WL. The retrograde approach to coronary artery chronic total occlusions: a practical approach. *Catheter Cardiovasc Interv.* 2012;79:3-19.

19. Karmpaliotis D, Michael TT, Brilakis ES, Papayannis AC, Tran DL, Kirkland BL, Lembo N, Kalynych A, Carlson H, Banerjee S, Lombardi W, Kandzari DE. Retrograde coronary chronic total occlusion revascularization: procedural and in-hospital outcomes from a multicenter registry in the United States. *JACC Cardiovasc Interv.* 2012;5:1273-9.

20. Yamane M, Muto M, Matsubara T, Nakamura S, Muramatsu T, Oida A, Igarashi Y, Nozaki Y, Kijima M, Tuschikane E. Contemporary retrograde approach for the recanalisation of coronary chronic total occlusion: on behalf of the Japanese Retrograde Summit Group. *EuroIntervention.* 2013;9:102-9.

21. Tsuchikane E, Yamane M, Mutoh M, Matsubara T, Fujita T, Nakamura S, Muramatsu T, Okamura A, Igarashi Y, Oida A; Retrograde Summit Investigators. Japanese multicenter registry evaluating the retrograde approach for chronic coronary total occlusion. *Catheter Cardiovasc Interv.* 2013;82:E654-61.

22. Galassi AR, Sianos G, Werner GS, Escaned J, Tomasello SD, Boukhris M, Castaing M, Büttner JH, Bufe A, Kalnins A, Spratt JC, Garbo R, Hildick-Smith D, Elhadad S, Gagnor A, Lauer B, Bryniarski L, Christiansen EH, Thuesen L, Meyer-Gessner M, Goktekin O, Carlino M, Louvard Y, Lefèvre T, Lismanis A, Gelev VL, Serra A, Marza F, Di Mario C, Reifart N; Euro CTO Club. Retrograde Recanalization of Chronic Total Occlusions in Europe: Procedural, In-Hospital, and Long-Term Outcomes From the Multicenter ERCTO Registry. *J Am Coll Cardiol.* 2015;65:2388-400.

23. Karmpaliotis D, Karatasakis A, Alaswad K, Jaffer FA, Yeh RW, Wyman RM, Lombardi WL, Grantham JA, Kandzari DE, Lembo NJ, Doing A, Patel M, Bahadorani JN, Moses JW, Kirtane AJ, Parikh M, Ali ZA, Kalra S, Nguyen-Trong PK, Danek BA, Karacsonyi J, Rangan BV, Roesle MK, Thompson CA, Banerjee S, Brilakis ES. Outcomes With the Use of the Retrograde Approach for Coronary Chronic Total Occlusion Interventions in a Contemporary Multicenter US Registry. *Circ Cardiovasc Interv.* 2016 Jun;9(6).

24. Maeremans J, Walsh S, Knaapen P, Spratt JC, Avran A, Hanratty CG, Faurie B, Agostoni P, Bressollette E, Kayaert P, Bagnall AJ, Egred M, Smith D, Chase A, McEntegart MB, Smith WH, Harcombe A, Kelly P, Irving J, Smith EJ, Strange JW, Dens J. The Hybrid Algorithm for Treating Chronic Total Occlusions in Europe: The RECHARGE Registry. *J Am Coll Cardiol.* 2016;68:1958-70.

25. Sapontis J, Salisbury AC, Yeh RW, Cohen DJ, Hirai T, Lombardi W, McCabe JM, Karmpaliotis D, Moses J, Nicholson WJ, Pershad A, Wyman RM, Spaedy A, Cook S, Doshi P, Federici R, Thompson CR, Marso SP, Nugent K, Gosch K, Spertus JA, Grantham JA. Early Procedural and Health Status Outcomes After Chronic Total Occlusion Angioplasty: A Report From the OPEN-CTO Registry (Outcomes, Patient Health Status, and Efficiency in Chronic Total Occlusion Hybrid Procedures). *JACC Cardiovasc Interv.* 2017;10:1523-34.

26. Suzuki Y, Tsuchikane E, Katoh O, Muramatsu T, Muto M, Kishi K, Hamazaki Y, Oikawa Y, Kawasaki T, Okamura A. Outcomes of Percutaneous Coronary Interventions for Chronic Total Occlusion Performed by Highly Experienced Japanese Specialists: The First Report From the Japanese CTO-PCI Expert Registry. *JACC Cardiovasc Interv.* 2017;10:2144-54.

27. Harding SA, Wu EB, Lo S, Lim ST, Ge L, Chen JY, Quan J, Lee SW, Kao HL, Tsuchikane E. A New Algorithm for Crossing Chronic Total Occlusions From the Asia Pacific Chronic Total Occlusion Club. *JACC Cardiovasc Interv.* 2017;10:2135-43.

28. Kim U, Seol SH, Kim DI, Kim DK, Jang JS, Yang TH, Kim DK, Kim DS, Min HK, Choi KJ. Clinical outcomes and the risk factors of coronary artery aneurysms that developed after drugeluting stent implantation. *Circ J.* 2011;75:861-7.

29. Hasegawa K, Tsuchikane E, Okamura A, Fujita T, Yamane M, Oikawa Y, Suzuki Y, Igarashi Y, Kyo E, Muramatsu T. Incidence and impact on midterm outcome of intimal versus subintimal tracking with both antegrade and retrograde approaches in patients with successful recanalisation of chronic total occlusions: J-PROCTOR 2 study. *EuroIntervention*. 2017;12:e1868-73.

# Supplementary data

**Supplementary Figure 1.** A case example of the application of the conventional reverse CART technique.

**Supplementary Figure 2.** A case example of the application of the "directed" reverse CART technique.

**Supplementary Figure 3.** A case example of the application of the "extended" reverse CART technique.

**Moving image 1.** Application of the conventional reverse CART technique for the proximal RCA CTO.

**Moving image 2.** Application of the "directed" reverse CART technique for the proximal LAD CTO.

**Moving image 3.** Application of the "extended" reverse CART technique for the proximal RCA CTO.

The supplementary data are published online at: http://www.pcronline.com/ eurointervention/134th\_issue/14



# Supplementary data

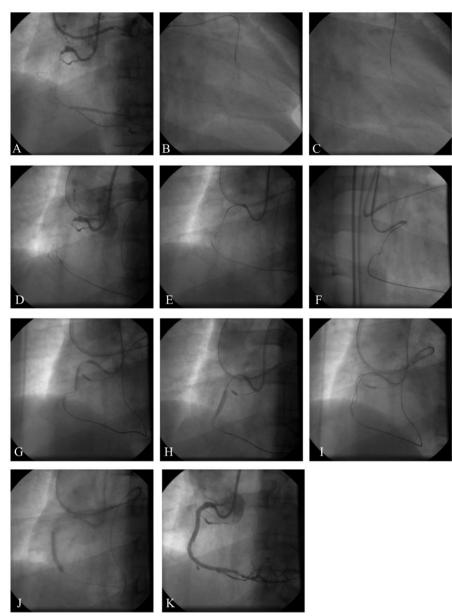

Supplementary figure 1. A case example of the application of the conventional reverse CART technique

**Supplementary Figure 1.** A case example of the application of the conventional reverse CART technique. A) Dual contrast injection showed a proximal RCA CTO with a CTO course ambiguity. B) Tip injection from a retrograde microcatheter. C) Septal channel crossing. D) Dual contrast injection from the antegrade guiding catheter and the retrograde microcatheter. E) Antegrade wiring. F) Retrograde wiring to make a guidewire overlap. G) A 3.5 mm balloon was inflated at the site of guidewire overlap, but the retrograde wire could not cross. H) Antegrade 4.0 mm balloon inflation. I) Retrograde low penetration force wire was successfully advanced into the proximal true lumen. J) Drug-eluting stent implantation. K) Final angiography.

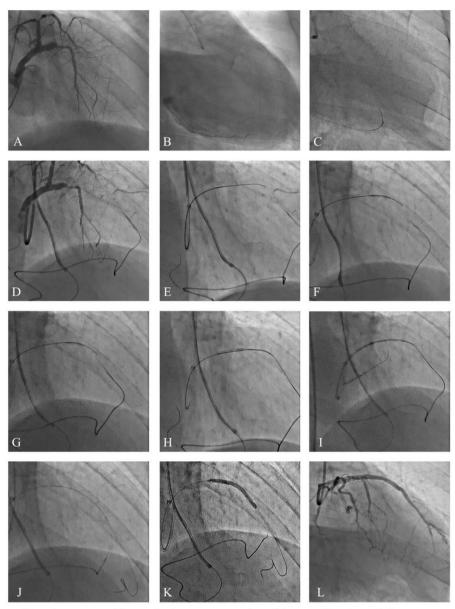

Supplementary figure 2. A case example of the application of the "directed" reverse CART technique

**Supplementary Figure 2.** A case example of the application of the "directed" reverse CART technique. A) & B) Diagnostic angiography showed proximal LAD CTO with a severely diseased distal vessel. C) Septal channel tracking. D) Dual contrast injection from the antegrade guiding catheter and the retrograde microcatheter. E) Antegrade vessel tracking. F) A 2.0 mm balloon catheter was advanced into the CTO segment and inflated. G) Retrograde vessel tracking with Gaia First (Asahi Intecc). H) Retrograde wire was intentionally directed to the antegrade balloon. I) Retrograde wire was advanced into the space created by the antegrade balloon and subsequently into the proximal true lumen. J) A workhorse wire crossing to the distal LAD with a dual lumen catheter. K) Drug-eluting stent implantation. L) Final angiography.

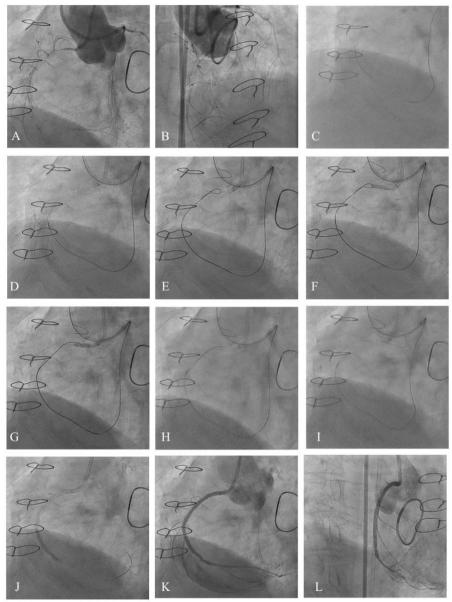

Supplementary figure 3. A case example of the application of the "extended" reverse CART technique

**Supplementary Figure 3.** A case example of the application of the "extended" reverse CART technique. A) & B) Dual contrast injection showed a proximal RCA CTO with a proximal cap ambiguity and heavy calcification inside the CTO segment. C) Septal channel tracking. D) Tip injection from the retrograde microcatheter. E) Knuckled retrograde wire was advanced proximally beyond the proximal cap. F) A 3.5 mm balloon was inflated at the moderately diseased proximal true lumen (outside the CTO segment). G), H) & I) Retrograde low penetration force wire was successfully advanced into the proximal true lumen through a connection created by the antegrade balloon inflation. J) Drug-eluting stent implantation. K) & L) Final angiography.

# Moving image legends

**Moving image 1.** Application of the conventional reverse CART technique for the proximal RCA CTO. Target lesion was a proximal RCA CTO with a CTO course ambiguity. After successful septal channel crossing and retrograde microcatheter advancement toward the mid RCA, the antegrade wire was first advanced into the CTO segment. Then, the retrograde wire was advanced to make a guidewire overlap. After achieving guidewire overlap, a 3.5 mm balloon was advanced and inflated at the site of guidewire overlap, but the retrograde wire could not cross. An antegrade balloon was sized up to 4.0 mm and inflated, then a retrograde intermediate penetration force wire was successfully advanced into the proximal true lumen through a connection created by antegrade 4.0 mm balloon inflation. Guidewire externalisation was established, and three drug-eluting stents were implanted. Final angiography showed a satisfactory result.

**Moving image 2.** Application of the "directed" reverse CART technique for the proximal LAD CTO. The target lesion was a proximal LAD CTO. In this case, as visualisation of the distal vessel via the contralateral and ipsilateral collaterals was quite poor, tip injection from a retrograde microcatheter was required to reveal the CTO anatomy. The septal collateral channel was successfully crossed and dual contrast injection from the antegrade guiding catheter and the retrograde microcatheter clearly showed the poor quality of the distal vessel. Then, antegrade preparation was commenced. An ULTIMATEbros3 (Asahi Intecc) was advanced near the distal cap. A 2.0 mm balloon catheter was advanced over the antegrade wire and inflated inside the CTO segment. Thereafter, retrograde CTO segment wiring was commenced. A Gaia First (Asahi Intecc) was intentionally advanced to direct the antegrade balloon and it subsequently entered the space created by the antegrade balloon. The retrograde guidewire was advanced into the antegrade guiding catheter with the support of a guide extension catheter and externalisation was established. After a workhorse guidewire crossing to the distal LAD and drug-eluting stent implantation, the final angiography showed a satisfactory result.

**Moving image 3.** Application of the "extended" reverse CART technique for the proximal RCA CTO. The target lesion was a proximal RCA CTO with a proximal cap ambiguity and heavy calcification inside the CTO segment. The retrograde approach was attempted first. After successful septal channel crossing and retrograde microcatheter advancement, a knuckled retrograde wire was advanced proximally beyond the proximal cap. Then, a 3.5 mm balloon was advanced over the antegrade wire and inflated at the moderately diseased proximal true lumen (outside the CTO segment). Thereafter, a retrograde low penetration force wire was successfully advanced into the proximal true lumen through a connection created by antegrade balloon inflation. After guidewire externalisation, three drug-eluting stents were implanted. Final angiography showed an excellent result.