## Balloon pulmonary angioplasty for the treatment of chronic thromboembolic pulmonary hypertension



Lorenz Räber<sup>1</sup>, MD; Yasushi Ueki<sup>1</sup>, MD; Irene M. Lang<sup>2\*</sup>, MD

1. Department of Cardiology, Bern University Hospital, University of Bern, Bern, Switzerland; 2. Department of Internal Medicine II, Division of Cardiology, Vienna General Hospital, Medical University of Vienna, Vienna, Austria

This paper also includes supplementary data published online at: https://eurointervention.pcronline.com/doi/10.4244/EIJ-D-18-01212

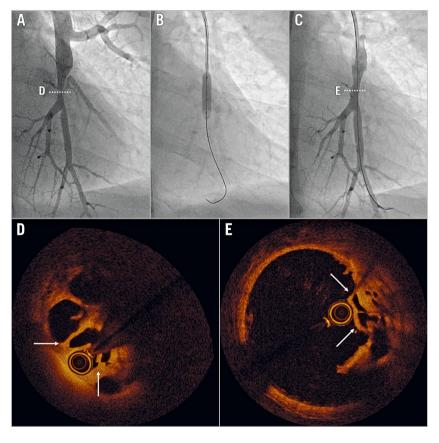

**Figure 1.** *Imaging of left A10 before and after balloon angioplasty. Panels A-C illustrate angiograms. Panels D and E show OCT images in the planes highlighted in panels A and C.* 

<sup>\*</sup>Corresponding author: Department of Internal Medicine II, Division of Cardiology, Medical University of Vienna, Währinger Gürtel 18-20, 1090 Vienna, Austria. E-mail: irene.lang@meduniwien.ac.at

A 65-year-old dyspnoeic male was diagnosed with chronic thromboembolic pulmonary hypertension (CTEPH) and a mean pulmonary arterial pressure of 45 mmHg, cardiac index of 2.4 L/min/m<sup>2</sup>, and pulmonary vascular resistance of 560 dvn·s·cm<sup>-5</sup>. The interdisciplinary PH board classified the patient's CTEPH as technically operable with a poor risk-benefit ratio. An alternative mechanical treatment is balloon pulmonary angioplasty (BPA), a recently refined percutaneous technique that is emerging in Europe<sup>1</sup>. Figure 1A shows direct injection of left A10 during the patient's first BPA session, depicting a focal bifurcational lesion. Optical coherence tomography showed a typical chanelled organised thrombus (Figure 1D, Moving image 1). After a single 8 atm inflation of a 4/20 mm MAVERICK<sup>TM</sup> balloon (Boston Scientific, Marlborough, MA, USA) (Figure 1B), angiography demonstrated adequate expansion of the lesion (Figure 1C). OCT immediately after balloon angioplasty (Figure 1E, Moving image 2) documented eccentric compression of obstructive material, without medial dissection (Figure 1D, arrows flanking the OCT catheter point to the structures displaced between Figure 1D and Figure 1E). "Breaking webs without dissection of the media" is the principle of BPA, and distinguishes this technique from coronary balloon angioplasty. Sparing the media is an interventional goal that is not always met, but may be achieved by using undersized balloons<sup>2</sup>. The fact that CTEPH is a disease of the lumen rather than a disease of the vessel wall itself may be a further reason for the lack of restenosis after BPA. This case illustrates the mechanical concept of BPA breaking and displacing intravascular webs, thus restoring normal flow and vessel function.

## Conflict of interest statement

The authors have no conflicts of interest to declare.

## References

- 1. Lang I, Meyer BC, Ogo T, Matsubara H, Kurzyna M, Ghofrani HA, Mayer E, Brenot P. Balloon pulmonary angioplasty in chronic thromboembolic pulmonary hypertension. *Eur Respir Rev.* 2017 Mar 29;26(143).
- Kitani M, Ogawa A, Sarashina T, Yamadori I, Matsubara H. Histological changes of pulmonary arteries treated by balloon pulmonary angioplasty in a patient with chronic thromboembolic pulmonary hypertension. *Circ Cardiovasc Interv.* 2014;7:857-9.

## Supplementary data

**Moving image 1.** OCT before balloon angioplasty showing organised thrombus and lesional negative vascular remodelling.

**Moving image 2.** OCT immediately after balloon angioplasty illustrates compression of obstructive material without medial dissection.

The supplementary data are published online at: https://eurointervention.pcronline.com/doi/10.4244/EIJ-D-18-01212

