EuroIntervention

Clinical and angiographic follow-up after overlapping implantation of polytetrafluoroethylene covered stents with drug eluting stents

Michail I. Papafaklis¹, MD; Georgios Sianos^{1*}, MD, PhD; Ben Cost¹, MD; Sophia Vaina¹, MD; Athanassios Manginas², MD; Petros S. Dardas³, MD; Dimitrios Tsikaderis³, MD; Carlos A. van Mieghem¹, MD; Lampros K. Michalis¹, MD, MRCP; Patrick W. Serruys¹, MD, PhD

1. Thoraxcenter, Erasmus MC, Rotterdam, The Netherlands; 2. 1st Cardiology Department, Onassis Cardiac Surgery Center, Athens, Greece; 3. Thessaloniki Heart Institute, Agios Loukas Hospital, Thessaloniki, Greece.

The authors have no conflict of interest to declare.

KEYWORDS

Polytetrafluoroethylenecovered stent, drug-eluting stent, aneurysm, perforation.

Abstract

Polytetrafluoroethylene-covered stents (PCS) were recently proposed as a new modality mainly for the treatment of saphenous vein graft lesions, but restenosis occurring principally at the edges restricted their clinical use in the management of coronary aneurysms and perforations.

Aims: To investigate the safety and effectiveness of the overlapping implantation of drug-eluting stents (DES) with PCS in clinical scenarios where the latter are indicated.

Methods: Since April 2002, when DES were introduced in clinical practice, 14 consecutive patients were treated with overlapping implantation of PCS with DES in 3 centres. Seven patients were treated for coronary aneurysms, 5 for coronary perforations and 2 for branch occlusion. The incidence of any major adverse cardiac events defined as death, myocardial infarction (MI), and target vessel revascularisation (TVR) was retrospectively evaluated. A control angiography was available in 13 patients, and quantitative coronary angiography was performed before and after the intervention and at follow-up to evaluate restenosis rate and late loss.

Results: At a mean clinical follow-up of 21.9 months there were no deaths or MI's, while one patient with occlusive restenosis underwent successful TVR (7.7%). At angiographic follow-up (mean: 9.7 months) there was one patient with restenosis (7.7%), who had a total occlusion. After excluding the patient with the occlusive restenosis mean diameter stenosis was $22.4 \pm 11.7\%$ and late loss was 0.18 ± 0.35 mm at follow-up. No early or late stent thrombosis occurred.

Conclusion: Overlapping implantation of PCS with DES seems to be a safe and effective therapeutic modality demonstrating a low incidence of clinical and angiographic restenosis.

* Corresponding author: Department of Interventional Cardiology, Thoraxcenter, Erasmus Medical Center, Dr Molewaterplein 40, 3015 GD,

Rotterdam, The Netherlands

E-mail: g.sianos@erasmusmc.nl

© Europa Edition 2006. All rights reserved.



Introduction

Stents covered by autologous venous grafts were first introduced for the treatment of thrombus containing lesions¹. Further to that the polytetrafluoroethylene-covered stents (PCS) were developed and proposed mainly for treating saphenous vein graft (SVG) lesions²⁻⁴. It was suggested that they would minimise vascular injury, and reduce the proliferative response and tissue prolapse thus contributing to reduced neointimal proliferation and restenosis⁵. However, restenosis principally at the stent edges prevented their widespread use^{6,7}. Their clinical application was restricted to the treatment of coronary aneurysms and perforations^{8,9}.

Drug-eluting stents (DES) are superior to bare-metal stents regarding angiographic and clinical indices of restenosis^{10,11}. The safety and effectiveness of the overlapping implantation of DES with PCS in clinical scenarios, where the latter are indicated, is unknown.

We report our experience of the overlapping implantation of PCS and DES in a small series of patients providing clinical and angiographic follow-up.

Methods

Patients and procedure

Since the introduction of DES in April, 2002, 14 patients were treated with overlapping implantation of PCS and DES in three centres. Seven patients were treated for coronary aneurysm isolation, 5 for coronary perforation and 2 for side branch occlusion (one with hypertrophic cardiomyopathy and concomitant coronary artery disease and one for isolation of a left internal mammary artery side branch).

The DES were implanted first in all patients but two and in all cases the DES were extending beyond the PCS edges. High-pressure balloon post-dilatation was performed in all cases. Dual antiplatelet therapy (aspirin 325 mg/day indefinitely and clopidogrel 75 mg/day for 3 months in the case of sirolimus-eluting stents and for 6 months in the case of paclitaxel-eluting stents) was prescribed.

Follow-up and definitions

Clinical follow-up information about major adverse cardiac events (MACEs), defined as death, Q- and non-Q-wave myocardial infarction (MI) and target vessel revascularisation (TVR), was retrospectively obtained in all patients by means of outpatient visits or telephone contacts. MI was defined as a rise in the creatine kinase level to more than twice the upper normal limit with an increased creatine kinase-MB. TVR was defined as a reintervention in the same epicardial vessel.

A control angiography was available in 13 patients and quantitative coronary angiography (QCA) was performed with a computerbased system (CAAS II, Pie Medical Imaging, The Netherlands) before and after the intervention and at follow-up. Restenosis was defined as in-stent diameter stenosis \geq 50% at follow-up. Late luminal loss was calculated as the difference between the postprocedural and follow-up minimal luminal diameter. Since in all cases the DES completely covered the PCS, the in-stent segment was defined as the segment covered by the DES. There was no reason for sub-segmental analysis involving only the PCS because it was apparent, by initial visual assessment, that there was no hyperplastic response within the stented segment.

Statistics

Summary statistics were calculated and included means, standard deviations and ranges for continuous variables, while proportions were presented for binary rates. All statistical analyses were performed using the SPSS statistical software package (version 12.0 for Windows, SPSS Inc. Chicago, Illinois, USA).

Results

The baseline demographic, angiographic and procedural characteristics of the patients are summarised in Tables 1 and 2. The mean age of the patients was 63 years and most of them were males. A total of 18 PCS were implanted in 14 patients; in two patients more than one PCS were implanted. In the first patient, 4 PCS were necessary to seal a ruptured right coronary artery. In the second patient, who presented with acute MI, two PCS were implanted to isolate a large aneurysm of the proximal left anterior descending coronary artery, while the DES was implanted extending to the left main stem, which was also diseased. All stents were successfully implanted.

Clinical and angiographic follow up

The mean clinical follow-up was 21.9 ± 10.1 months (range 3.5-34.4 months). There were no deaths or MIs. One patient (7.7%) with occlusive restenosis underwent successful TVR 28 months after the index procedure. There was also one patient suffering from recurrent angina related to progression of disease in a non-treated vessel, who underwent a non-TVR at 7 months post-procedure; the initially treated vessel was open without restenosis.

Repeat angiography was available in 13 patients (92.8%) as one asymptomatic patient refused follow-up diagnostic catheterisation.

Table 1. Baseline demographic and angiographic characteristics of 14 patients undergoing overlapping implantation of polytetrafluoroethylene-covered stents with drug-eluting stents.

Age, y (range)	63±6.7 (53-79)	
Diabetes mellitus	3 (21.4%)	
Hypercholesterolaemia	8 (57.1%)	
Hypertension	7 (50%)	
Family history of CAD	7 (50%)	
Current smoker	4 (28.6%)	
Prior CABG	2 (14.3%)	
Prior PCI	1 (7.1%)	
Clinical presentation		
Acute MI	3 (21.4%)	
Unstable angina	4 (28.6%)	
Stable angina	6 (42.9%)	
Other	1 (7.1%)	
Coronary artery disease		
Single vessel	4 (28.6%)	
Double vessel	6 (42.9%)	
Triple vessel	4 (28.6%)	



Pt. No.	Age, Gender	Indication	Treated Vessel	PCS D x L, mm	DES Type, D x L, mm	1st Implanted	Clinical FU months, outcome	Angiographic FU months, outcome
#1	60, Male	Perforation	RCA	2x(4x16), 2x(4x12)	PES 2x(3.5x32), 3.5x32	DES	31.7, no event	6.9, no restenosis
#2	53, Male	Perforation	LAD	3.5x16	PES 3x32, 3.5x16	DES	28.3, TVR	28.3, Restenosis (Total occlusion)
#3	63, Male	Perforation	LAD	3x12	PES 2.5x20, 2.5x16	DES	17.4, no event	_
#4	66, Male	Perforation	LAD	3x16	PES 3.5x20	DES	10.4, no event	6.1, no restenosis
#5	66, Male	Perforation	LAD	3x16	SES 3x18, 2.75x8	DES	33.8, no event	7.7, no restenosis
#6	53, Male	Aneurysm	LAD	3.5x12	PES 2.75x32	DES	17, no event	6.5, no restenosis
#7	68, Female	Aneurysm	LAD	3.5x12	PES 3.5x20	DES	10.9, no event	6, no restenosis
#8	67, Female	Aneurysm	LAD	3x16	PES 3x28	PCS	10, no event	6, no restenosis
#9	58, Male	Aneurysm	RCA	3.5x16	PES 3.5x32	DES	27.4, no event	5.7, no restenosis
#10	65, Male	Aneurysm	RCA	3.5x16	PES 3x32	DES	27.3, no event	6.4, no restenosis
#11	59, Male	Aneurysm	SVG	4x16	PES 3.5x24, 3.5x20	PCS	29.2, no event	29.2, no restenosis
#12	79, Male	Aneurysm	LAD	4x16	PES 4x16, 4x28	DES	3.5, no event	3.5, no restenosis
#13	66, Male	Branch occlusion	LIMA	3x12	PES 2.75x20	DES	24.9, no event	5.7, no restenosis
#14	63, Male o	Septal cclusion (HOCM	LAD	3.5x12	SES 3x33	DES	34.4, no event	7.9, no restenosis

Table 2. Baseline characteristics and follow-up data of 14 patients with overlapping implantation of polytetrafluoroethylene-covered stents	
(PCS) and drug-eluting stents (DES).	

D: diameter; FU: follow-up; HOCM: hypertrophic obstructive cardiomyopathy; L: length; LAD: left anterior descending artery; LIMA: left internal mammary graft; Pt No: patient number; PES: paclitaxel-eluting stent; RCA: right coronary artery; SES: sirolimus-eluting stent;

SVG: saphenous vein graft; TVR: target vessel revascularisation

Beyond the patient with the non-TVR, who was catheterised at 7 months, and the one with the TVR at 28 months post-procedure, 9 other patients were catheterised at 6 months as requested by the operator at the time of the initial intervention. The patient, in whom the left main stem was treated, underwent a control angiography at 3 months post-procedure according to standard protocol. Another patient was re-catheterised due to recurrent angina at 29 months post-procedure, but there were no angiographic findings of restenosis or a new stenosis.

The mean angiographic follow up was 9.7 ± 8.5 months (range 3.5-29.2 months). Restenosis occurred in one patient (7.7%), who was found to have a totally occluded vessel. In-stent QCA analysis in all 13 patients is presented in Table 3. Excluding the patient with the total occlusion there was a mean diameter stenosis of $22.4 \pm 11.7\%$ and a late luminal loss of 0.18 ± 0.35 mm at follow-up.

Discussion

The current study reports on the clinical and angiographic follow-up in a series of patients undergoing percutaneous coronary intervention with overlapping implantation of PCS with DES. The findings

Table 3. In-stent quantitative coronary angiography results (n=13).

Baseline				
Reference diameter, mm	2.66±0.57			
MLD, mm	1.19 ± 0.52			
Diameter stenosis, %	53.6±19.6			
Post-procedure				
Reference diameter, mm	2.94±0.67			
MLD, mm	2.55±0.57			
Diameter stenosis, %	13.2±5			
Acute gain, mm	1.35 ± 0.9			
Follow-up				
Reference diameter, mm	3.1±0.71			
MLD, mm	2.21±0.97			
*Diameter stenosis, %	28.8±25			
*Late luminal loss, mm	0.34±0.65			
Restenosis rate, %	7.7			

*After excluding the patient with the total occlusion at follow-up the mean diameter stenosis was $22.4 \pm 11.7\%$ and the late loss was 0.18 ± 0.35 mm.



demonstrate that this interventional strategy has an optimal procedural success rate and very satisfactory short-term clinical and angiographic results.

Polytetrafluoethylene-covered stents emerged as an effective alternative to the more tedious implantation of stents covered with autologous venous grafts for treating thrombus laden lesions with high restenotic risk, such as SVGs, and managing coronary arterial wall deformations acutely in cases of perforations or electively in cases of aneurysms. However, PCS did not succeed in entrapping friabledegenerated atherothrombotic material against the wall and reducing restenosis in diseased SVGs (pooled results of 6-month binary restenosis rate: 32.3% for PCS vs. 25.9% for bare stents)¹². Moreover, in some studies they were associated with a higher incidence of major adverse cardiac events (23.1% vs. 15.9%)¹³ and late occlusion rate (16% vs. 7%)¹⁴ compared to bare stents.

The overlapping implantation of PCS with DES was proven to be safe and effective in the current investigation, since the MACE and angiographic restenosis rate was low (7.7%). This rate is lower than the previously reported 6-month restenosis rates (31.6% for various lesions⁶, 7% to 31% for SVG lesions¹³⁻¹⁵) regarding stand alone PCS implantation, which were mainly attributed to edge restenosis (29.8% stent edge vs. 8.8% stent centre)⁶. Furthermore, the late luminal loss of 0.18 mm in our study is comparable to that observed with DES implantation (0.12 mm for sirolimus-eluting stents and 0.25 for paclitaxel-eluting stents at 6 months)¹⁶, while a higher late luminal loss has been reported after PCS implantation (approximately 1 mm)^{13,14}. The complete coverage of the PCS by the DES is essential to overcome the major disadvantage of PCS (i.e. edge restenosis) and obtain propitious results (Figure 1). In a case of coronary perforation, where a PCS was implanted in the middle of two DES without overlap, restenosis occurred at the site of the PCS 6 months post-procedure, while the result at the DES site was well preserved (Figure 2).

In all patients but two the DES was implanted first and thus, it was directly apposed to the lumen wall, which is rationale considering that drug elution should be directed to the vessel wall. There are no data available regarding sirolimus or paclitaxel passing through polytetrafluoroethylene membranes. Nevertheless, both patients in whom the PCS was implanted first also had a favourable clinical and angiographic outcome at follow-up. This is an encouraging observation since in clinical scenarios such as coronary perforations PCS may have to be implanted first to treat this life threatening complication.

The variety of indications for overlapping PCS with DES implantation in our patients reveals both its unintentional or bail-out (e.g. perforations) and intentional or elective (e.g. aneurysms) use. On the latter basis, it was also applied to a patient with hypertrophic obstructive cardiomyopathy and concomitant proximal left anterior coronary artery disease following recurrence of the gradient and the symptoms six months after successful alcoholisation. The DES was implanted to treat the significant coronary artery disease and the covered stent to occlude the first septal branch. This treatment resulted in relief of the gradient and the symptoms. This method cannot be proposed as an alternative to alcoholisation in patients with normal coronaries since there are concerns regarding its effectiveness due to septal reperfusion through collaterals leading to treatment failure¹⁷, but should be considered as a treatment option especially after initial failure of ethanol-induced myocardial necrosis and concomitant coronary artery disease. Our patient remains asymptomatic and at 8 months angiographic follow-up there was no evidence of collateral formation probably due to myocardial fibrosis and destruction of the microcirculation after the initial achoholisation. In addition, the potential of overlapping DES and PCS could be further explored in selected cases of coronary artery fistulae, which currently require cumbersome interventional management with coils or surgical operation^{18,19}.

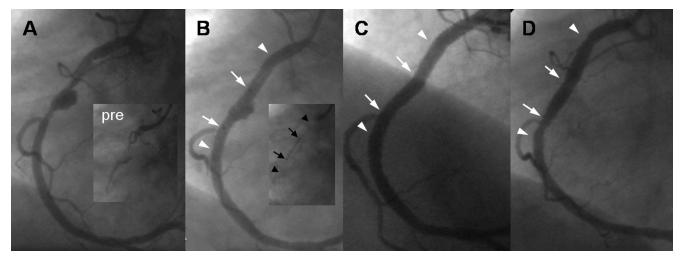

Figure 1. Pre: An occluded right coronary artery (RCA) in a patient presenting with acute inferior myocardial infarction. A: After restoration of flow with balloon dilatation a large aneurysm in the middle RCA is visible. B: Angiographic result after implantation of a drug-eluting stent (DES: Taxus 3.5x32mm) with complete flow restoration and without residual stenosis. A polytetrafluoroethylene-covered stent (PCS) is placed across the remaining aneurysm. The PCS (arrows) is well within the borders of the DES (arrowheads) as clearly indicated in the insert without contrast. C: Angiographic result after PCS implantation and complete sealing of the aneurysm. D: Control angiographic examination at six months demonstrating complete aneurysm sealing and no restenosis. In B, C and D the arrows indicate the edges of the PCS and the arrowheads those of the DES.



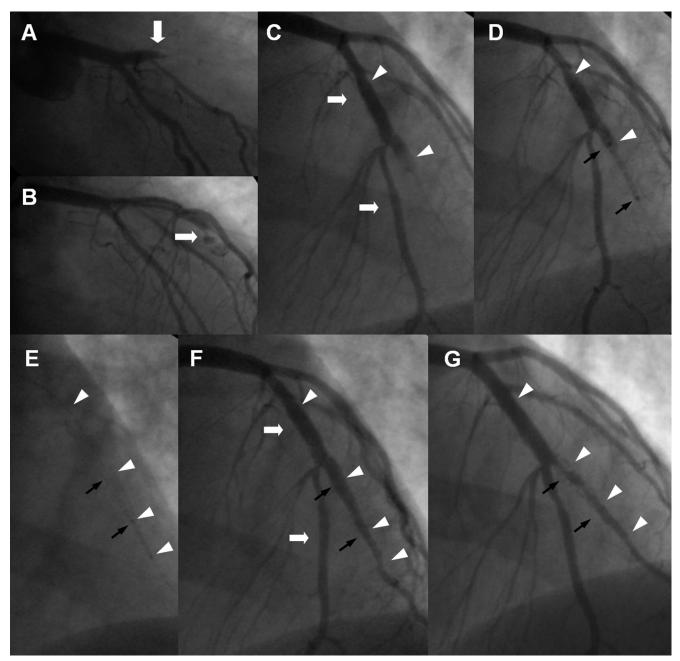

Figure 2. A: Right anterior oblique projection with caudal angulation showing an occluded left anterior descending coronary artery (LAD) after the take-off of the 1st diagonal branch (D1) in a patient presenting with acute anterior myocardial infarction. B: After wire crossing, direct stent implantation (Taxus 3.5x 24mm) resulted in contrast extravasation due to coronary perforation (arrow). C: In the anteroposterior projection with cranial angulation it is indicated that the wire was crossed in the second diagonal branch (D2) and not in the distal LAD and the oversized for that vessel stent caused the perforation. D: A polytetrafluoroethylene-covered stent (PCS: black arrows) was implanted distally to the Taxus (arrowheads) to seal the perforation. E: Due to dissection in the distal edge of the PCS a second Taxus 2.25 x 8mm stent (arrowheads) was implanted distally to the PCS (black arrows). F: Final result after kissing balloon post-dilatations in LAD and D2. The white arrowheads are indicating the edges of the Taxus stents and the black arrows those of the PCS. G: Six-month follow-up angiogram demonstrating significant restenosis (diameter stenosis: 78%) of the non-overlapping PCS (black arrows), while the two paclitaxel eluting stents (arrowheads) remain widely patent.

The use of PCS for the prevention of restenosis has declined in the era of DES, which have also been used for treating SVG lesions. Initial reports coming from relatively small registries with selected patients and simple short lesions demonstrate that DES are safe and superior to bare stents regarding clinical and angiographic indices of

restenosis at 6 months^{20,21}. There are no data regarding more complex lesions and the long-term safety of DES in SVG lesions especially in the light of late stent thrombosis after DES implantation^{22,23}. The encouraging results of our study warrant further investigation on the potential use of overlapping PCS with DES in SVG lesions.



A rational alternative to overlapping implantation of PCS with DES could be the development of covered DES. Some preliminary investigations, however, have not resulted in favourable outcomes. In the SCORE randomised trial, where stents covered with 7-hexanoyltaxol polymer sleeves were used, an unacceptable 10.3% of stent thrombosis rate was observed at one year²⁴. A high MACE rate of 36.4% was also observed after implantation of tacrolimus-eluting covered stents in 20 patients (EVIDENT trial)²⁵. Therefore, the development of an efficacious covered DES may be more complex than a conventional DES, but this possibility should be further explored.

Conclusion

The overlapping implantation of PCS with DES seems to be a clinically safe and effective therapeutic modality demonstrating a low incidence of clinical and angiographic restenosis.

References

1. Stefanadis C, Tsiamis E, Vlachopoulos C, Toutouzas K, Stratos C, Kallikazaros I, Vavuranakis M, Toutouzas P. Autologous vein graft-coated stents for the treatment of thrombus-containing coronary artery lesions. *Cathet Cardiovasc Diagn* 1997;40:217-22.

2. Elsner M, Auch-Schwelk W, Britten M, Walter DH, Schachinger V, Zeiher AM. Coronary stent grafts covered by a polytetrafluoroethylene membrane. *Am J Cardiol* 1999;84:335-8, A8.

3. Baldus S, Koster R, Elsner M, Walter DH, Arnold R, Auch-Schwelk W, Berger J, Rau M, Meinertz T, Zeiher AM, Hamm CW. Treatment of aortocoronary vein graft lesions with membrane-covered stents: A multicenter surveillance trial. *Circulation* 2000;102:2024-7.

4. Briguori C, De Gregorio J, Nishida T, Adamian M, Albiero R, Tucci G, Di Mario C, Colombo A. Polytetrafluoroethylene-covered stent for the treatment of narrowings in aorticocoronary saphenous vein grafts. *Am J Cardiol* 2000;86:343-6.

5. Briguori C, Sarais C, Colombo A. The polytetrafluoroethylene-covered stent: a device with multiple potential advantages. *Int J Cardiovasc Intervent* 2001;4:145-149.

6. Gercken U, Lansky AJ, Buellesfeld L, Desai K, Badereldin M, Mueller R, Selbach G, Leon MB, Grube E. Results of the Jostent coronary stent graft implantation in various clinical settings: procedural and follow-up results. *Catheter Cardiovasc Interv* 2002;56:353-60.

7. Lukito G, Vandergoten P, Jaspers L, Dendale P, Benit E. Six months clinical, angiographic, and IVUS follow-up after PTFE graft stent implantation in native coronary arteries. *Acta Cardiol* 2000;55:255-60.

8. Briguori C, Sarais C, Sivieri G, Takagi T, Di Mario C, Colombo A. Polytetrafluoroethylene-covered stent and coronary artery aneurysms. *Catheter Cardiovasc Interv* 2002;55:326-30.

9. Briguori C, Nishida T, Anzuini A, Di Mario C, Grube E, Colombo A. Emergency polytetrafluoroethylene-covered stent implantation to treat coronary ruptures. *Circulation* 2000;102:3028-31.

10. Sousa JE, Costa MA, Abizaid AC, Rensing BJ, Abizaid AS, Tanajura LF, Kozuma K, Van Langenhove G, Sousa AG, Falotico R, Jaeger J, Popma JJ, Serruys PW. Sustained suppression of neointimal proliferation by sirolimus-eluting stents: one-year angiographic and intravascular ultrasound follow-up. *Circulation* 2001;104:2007-11.

11. Colombo A, Drzewiecki J, Banning A, Grube E, Hauptmann K, Silber S, Dudek D, Fort S, Schiele F, Zmudka K, Guagliumi G, Russell ME. randomised study to assess the effectiveness of slow- and moderate-release polymer-based paclitaxel-eluting stents for coronary artery lesions. *Circulation* 2003;108:788-94.

12. Vermeersch P, Agostoni P. Should degenerated saphenous vein grafts routinely be sealed with drug-eluting stents? *J Interv Cardiol* 2005;18:467-73.

13. Stankovic G, Colombo A, Presbitero P, van den Branden F, Inglese L, Cernigliaro C, Niccoli L, Bartorelli AL, Rubartelli P, Reifart N, Heyndrickx GR, Saunamaki K, Morice MC, Sgura FA, Di Mario C. Randomised evaluation of polytetrafluoroethylene-covered stent in saphenous vein grafts: the Randomised Evaluation of polytetrafluoroethylene COVERed stent in Saphenous vein grafts (RECOVERS) Trial. *Circulation* 2003;108:37-42.

14. Schachinger V, Hamm CW, Munzel T, Haude M, Baldus S, Grube E, Bonzel T, Konorza T, Koster R, Arnold R, Haase J, Probst P, vom Dahl J, Neumann FJ, Mudra H, Hennen B, Thiele L, Zeiher AM. A randomised trial of polytetrafluoroethylene-membrane-covered stents compared with conventional stents in aortocoronary saphenous vein grafts. *J Am Coll Cardiol* 2003;42:1360-9.

15. Laarman GJ, Kiemeneij F, Mueller R, Guagliumi G, Cobaugh M, Serruys PW. Feasibility, safety, and preliminary efficacy of a novel ePTFE-covered self-expanding stent in saphenous vein graft lesions: the Symbiot II trial. *Catheter Cardiovasc Interv* 2005;64:361-8.

16. Windecker S, Remondino A, Eberli FR, Juni P, Raber L, Wenaweser P, Togni M, Billinger M, Tuller D, Seiler C, Roffi M, Corti R, Sutsch G, Maier W, Luscher T, Hess OM, Egger M, Meier B. Sirolimuseluting and paclitaxel-eluting stents for coronary revascularisation. *N Engl J Med* 2005;353:653-62.

17. Fifer MA, Yoerger DM, Picard MH, Vlahakes GJ, Palacios IF. Images in cardiovascular medicine. Covered stent septal ablation for hypertrophic obstructive cardiomyopathy: initial success but ultimate failure resulting from collateral formation. *Circulation* 2003;107:3248-9.

18. Dorros G, Thota V, Ramireddy K, Joseph G. Catheter-based techniques for closure of coronary fistulae. *Catheter Cardiovasc Interv* 1999;46:143-50.

19. Armsby LR, Keane JF, Sherwood MC, Forbess JM, Perry SB, Lock JE. Management of coronary artery fistulae. Patient selection and results of transcatheter closure. *J Am Coll Cardiol* 2002;39:1026-32.

20. Ge L, lakovou I, Sangiorgi GM, Chieffo A, Melzi G, Cosgrave J, Montorfano M, Michev I, Airoldi F, Carlino M, Corvaja N, Colombo A. Treatment of saphenous vein graft lesions with drug-eluting stents: immediate and midterm outcome. *J Am Coll Cardiol* 2005;45:989-94.

21. Lee MS, Shah AP, Aragon J, Jamali A, Dohad S, Kar S, Makkar RR. Drug-eluting stenting is superior to bare metal stenting in saphenous vein grafts. *Catheter Cardiovasc Interv* 2005;66:507-11.

22. Ong AT, McFadden EP, Regar E, de Jaegere PP, van Domburg RT, Serruys PW. Late angiographic stent thrombosis (LAST) events with drugeluting stents. *J Am Coll Cardiol* 2005;45:2088-92.

23. lakovou I, Schmidt T, Bonizzoni E, Ge L, Sangiorgi GM, Stankovic G, Airoldi F, Chieffo A, Montorfano M, Carlino M, Michev I, Corvaja N, Briguori C, Gerckens U, Grube E, Colombo A. Incidence, predictors, and outcome of thrombosis after successful implantation of drug-eluting stents. *Jama* 2005;293:2126-30.

24. Grube E, Lansky A, Hauptmann KE, Di Mario C, Di Sciascio G, Colombo A, Silber S, Stumpf J, Reifart N, Fajadet J, Marzocchi A, Schofer J, Dumas P, Hoffmann R, Guagliumi G, Pitney M, Russell ME. High-dose 7-hexanoyltaxol-eluting stent with polymer sleeves for coronary revascularisation: one-year results from the SCORE randomised trial. *J Am Coll Cardiol* 2004;44:1368-72.

25. Grube E, Fitzgerald P. Drug-coated stent programs: everolimus and tacrolimus CRT. Washington DC, 2003.

