# **Bioresorbable scaffolds and STEMI: an ideal setting, but still vacant**



Christian Spaulding\*, MD, PhD

Department of Cardiology, European Hospital Georges Pompidou, Assistance Publique Hôpitaux de Paris, Paris Descartes University, Sudden Cardiac Death Expert Center, Paris, France

Only a few years ago, bioresorbable scaffolds (BRS) were the "prima donnas" of interventional cardiology meetings and journals. They held the promise of transforming the treatment of coronary artery disease by providing a temporary scaffold during the initial healing period and, once resorbed, allowing the return of normal vascular vasomotion. The Food and Drug Administration (FDA) approved the Absorb<sup>™</sup> bioresorbable vascular scaffold (BVS) stent (Abbott Vascular, Santa Clara, CA, USA) in 2016. Alas, in 2017 the FDA issued a warning letter due to an excess of late device thrombosis and major adverse cardiovascular events and Abbott withdrew the BVS. This was a major blow to the development of the technique. Currently, there are four CE-mark approved BRS and several in development, but the previous enthusiasm has clearly been dampened.

In the development of stents, including BVS, ST-elevation myocardial infarction (STEMI) patients were most often excluded from clinical trials. Stent thrombosis rates are higher in STEMI patients and STEMI was even considered a contraindication to the use of DES for many years before randomised trials demonstrated their safety and efficacy<sup>1,2</sup>. STEMI patients may represent a subset which may theoretically derive greater benefit from treatment

with BRS technology: STEMI coronary lesions generally consist of soft, lipid-rich, thrombotic plaques located in large vessels, with less resistance to stent expansion<sup>3</sup>.

In this issue of EuroIntervention, Cassese et al pooled the individual patient data of two small randomised trials specifically designed to investigate the performance of the Absorb versus the everolimus-eluting stent (EES) in patients with STEMI<sup>4</sup>.

## Article, see page 1451

A total of 388 patients were included. At one year, lesion diameter stenosis was similar between the two groups ( $22.8\pm9.8\%$  versus  $23.6\pm11.2\%$ ; mean difference -0.8%, 95% confidence interval [CI]: -3.18, 1.48, p=0.47). The device-oriented composite endpoint (DOCE) of cardiac death, target vessel MI and target lesion revascularisation (TLR) occurred in 21 patients at one year, with similar distribution between the Absorb and EES groups (5.3% versus 5.6%; hazard ratio [HR] 0.95, 95% CI: 0.40, 2.26, p=0.91). The authors suggest that the Absorb and EES have a similar clinical performance in STEMI patients.

The authors should be congratulated for this well performed study. Can we agree with their conclusion? Do these encouraging results suggest that STEMI could be a "niche" indication for future

\*Corresponding author: Department of Cardiology, European Hospital Georges Pompidou, 20 rue Leblanc, 75015 Paris, France. E-mail: christian.spaulding@aphp.fr

EuroIntervention 2020;15:1397-1399

BRS? The two trials used in the pooled analysis were small and the total number of patients was under 400. This may be enough to assess an angiographic endpoint but a far cry from the number necessary to evaluate major endpoints such as stent thrombosis. Furthermore, these encouraging results are in contrast to a recently published study by Brugaletta et al in EuroIntervention<sup>5</sup>.

### Article, see page 1436

The long-term outcome of BVS implanted in STEMI patients was evaluated by performing a propensity score analysis which compared 235 consecutive STEMI patients treated with BRS with 235 STEMI patients treated with EES from the EXAMINATION trial. The cumulative incidence of five-year DOCE was higher in the BVS as compared to the EES group (13.2% vs 7.6%, HR 1.87, 95% CI: 0.94-3.44, p=0.071), mainly driven by a higher rate of TLR (7.6% vs 1.7%, HR 1.15, 95% CI: 0.44-2.30, p=0.004). The five-year definite BVS thrombosis rate was also higher as compared to EES (4.2% vs 1.2%, HR 3.49, 95% CI: 0.95-12.82, p=0.054). Optical coherence tomography (OCT) analysis showed a high incidence of neoatherosclerosis in the BVS group.

Can better results be obtained with different BRS? Sabaté et al reported the results of the MAGSTEMI clinical randomised trial comparing the in-stent/scaffold vasomotion between a drug-eluting bioresorbable magnesium scaffold (Magmaris®; Biotronik, Berlin, Germany) and a permanent metallic sirolimus-eluting stent (SES) at 12-month follow-up in ST-segment elevation myocardial infarction patients<sup>6</sup>. Magmaris-treated lesions more frequently surpassed a mean coronary lumen increase of  $\geq 3\%$  after nitroglycerine administration at 12 months compared with the SES group (56.5% vs 33.8%; p=0.010). However, these encouraging results are overshadowed by the disappointing angiographic results obtained with the Magmaris. The late lumen loss (LLL) was 0.61±0.55 mm in Magmaris-treated lesions compared to 0.06±0.21 mm in the SES group (p=0.001) with a higher rate of TLR (16.2% vs 5.3%; p=0.030). In the DES era, these results are clinically unacceptable.

Has the curtain definitely fallen on BRS? Extensive data have been obtained from the ABSORB programme, especially with intracoronary imaging. The degradation profile of future BRS must be shorter, struts thinner and more biocompatible to allow rapid and full neointimal incorporation without inflammation before biodegradation. An adequate radial force must be found. Implantation protocols with imaging must be strictly followed.

How should STEMI patients be evaluated in future trials with new bioresorbable scaffolds? Like a ski slope with fresh snow on a sunny morning, STEMI is a highly attractive area for BRS, but with hidden pitfalls. As mentioned previously, STEMI lesions are soft, lipid-rich and in large vessels and are therefore favourable for BRS implantation. However, stent thrombosis rates are higher than those of stable lesions regardless of the type of stent used, and information on this major clinical endpoint must be obtained before concluding on the safety of a stent in this setting (**Figure 1**). The data can be obtained either by performing dedicated randomised trials on STEMI patients or by extracting

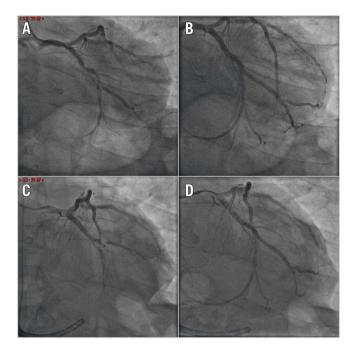

**Figure 1.** Lateral STEMI complicated by an out-of-hospital cardiac arrest in a 72-year-old male patient with acute stent thrombosis eight days later. A) Bifurcation stenosis on the mid circumflex and a marginal branch with TIMI 1 flow on the marginal branch. B) Final result after implantation of four EES stents on the circumflex and the marginal branch ( $2.25 \times 23 \text{ mm}$ ,  $3.0 \times 23 \text{ mm}$ ,  $3.0 \times 12 \text{ mm}$ ,  $3.5 \times 15 \text{ mm}$ ). C) Acute stent thrombosis eight days later. D) Final result after balloon angioplasty ( $2.5 \times 20 \text{ mm}$ ,  $3.0 \times 15 \text{ mm}$ ,  $3.5 \times 15 \text{ mm}$ ). EES: everolimus-eluting stent; STEMI: ST-segment elevation myocardial infarction; TIMI: Thrombolysis In Myocardial Infarction

the data from an "all-comers" trial. Let us hope that the ongoing research will lead to the development of BRS that will fulfil the original expectations that were represented by BVS and that industry will positively evaluate the potential of this "born again" technology and push forward with research and clinical trials.

# Conflict of interest statement

C. Spaulding is a consultant for Medtronic, TechWald, Xeltis, Zoll, and Stentys and has received grants and personal fees from the French Ministry of Health, CERC, AstraZeneca, Boehringer Ingelheim, Abbott, BMS, Pfizer and GSK.

# References

1. Spaulding C, Henry P, Teiger E, Beatt K, Bramucci E, Carrié D, Slama M, Merkely B, Erglis A, Margheri M, Cebrian A, Stoll HP, Bode C; TYPHOON Investigators. Sirolimus-eluting versus uncoated stents in acute myocardial infarction. *N Engl J Med.* 2006;355:1093-104.

2. Chichareon P, Modolo R, Collet C, Tenekecioglu E, Vink MA, Oh PC, Ahn JM, Musto C, Díaz de la Llera LS, Cho YS, Violini R, Park SJ, Suryapranata H, Piek JJ, de Winter RJ, Wykrzykowska JJ, Spaulding C, Kang WC, Slagboom T, Hofma SH, Wijnbergen IF, Di Lorenzo E, Pijls NH, Räber L, Brugaletta S, Sabaté M, Stoll HP, Stone GW, Windecker S, Onuma Y, Serruys PW. Efficacy and Safety of Stents in ST-Segment Elevation Myocardial Infarction. *J Am Coll Cardiol.* 2019;74:2572-84.

3. Ortega-Paz L, Capodanno D, Gori T, Nef H, Latib A, Caramanno G, Di Mario C, Naber C, Lesiak M, Capranzano P, Wiebe J, Mehilli J, Araszkiewicz A, Pyxaras S, Mattesini A, Geraci S, Naganuma T, Colombo A, Münzel T, Sabaté M, Tamburino C, Brugaletta S. Predilation, sizing and post-dilation scoring in patients undergoing everolimus-eluting bioresorbable scaffold implantation for prediction of cardiac adverse events: development and internal validation of the PSP score. *EuroIntervention*. 2017;12:2110-7.

4. Cassese S, Katagiri Y, Byrne RA, Brugaletta S, Alfonso F, Råber L, Maeng M, Iñiguez A, Kretov E, Onuma Y, Joner M, Sabaté M, Laugwitz KL, Windecker S, Kastrati A, Serruys PW. Angiographic and clinical outcomes of STEMI patients treated with bioresorbable or metallic everolimus-eluting stents: a pooled analysis of individual patient data from two randomised trials. *EuroIntervention*. 2020;15:1451-7.

5. Brugaletta S, Gori T, Tousek P, Gomez-Lara J, Pinar E, Ortega-Paz L, Schulz E, Kocka V, Münzel T, Cequier À, Buono A, Serruys PW, Sabaté M; Collaborators. Very long-term outcome of the Absorb bioresorbable vascular scaffold versus an everolimus-eluting metallic stent in ST-segment elevation myocardial infarction: five-year results of the BVS-EXAMINATION study. *EuroIntervention*. 2020;15:1436-43.

6. Sabaté M, Alfonso F, Cequier A, Romaní S, Bordes P, Serra A, Iñiguez A, Salinas P, García Del Blanco B, Goicolea J, Hernández-Antolín R, Cuesta J, Gómez-Hospital JA, Ortega-Paz L, Gomez-Lara J, Brugaletta S. Magnesium-Based Resorbable Scaffold Versus Permanent Metallic Sirolimus-Eluting Stent in Patients With ST-Segment Elevation Myocardial Infarction: The MAGSTEMI Randomized Clinical Trial. *Circulation.* 2019;140:1904-16.