# Healing of a coronary artery dissection detected by intravascular ultrasound and optical coherence tomography

Roberto Diletti, MD; Hector M. Garcia-Garcia, MD, PhD; Salvatore Brugaletta, MD; Josep Gomez Lara, MD; Patrick W. Serruys\*, MD, PhD, FESC; Evelyn Regar, MD, PhD

Interventional Cardiology, Thoraxcentre, Erasmus MC, Rotterdam, The Netherlands

This paper includes accompanying supplementary data published at the following website: www.eurointervention.org

A 56-year-old woman, active smoker with no other cardiovascular risk factors was admitted to hospital to undergo elective angioplasty on the proximal circumflex artery. A bioresorbable scaffold BVS 3.0×18 mm was implanted. Post-implantation IVUS showed a residual coronary dissection at the distal edge of the scaffold **(online Figure)**. In addition, OCT was performed showing an intimal flap reaching the first frame proximal to the take-off of the side branch distal to the scaffold **(Figure 1)**. The dissection was left untreated due to the lack of angiographic evidence of intimal flap and TIMI flow grade 3.<sup>1</sup>

After six months, coronary angiogram, IVUS-VH and OCT were repeated showing a complete healing of the dissection, however by

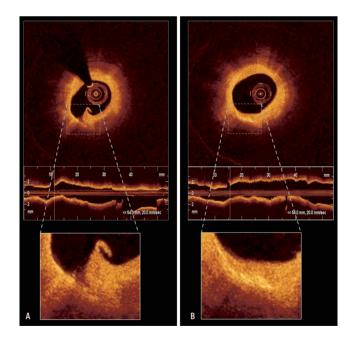

**Figure 1.** *OCT* performed after the procedure revealed a coronary dissection (Panel A). At six months follow-up, there was no evidence of dissection but an area of high reflectivity exactly in the same region according to the position of the side branch used as landmark (Panel B).

\* Corresponding author: Interventional Cardiology Department, Erasmus MC, 's-Gravendijkwal 230, 3015 CE Rotterdam, The Netherlands. E-mail: p.w.j.c.serruys@erasmusmc.nl



OCT there was a clearly defined region of high reflectivity (**Figure 1**). We hypothesise that this increase in reflectivity could be related to a local increase in fibrotic tissue and inflammatory cells<sup>2</sup> as a result of the wound healing process and should be considered as an intimal scar. There have been previous reports in the IVUS era describing the fate of edge dissections<sup>3</sup>. However, this is one of the first observations using OCT. The high sensitivity of this technology allows us to observe the mechanisms of repair of the dissection and could be used in longitudinal studies to observe the evolution over time of residual non-obstructive dissections. The study of these complications may have important clinical implications, in order to define which of these dissections deserve further treatment during the index procedure according to the follow-up findings.

# **Conflict of interest statement**

The authors have no conflicts of interest to declare.

### References

1. Nishida T, Colombo A, Briguori C, Stankovic G, Albiero R, Corvaja N, Finci L, Di Mario C, Tobis JM. Outcome of nonobstruc-

tive residual dissections detected by intravascular ultrasound following percutaneous coronary intervention. *Am J Cardiol* 2002;89:1257-1262.

Regar E, Schaar JA, Mont E, Virmani R, Serruys PW. Optical coherence tomography. *Cardiovasc Radiat Med* 2003;4:198-204.
Sheris SJ, Canos MR, Weissman NJ. Natural history of intravascular ultrasound-detected edge dissections from coronary stent deployment. *Am Heart J* 2000;139:59-63.

#### **Online data supplement**

**Figure.** After the procedure IVUS clearly identified a dissection at the distal edge of the scaffold but no evidence of dissection could be found at the angiogram (middle panels). At six month follow-up there was no angiographic and no IVUS evidence of dissection and virtual histology did not show any remarkable change in plaque composition (right panels).

Moving image 1. Oct run portraying the dissection post procedure.

Moving image 2. Oct run at six months with no evidence of dissection.

# ERRATUM

The following two papers have been corrected online for the following errors.

1 Long-term safety and sustained left ventricular recovery: long-term results of percutaneous left ventricular support with Impella LP2.5 in ST-elevation myocardial infarction.

Engström A, Sjauw K, Baan J, Remmelink M, Claessen B, Kikkert W, Hoebers L, Vis M, Koch K, Meuwissen M, Tijssen J, De Winter R, Piek J, Henriques J.

EuroIntervention. 2011 Feb;6(7):860-5.

Authors named corrected to Engström AE, Sjauw KD, Baan J, Remmelink M, Claessen BEPM, Kikkert WJ, Hoebers LPC, Vis MM, Koch KT, Meuwissen MM, Tijssen JGP, De Winter RJ, Piek JJ, Henriques JPS.

**2** Impact factors: scientific and career assessment by numbers. Bruining N, Cummins P, Serruys PW. *EuroIntervention. 2011 May;7(1):143-7.* 

Page 144, Table 2 Circulation IF 14 corrected to 14.595

