## EuroIntervention

# First-in-man (FIM) study of the Stentys<sup>™</sup> bifurcation stent – 30 days results

Stefan Verheye<sup>1\*</sup>, MD PhD; Eberhard Grube<sup>2</sup>, MD; Steve Ramcharitar<sup>3</sup>, BMBCh DPhil.; Joachim J. Schofer<sup>4</sup>, MD; Bernhard Witzenbichler<sup>5</sup>, MD; Jan Kovac<sup>3</sup>, MD; Karl E. Hauptmann<sup>6</sup>, MD; Pierfrancesco Agostoni<sup>1</sup>, MD; Marcus Wiemer<sup>7</sup>, MD; Thierry Lefèvre<sup>8</sup>, MD; Patrick W. Serruys<sup>9</sup>, MD PhD; Robert J. van Geuns<sup>9</sup>, MD PhD

 ZNA Middelheim, Antwerp, Belgium; 2.Helios Klinikum, Siegburg, Germany; 3. Glenfield Hospital, Leicester, United Kingdom; 4. Universitäres Herz-und Gefässzentrum, Hamburg, Germany; 5. Charité Krankenhaus, Berlin, Germany;
Krankenhaus der Barmherzigen Brüder, Trier, Germany; 7. Herz- and Diabeteszentrum NRW, Bad Oeynhausen, Germany;
Institut Hospitalier Jacques Cartier, Massy, France; 9. Thoraxcenter, Erasmus MC, Rotterdam, The Netherlands

The authors have no conflict of interest to declare.

#### **KEYWORDS**

Coronary bifurcation, bare metal stent, drug eluting stent, stent designs, IVUS, OCT

#### Abstract

**Aims:** We report the acute and 30 day results of the OPEN I study, a multicentre prospective single arm study evaluating the safety and feasibility of the Stentys<sup>™</sup> bifurcation stent.

Methods and results: The Stentys<sup>™</sup> stent is a provisional, self-expanding nitinol drug eluting or bare metal stent with small interconnections that can be disconnected by balloon angioplasty to provide access to the side-branch and full ostium coverage. Forty patients with de novo coronary bifurcation lesions were enrolled to be clinically followed-up over four years. In addition to angiographic QCA evaluation, documentary IVUS and/or OCT were used in all cases to assess the stent's deployment. The patient population consisted of 85% males with an average age of 62 years. Almost half had previous PCI, 31% previous MI and 5% previous CABG. The majority of lesions (80%) involved the LAD-D, 42% of the patients had disease affecting the side-branch, with all three arms diseased in 24% of the cases. The average lesion length in the main branch was 12.95±3.63 mm with a bifurcation angle of 55° (range 30°-80°). Procedural success was achieved in 39/40 cases (95.5%) due to inability to track the stent in one patient with an extremely tortuous vessel. In total 6 (15%) paclitaxel eluting and 33 (85%) BMS Stentys<sup>™</sup> stents were successfully implanted, and simple disconnection of the stent mesh overlying the SB ostium was achieved in 37/39 cases (94.9%); in two cases, disconnection was not attempted. The MACE at 30 days was 5.1% as a result of one non Q-wave MI following the procedure and one ischemia-driven revascularisation six days after the procedure. **Conclusions:** This first-in-man (FIM) study demonstrates that the Stentys<sup>™</sup> stent is safe and feasible resulting in an excellent procedural success rate and a low MACE rate. The struts can be easily and safely disconnected to perform provisional stenting.

\* Corresponding author: Antwerp Cardiovascular Institute, ZNA Middelheim, Interventional Cardiology, Lindendreef 1, 2020 Antwerp, Belgium E-mail: stefan.verheye@telenet.be

© Europa Edition. All rights reserved.

#### Introduction

Bifurcation disease accounts for up to 20% of all coronary disease treated by percutaneous coronary intervention (PCI)<sup>1</sup>. However, the lower procedural success - especially as the result of abrupt sidebranch (SB) closure with single stent strategies together with the early thrombosis and high restenosis associated with the complex refashioning of the carina with two stent techniques - remains a common reason for referral to coronary artery bypass grafting<sup>2</sup>. Current coronary stents were designed for straight lesions, optimised to provide adequate scaffolding (coverage and radial strength) and ease of deliverability. In straight lesions, these stents have been shown to provide good acute and long-standing results<sup>3</sup>. An attractive strategy for managing bifurcation must take this into account, but at the same time provide easy access to the SB and adequate coverage of the ostia should the need arise to provisionally stent the SB. This basic concept is realised in the Stentys™ stent (Stentys SAS, France) (Figure 1). We report the 30 day outcome of the Stentys™ OPEN I study: (Stentys Coronary Bifurcation Stent System fOr the PErcutaNeous treatment of de novo lesions in native bifurcated coronary arteries), a multicentre, prospective, single-arm study evaluating the safety and feasibility of the Stentys<sup>™</sup> stent to treat de novo bifurcation lesions within the coronary vasculature.

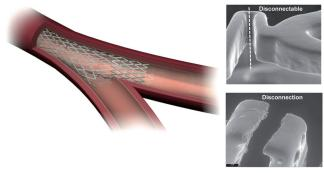

Figure 1. Showing the Stentys<sup>™</sup> stents struts disconnected with an angioplasty balloon. Electron microscopy (right panel) shows clean disconnection.

#### Method

#### The Stentys<sup>™</sup> stent

The Stentys<sup>™</sup> coronary stent is a provisional, self-expanding nitinol drug eluting or bare metal stent designed to treat bifurcations with significant side-branches<sup>4</sup>. The novelty is that the stent shape is adapted to the bifurcation anatomy after implantation. This is due to the stents' unique self-expanding nitinol Z-shaped mesh that is linked by small interconnections. It offers the stent's struts the ability to be disconnected by an angioplasty balloon to create the SB access so to achieve optimal ostial scaffolding. The Stentys<sup>™</sup> stent struts have this property all around and along (except for the most proximal and distal segments of 2.5 mm each) so that the initial positioning is irrelevant, solving a problem often encountered in the more cumbersome dedicated bifurcation stent designs (Figure 2). The stent is 18 mm long and has the potential to expand to a maximum of 7.0 mm diameter at the carina. It means that it is



### Opening possible at any level: initial positioning irrelevant to procedure success.

Figure 2: Stent positioning.

ideally suited for the most commonly found bifurcations having diameters of 3.5 mm to 4.5 mm in the proximal main branch (MB) and 2.5 mm to 3.0 mm in the SB. A foreshortening of less than 10% should be expected.

In the drug eluting form, paclitaxel (0.8 µg/mm<sup>2</sup> of stent) is incorporated in ProTeqtor<sup>®</sup>, a durable polymer matrix of polysulfone (PSU) and uses soluble polyvinylpyrrolidone (PVP) as the excipient. A 7 Fr GC-compatible rapid-exchange delivery system delivers the stent in position over a single 0.014" guidewire in the main vessel by withdrawing a retractable sheath. A second 0.014" guidewire is used to cross the ostium allowing access for a standard angioplasty balloon into the SB to disconnect the stent struts and anatomically reconstruct the bifurcation shape. Maximum ostial coverage is best achieved with bifurcating angulations of 30° to 70° by opening of the cell closest to the carina. The delivery system has a marker on the end of the sheath and on the stent stopper to facilitate easy deployment. Following deployment, a commercially available workhorse stent can be effectively deployed in the SB to treat any residual disease without leaving a gap.

#### Stentys<sup>™</sup> stent OPEN-I protocol

#### Study design

This was a multicentre, prospective, non-randomised single arm study. The primary objective was to assess the safety and feasibility of the Stentys<sup>™</sup> stent in *de novo* native coronary bifurcated lesions. A total of 40 patients were enrolled between September 2007 and September 2008 in nine European clinical sites.

#### **Patient population**

Patients were enrolled if they had (un)stable angina or any objective evidence of ischaemia in the territory of the bifurcation lesion. In addition, the bifurcation had to comply with 3.5 mm to 4.5 mm diameters in the proximal MB and 2.5 mm to 3.0 mm in the SB, together with having a bifurcation angle of 30° to 70°. The lesions lengths were typically ≤15 mm with stenoses >50% and <99%. Diabetics and patients with left main stem or chronically occluded or heavily calcified vessels were excluded. The lesions were treated with a single Stentys<sup>™</sup> stent. Three centers were selected to test the DES version. The bare metal version was to be placed in all other



centres and patients. If deemed necessary, a work-horse drug eluting or bare metal stent was deployed in the SB. All patients are required to be clinically followed for up to four years. The antiplatelet regimen consisted of aspirin combined with clopidogrel and/or ticlopidine per institutional standards of practice.

#### Study endpoints

The primary endpoint was the procedural success which was defined as technical and angiographic success in the absence of a major adverse cardiac event (MACE) at hospital discharge. Angiographic success was achieved if there was <30% residual stenosis in MB and SB with TIMI 3 flow in both vessels post-procedure. MACE included cardiac death, stroke, myocardial infarction (MI), coronary artery bypass graft and target lesion revascularisation (TLR). A MI was said to occur if there were new abnormal Q-waves in accordance with the Minnesota Code for pathologic Q-wave or if the creatinine kinase (CK) was twice the upper limit of normal and there was a rise in the level of MB iso-enzyme of CK (CK-MB). TLR was defined as a repeat treatment of a lesion located within the index coronary artery segment. TVR was defined as a revascularisation of any segment of the index coronary artery.

The secondary endpoints included clinical, safety and angiographic parameters. Clinically, the MACE and anginal status were assessed at one month together with justified and non-justified revascularisation. Safety parameters included major bleeding and major vascular complications. Angiographic success was determined by off-line pre- and post- procedural quantitative coronary angiography (QCA) performed using the dedicated CAAS 5 bifurcation software (Pie Medical, Maastricht, Netherlands)<sup>5</sup> at the core laboratory facility of Cardialysis, Rotterdam, The Netherlands. IVUS and/or OCT of MB and SB was mandatory before stent implantation for sizing purposes, also after disconnection of the stent following implantation, and in case of SB stenting.

#### Results

#### **Demographics**

Most of the patients (88%) presented with stable angina symptoms and their demographics are entailed in Table 1. Patients were typically male (85%) and had an average age of 62 years. Almost half had previous PCI, 31% previous MI and only 5% previous CABG. All patients were admitted on aspirin and were preloaded with clopidogrel.

Table 1. The	baseline	characteristics	of the	patients.
--------------	----------	-----------------	--------	-----------

Age (years)	62 (38-82)
Male	85%
Diabetes	0%
Hypertension	60%
Hyperlipidaemia	58%
Current smoking	18%
Prior MI	31%
Prior PCI	48%
Prior CABG	5%

#### Lesion characteristics

The location of the disease is illustrated in Figure 3; the majority (80%), involving the left anterior descending-diagonal arteries (LAD-D). The major (94%) lesion type was ACC/AHA type B (78% B2) with 6% type C. According to the Medina classification for bifurcations, 16 patients (42%) had disease affecting the SB, and in nine patients (24%) disease affected all three arms of the vessel (Figure 4). No patients were treated for disease contained solely in the SB, implying that all had disease in the MB. Initial evaluation of the bifurcation revealed that the average lesion length in the MB was 12.95±3.63 mm. The average bifurcation angulation (between the SB and MB) was 55° and ranged 30°-80°.

#### Primary endpoint: procedural success and MACE

Amongst the study population of 40 patients there was only one case where stenting was not possible due to the fact that the device could not be tracked in a very tortuous circumflex artery bifurcation. The resulting procedural success rate was thus 95.5%. Prior to deployment, lesions were prepared by predilating the MB only (22 cases, 55%), the SB only (one case, 3%), SB and MB (13 cases, 33%) and with simultaneous kissing balloons (SKB) in three cases (8%). In one case (3%), no predilation was performed. Of the Stentys<sup>™</sup> stents implanted, six (15%) were paclitaxel eluting with the remaining 33 (85%) being the Stentys<sup>™</sup> bare metal stent (BMS).

Disconnection of the strut overlying the ostium of the SB was successfully achieved in 37/39 cases (94.9%). In two cases, disconnection was not attempted; indeed the Stentys<sup>™</sup> Stent deployed to cover a lesion in the distal MB was malpositioned distally and the non-disconnectable proximal end of the stent was covering the SB ostium. Following Stentys<sup>™</sup> stent deployment in the MB, it was deemed necessary to stent the SB in one third of the cases (13/39): eight cases with a drug eluting stent and five cases with a bare metal stent. All stents were placed using the T–stent approach (no culotte or mini-crush technique). These stents were optimised using SKB which was used overall in 14/39 cases (52%). In three cases (11%) no post-dilation was performed, and in the remaining 21 cases (45%) either the MB (proximal and/or distal part) and/or SB were postdilated. In some cases where OCT was

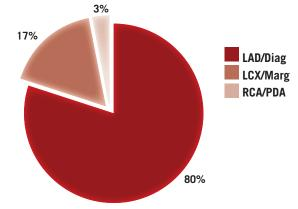

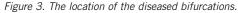

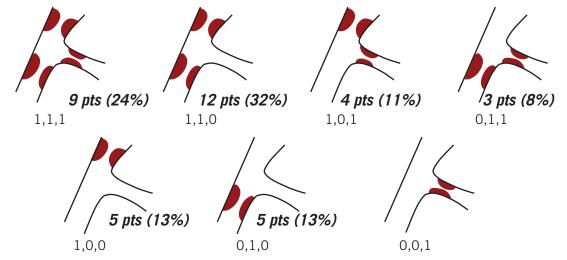

Figure 4. The Medina classification of the bifurcations.

### Table 2. Pre and post-procedural QCA data in all Medina classifications (n=38).

	MLD	MLD (mm)		S	Ref Dia. (mm)
	Pre	Post	Pre	Post	
Proximal MB	1.33	2.82	49%	10%	3.15
Distal MB	1.57	2.70	34%	7%	2.93
Side-branch	1.70	1.93	23%	16%	2.30

performed, non-quantitative analysis showed that there was complete apposition of the stent struts to the vessel wall. IVUS analysis will be done when all six months data are available.

It was found necessary to deploy additional stents in the main vessel to cover tandem lesions or dissections as illustrated in Figure 5. There were two MACE at 30 days as adjudicated by the Clinical Events Committee (CEC) – one in-hospital MACE with a non Q-wave MI following the procedure (a temporary rise in CK-MB without sequelae), and one other patient developed chest pain six days after the procedure and underwent revascularisation of the ostium of the SB in another hospital (Table 3).

#### Quantitative coronary angiography (QCA), preand post- stent implantation

The QCA analysis pre- and post- stent implantation was obtained for 38 patients, since in one case no stent was deployed and in another case no post procedure analysis could be undertaken because of significant vessel overlap obscuring the radiographic images analysed. Taken as a whole, including all combinations of Medina classifications results in average numbers for all proximal MBs, distal MBs and SBs as displayed in Table 2. To assess the Stentys<sup>™</sup> stent performance in the diseased MB, subgroup analysis of the 12

#### Table 3. 30-days MACE.

Death	0	
Q-wave MI	0	
Non Q-wave MI	1	
Clinically driven TLR	1	

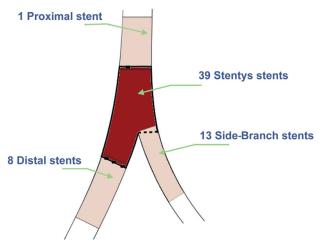

Figure 5. Additional stent placement following Stentys<sup>TM</sup> stent implantation in the MB (N=39).

patients with disease only in proximal and distal MB (1,1,0) demonstrated an acute gain of 1.74 mm (pre= $1.19\pm0.40$  mm, post= $2.93\pm0.41$  mm) and 1.17 mm (pre= $1.64\pm0.50$  mm, post= $2.81\pm0.41$  mm) respectively (all differences of the means). In the five cases where only the proximal MB was diseased, the acute gain was 1.86 mm (pre= $1.14\pm0.40$  mm, post= $3.00\pm0.14$  mm).

# Intravascular ultrasound (IVUS) and optical coherence tomography (OCT)

Preliminary IVUS and OCT revealed excellent apposition of the stent to the vascular wall as a result of the Stentys<sup>™</sup> stent self-expanding nitinol properties. Moreover, in cases where the struts were disconnected there was appropriate ostium coverage (Figure 6).

#### Discussion

This study demonstrates that the Stentys<sup>™</sup> stent can be safely deployed with excellent procedural success. In addition, it provides side-branch access and allows provisional treatment of the branching vessels. Unlike some dedicated bifurcation stents, it



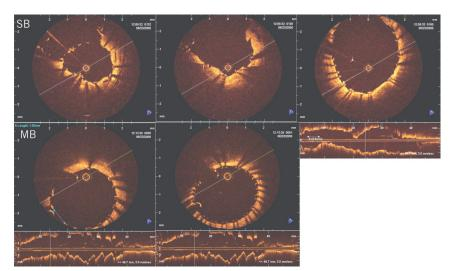

Figure 6. In vivo OCT after bifurcation stenting showing adequate apposition and carina coverage following T- stenting of MB and SB.

employs a single wire usage and easy entry of side-branches and so avoids wire wrap. As one of the very few available self-expanding coronary stents, its properties mean that the Stentys<sup>™</sup> stent readily conforms to the complex peri-carinal vessel anatomy and shows lack of stent strut deformation, which can be clearly visualised by IVUS and StentBoost Subtract<sup>6</sup> as illustrated in Figures 7 and 8. Also, the self-expanding stent appears to have adequate radial strength as shown by QCA data related to residual stenosis.

Scaffolding the SB ostium is achieved after disconnection of the struts as they extend into the SB. The results show that the device is effective over a range of bifurcating angulations and the simple struts disconnections mean that a standard workhorse stent can be easily tracked and positioned to be deployed in the SB for optimisation with SKB. The stent also had a relatively low MACE rate (5.1%) at 30 days due to a single periprocedural NSTEMI and one TLR with a Stentys<sup>™</sup> BMS.

The best approach to manage a bifurcation to achieve optimal procedural outcomes and, more importantly, long-term success with low

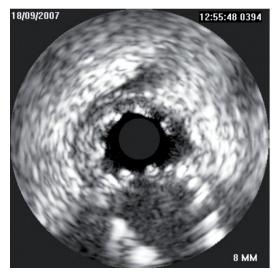

Figure 7. IVUS pullback from 1st diagonal at the carina.

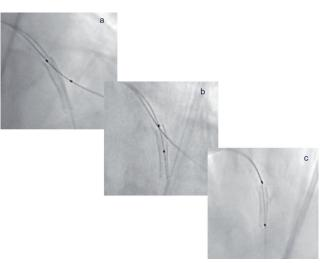

Figure 8. StentBoost Subtract images of deployed stent before (a), during (b) and after (c) disconnection.

restenosis rates and low MACE rates is still heavily debated<sup>7</sup>. Simple stent strategies that allow for optional provisional stenting remain an attractive option<sup>8,9</sup>. The Nordic Bifurcation Study<sup>10</sup> and a large observational registry<sup>11</sup> have shown that complex stenting of bifurcations does not offer advantages over stenting the main vessel with optional stenting of the SB. In the CACTUS study<sup>12</sup>, the crush technique was compared with provisional T-stenting. Crossover from a single stent approach happened in 31% of the cases. This study confirmed findings from other studies that failed to show superiority of a strategy of complex double-vessel stenting. Moreover, fractional flow reserve (FFR) assessment of the "jailed side-branch" has commonly failed to show functional significance (FFR <0.75), even in cases where there is a >75% stenosis at the ostium of the side branch<sup>13</sup> and follow-up data at nine months on reopening jailed side branches did not influence MACE<sup>14</sup>. In addition, routine T-stenting with sirolimus eluting stents did not improve the angiographic result in bifurcations as compared with stenting of the MB followed by SKB dilatation and provisional sidebranch stenting<sup>15</sup> and may support the Stentys<sup>™</sup> stent approach.

### **PCRONLINE**.com

#### Limitations

This was a first-in-man (FIM) study in a small number of patients. The design was non-randomised and only the 30 days results were reported. Although the study results give a clear indication of the feasibility and short term safety of the stent, longer follow-up data and randomised study designs will lead to more definite conclusions.

#### Conclusions

This FIM study on the Stentys<sup>™</sup> stent demonstrates that the device is safe and feasible, resulting in an excellent procedural success in 39/40 patients and a low MACE rate (one in-hospital enzyme rise and one revascularisation six days after the procedure). In all cases where this was attempted, the stent's struts were easily and safely disconnected to perform provisional stenting as was deemed appropriate by the operator.

#### References

1. Al Suwaidi J, Yeh W, Cohen HA, Detre KM, Williams DO, Holmes DR, Jr. Immediate and one-year outcome in patients with coronary bifurcation lesions in the modern era (NHLBI dynamic registry). *Am J Cardiol* 2001;87:1139-44.

2. Hoye A, lakovou I, Ge L, van Mieghem CA, Ong AT, Cosgrave J, Sangiorgi GM, Airoldi F, Montorfano M, Michev I, Chieffo A, Carlino M, Corvaja N, Aoki J, Rodriguez Granillo GA, Valgimigli M, Sianos G, van der Giessen WJ, de Feyter PJ, van Domburg RT, Serruys PW, Colombo A. Long-term outcomes after stenting of bifurcation lesions with the "crush" technique: predictors of an adverse outcome. *J Am Coll Cardiol* 2006;47:1949-58.

3. Daemen J, Boersma E, Flather M, Booth J, Stables R, Rodriguez A, Rodriguez-Granillo G, Hueb WA, Lemos PA, Serruys PW.. Long-term safety and efficacy of percutaneous coronary intervention with stenting and coronary artery bypass surgery for multivessel coronary artery disease: a meta-analysis with 5-year patient-level data from the ARTS, ERACI-II, MASS-II, and SoS trials. *Circulation* 2008;118:1146-54.

4. Laborde JC, Borenstein N, Behr L, Ramcharitar S. Stentys coronary bifurcation stent. *EuroInterv.* 2007;3:162-165.

5. Ramcharitar S, Onuma Y, Aben JP, Consten C, Weijers B, Morel MA, Serruys PW. A novel dedicated qualitative coronary analysis methodology for bifurcation lesions. *EuroInterv*.2008;3:553:557.

6. Agostoni P, Verheye S. Novel Self-Expanding Stent System for Enhanced Provisional Bifurcation Stenting: Examination by StentBoost and Intravascular Ultrasound. *Catheter Cardiovasc Interv.* 2008 Oct 27. [Epub ahead of print] 7. Legrand V, Thomas M, Zelízko M, de Bruyne B, Reifart N, Steigen T, Hildick-Smith D, Albiero R, Darremont O, Stankovic G, Pan M, Lassen J, Louvard Y, Lefèvre T. Percutaneous coronary intervention of bifurcation lesons: state-of-the-art. Insights from the second meeting of the European Bifurcation Club. *EuroInterv.* 2007;3:44-49.

8. Brunel P, Lefevre T, Darremont O, Louvard Y. Provisional T-stenting and kissing balloon in the treatment of coronary bifurcation lesions: Results of the French multicenter "TULIPE" study. *Catheter Cardiovasc Interv* 2006;68:67-73.

9. Niccoli G, Ferrante G, Porto I, Burzotta F, Leone AM, Mongiardo R, Mazzari MA, Trani C, Rebuzzi AG, Crea F. Coronary bifurcation lesions: To stent one branch or both? A meta-analysis of patients treated with drug eluting stents. *Int J Cardiol* 2008, Nov 21

10. Steigen TK, Maeng M, Wiseth R, Erglis A, Kumsars I, Narbute I, Gunnes P, Mannsverk J, Meyerdierks O, Rotevatn S, Niemelä M, Kervinen K, Jensen JS, Galløe A, Nikus K, Vikman S, Ravkilde J, James S, Aarøe J, Ylitalo A, Helqvist S, Sjögren I, Thayssen P, Virtanen K, Puhakka M, Airaksinen J, Lassen JF, Thuesen L; Nordic PCI Study Group. Randomized study on simple versus complex stenting of coronary artery bifurcation lesions: The Nordic Bifurcation Stduy. *Circulation* 2006;114:1955-1961

11. Palmerini T, Marzocchi A, Tamburino C, Sheiban I, Margheri M, Vecchi G, Sangiorgi G, Santarelli A, Bartorelli A, Briguori C, Vignali L, Di Pede F, Ramondo A, Inglese L, De Carlo M, Bolognese L, Benassi A, Palmieri C, Filippone V, Sangiorgi D, De Servi S. Impact of bifurcation technique on 2-year clinical outcomes in 773 patients with distal unprotected left main coronary artery stenosis treated with drug-eluting stents. *Circ Cardiovasc Intervent* 2008;1:185-192.

12. Colombo A, Bramucci E, Saccà S, Violini R, Lettieri C, Zanini R, Sheiban I, Paloscia L, Grube E, Schofer J, Bolognese L, Orlandi M, Niccoli G, Latib A, Airoldi F. Randomized Study of the Crush Technique Versus Provisional Side-Branch Stenting in True Coronary Bifurcations. The CAC-TUS (Coronary Bifurcations: Application of the Crushing Technique Using Sirolimus-Eluting Stents) Study. *Circulation* 2009;119:71-8.

13. Koo BK, Kang HJ, Youn TJ, Chae IH, Choi DJ, Kim HS, Sohn DW, Oh BH, Lee MM, Park YB, Choi YS, Tahk SJ. Physiologic assessment of jailed side branch lesions using fractional flow reserve. *J Am Coll Cardiol* 2005;46:633-7.

14. Koo BK, Park KW, Kang HJ, Cho YS, Chung WY, Youn TJ, Chae IH, Choi DJ, Tahk SJ, Oh BH, Park YB, Kim HS. Physiological evaluation of the provisional side-branch intervention strategy for bifurcation lesions using fractional flow reserve. *Eur Heart J* 2008;29:726-32.

15. Ferenc M, Gick M, Kienzle RP, Bestehorn HP, Werner KD, Comberg T, Kuebler P, Büttner HJ, Neumann FJ. Randomized trial on routine vs. provisional T-stenting in the treatment of de novo coronary bifurcation lesions. *Eur Heart J* 2008;29:2859-67.

