In-stent neoatherosclerosis 10 years after bare metal stent implantation: ruptured vulnerable plaque by optical coherence tomography

Adriano Caixeta*, MD, PhD; Alexandre Abizaid, MD, PhD; Fábio Brito Jr, MD, PhD; Breno Almeida, MD, PhD; Marco Perin, MD, PhD

Department of Interventional Cardiology, Hospital Israelita Albert Einstein, São Paulo, Brazil

This paper also includes accompanying supplementary data published online at: http://www.pcronline.com/eurointervention/75th issue/83

In-stent neoatherosclerosis has recently been described as an important mechanism of late stent failure. A 56-year-old man with a single bare metal stent implantation ten years previously presented with new-onset chest pain. Coronary angiography revealed a right coronary artery with focal in-stent restenosis (Online Figure 1). Optical coherence tomography (OCT) demonstrated the presence of fibroatheroma throughout the entire length of the stent. At one point (panel C), a thin-cap fibroatheroma (TCFA) with plaque rupture is noted (Figure 1, Online Figure 2).

Conflict of interest statement

The authors have no conflicts of interest to declare.

Online data supplement

Online Figure 1. Right coronary artery in left (A) and right (B) anterior oblique.

Online Figure 2. Magnified OCT images. Disrupted intima with residual fibrous cap with empty cavity (A, arrows). Intact fibroatheroma with fibrous cap thickness of $60~\mu m$ (B). The images on the right are visualised as inverse greyscales.

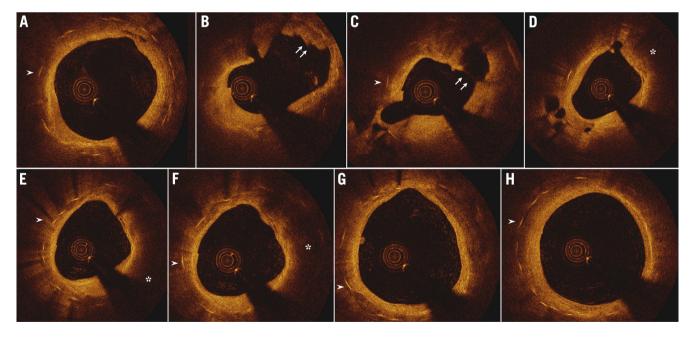

Figure 1. The OCT images from distal (A) to proximal (H). Arrowheads indicate stent struts. A lipid-rich (asterisk) plaque with a TCFA has developed inside the stent. At the site of plaque rupture (C), there is a large empty cavity leaving a residual fibrous cap behind (arrows). Notice an intraluminal thrombus (B. arrows).

^{*}Corresponding author: Department of Interventional Cardiology, Hospital Israelita Albert Einstein, Av. Albert Einstein, 627/701, São Paulo, SP, 05652-900, Brazil. E-mail: adriano.caixeta@einstein.br | acaixeta@me.com

Online data supplement

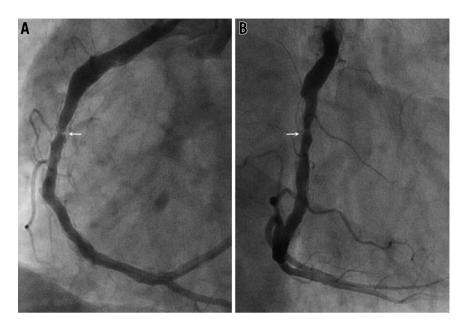

Online Figure 1. Right coronary artery in left (A) and right (B) anterior oblique.

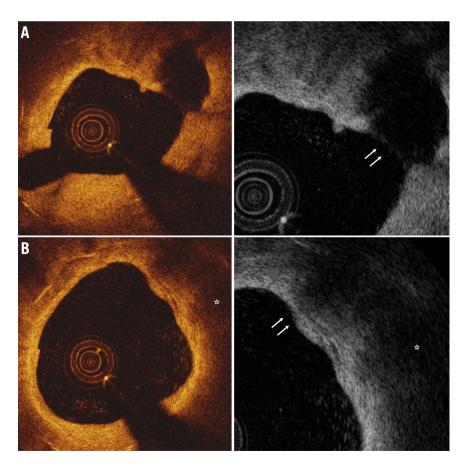

Online Figure 2. Magnified OCT images. Disrupted intima with residual fibrous cap with empty cavity (A, arrows). Intact fibroatheroma with fibrous cap thickness of $60 \mu m$ (B). The images on the right are visualised as inverse greyscales.